

MRI MEETS ARTHRO

**SPORTMEDIZINISCHER KONGRESS
WINDHAGEN JUNI 2007**

PD DR. MED. JÜRGEN HÖHER
DR. JONAS MÜLLER-HÜBENTHAL

B., K. 61y, w

- W, 61J
- Linkes Knie
- Atraumat. Med. KG Sz
- Beim Joggen spontan aufgetreten
- MRT vom 20.12.2006
- OP vom 25.01.2007



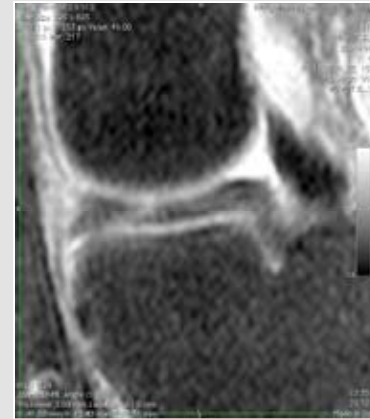

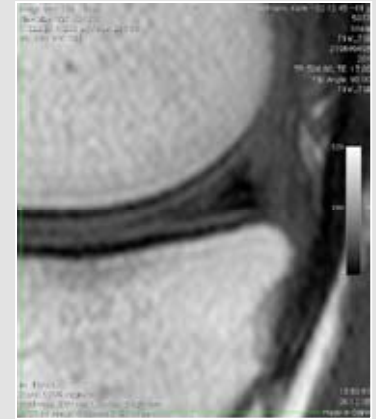

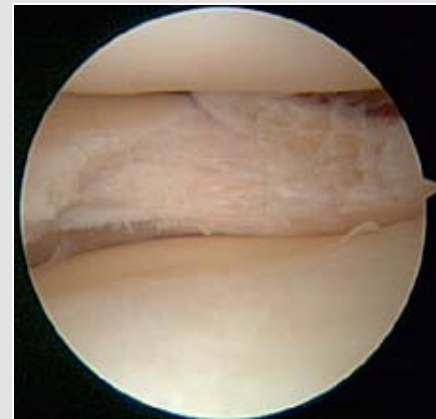

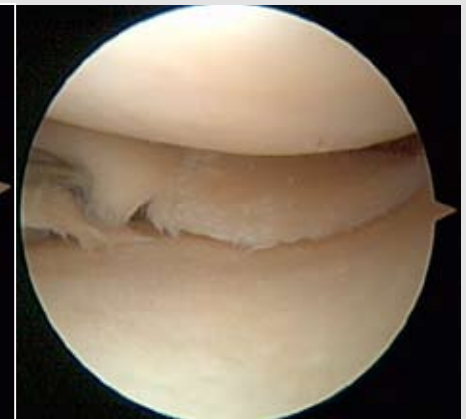

B., K. 61y, w, MRT: cor PD FS, sag T1 TSE



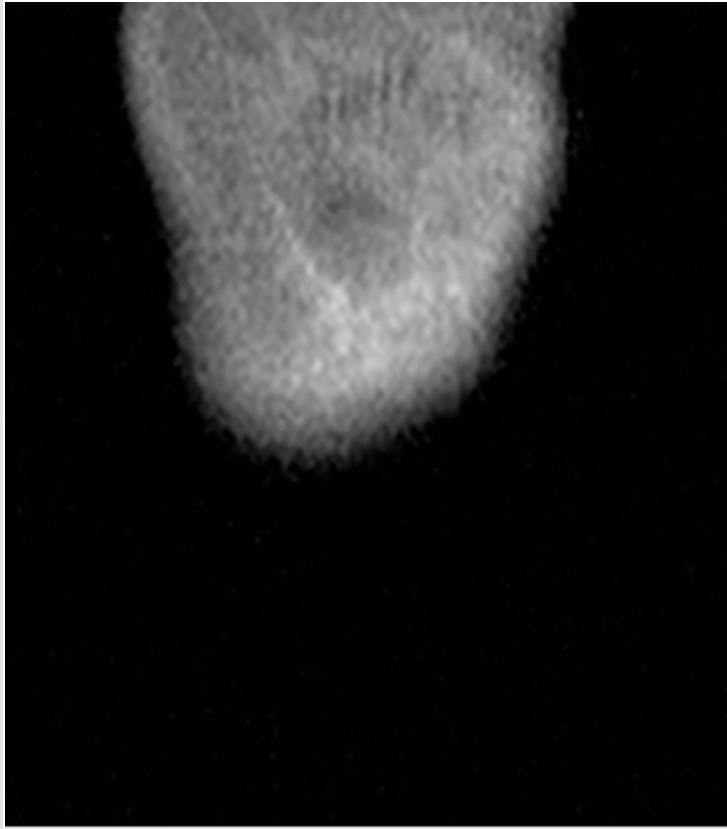

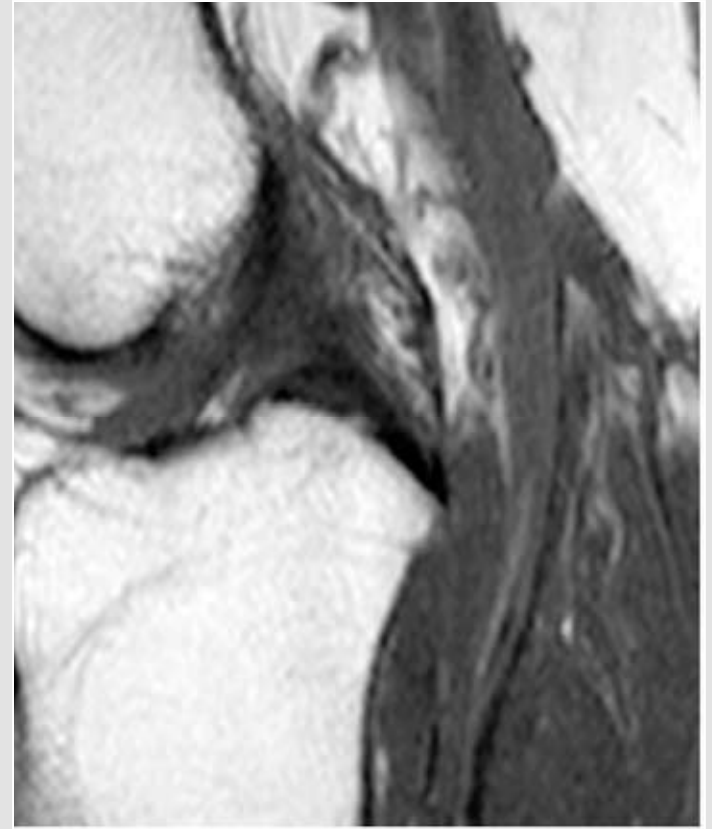

B., K. 61y, w, MRT: cor PD FS, sag PD FS



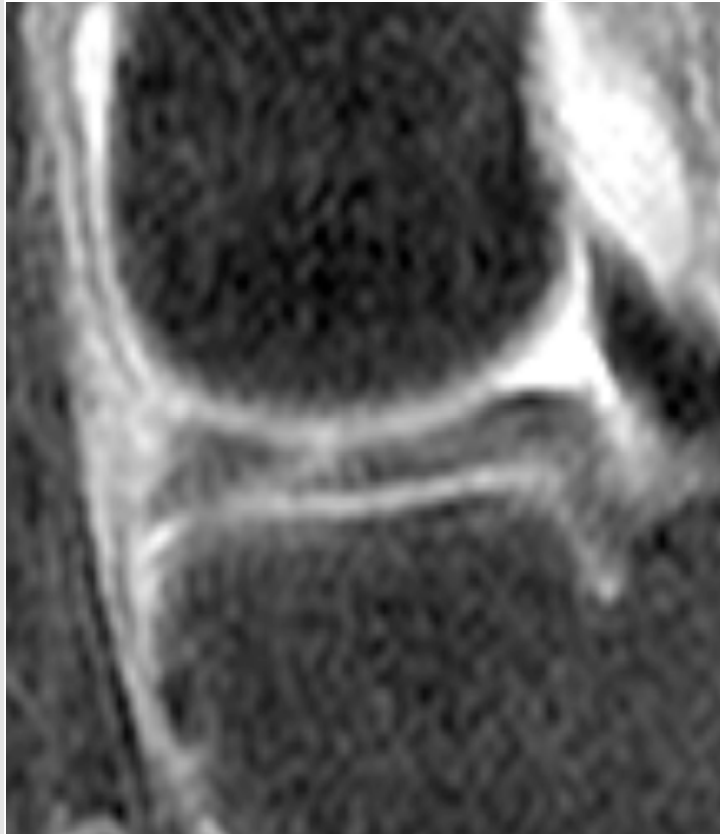

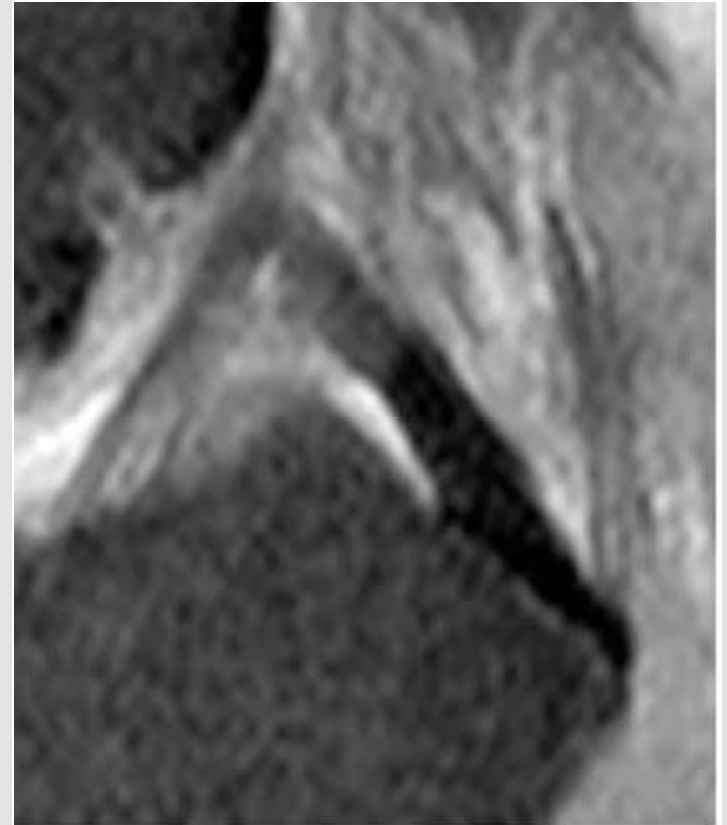

B., K. 61y, w, Arthroskopie



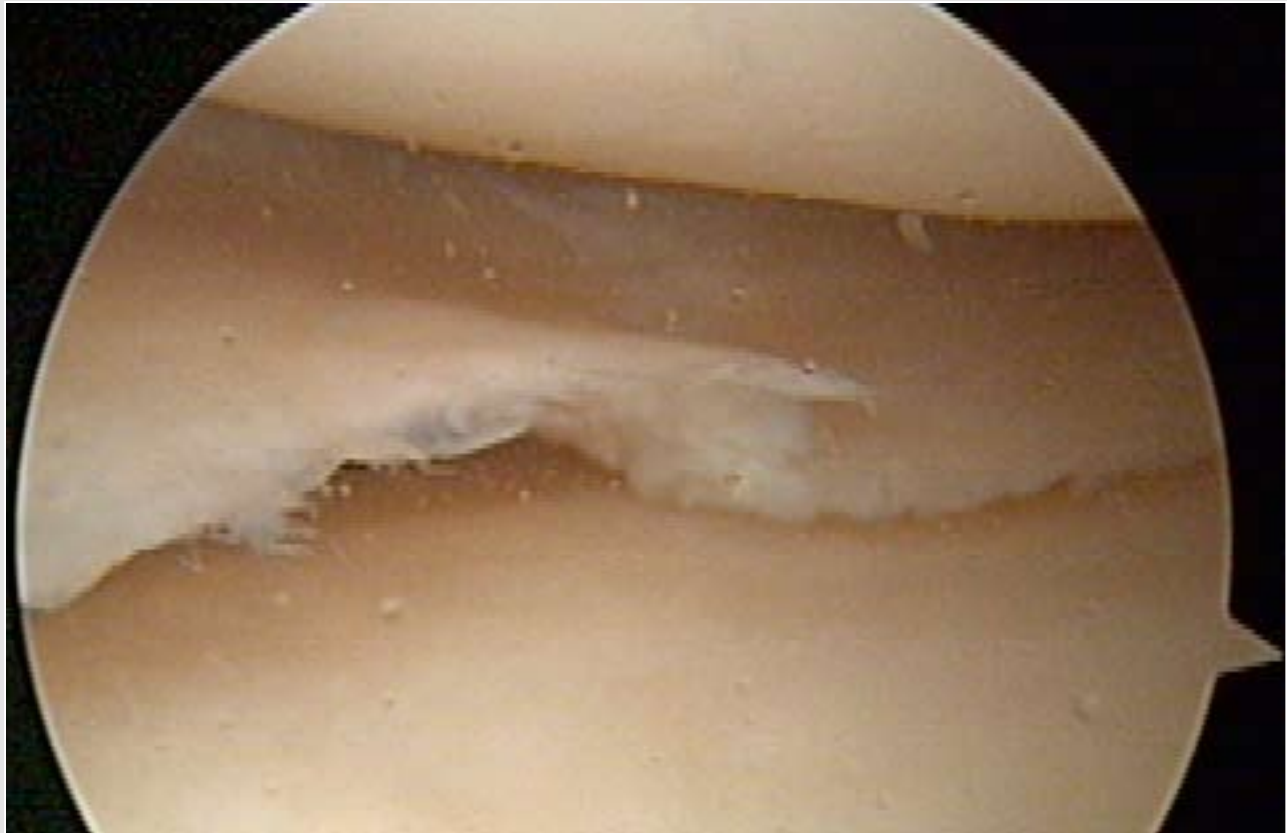

B., K. 61y, w, Arthroskopie



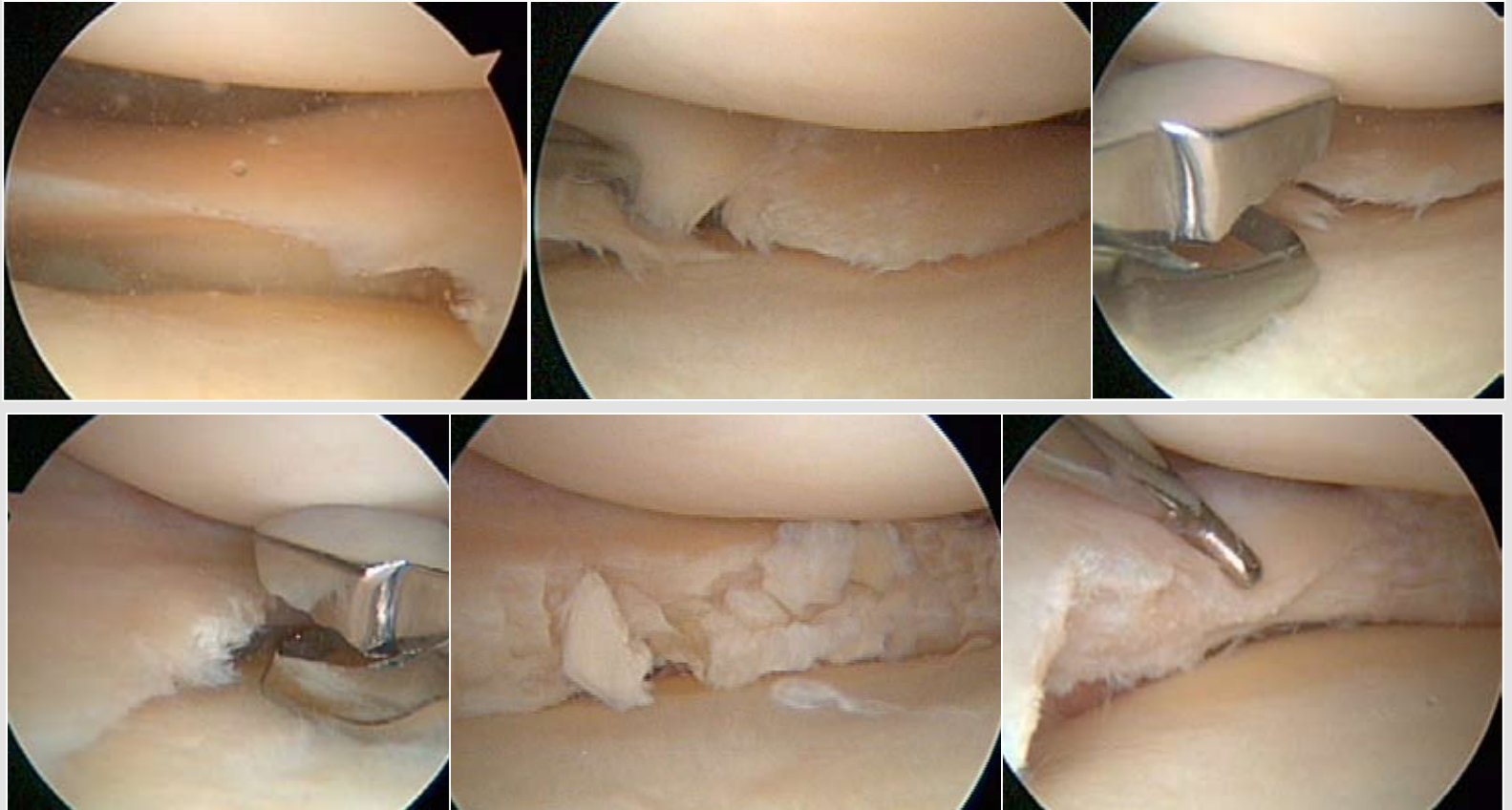

B., K. 61y, w, Arthroskopie



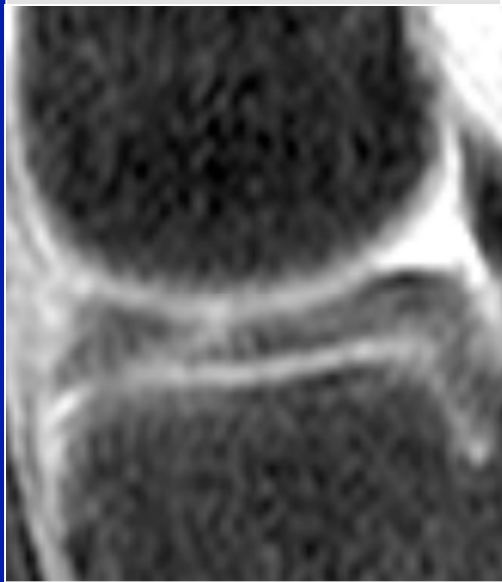

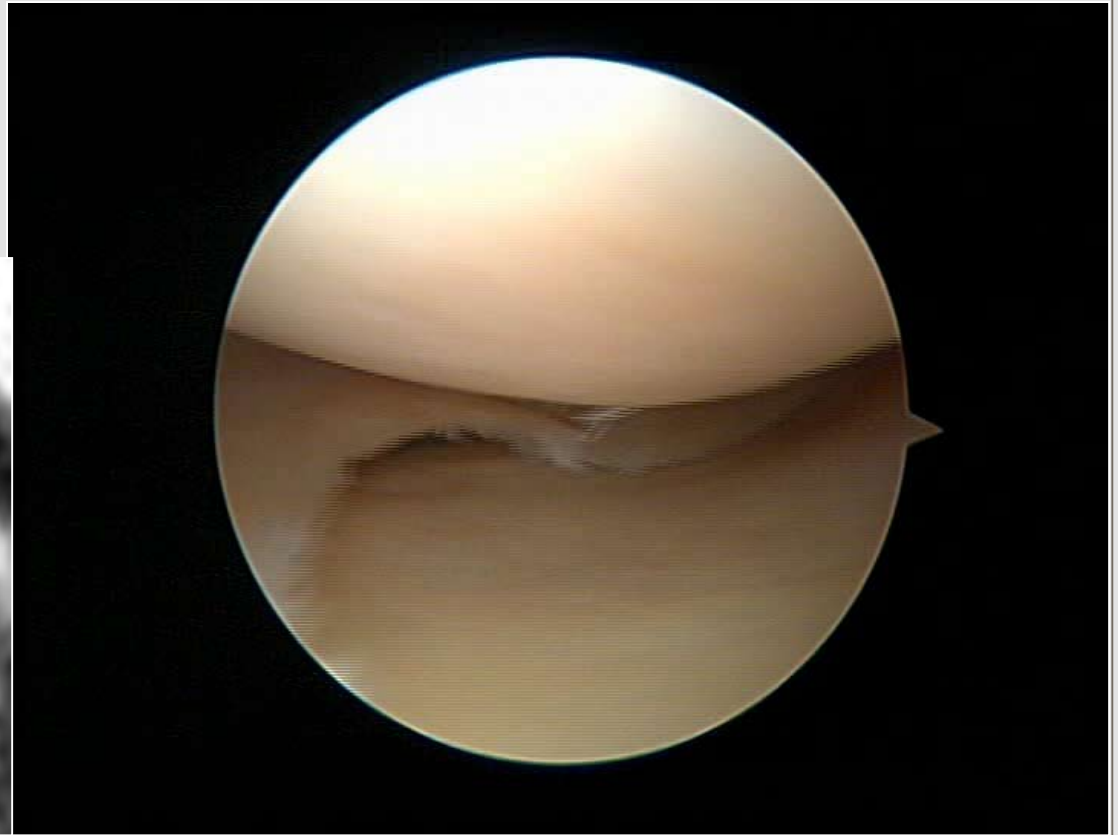

B., K. 61y, w, Arthroskopie



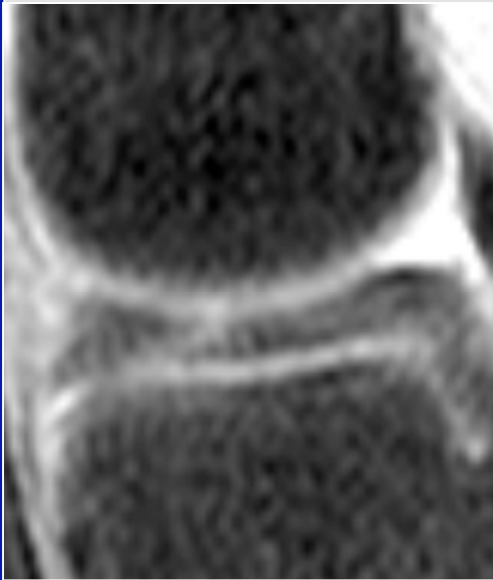

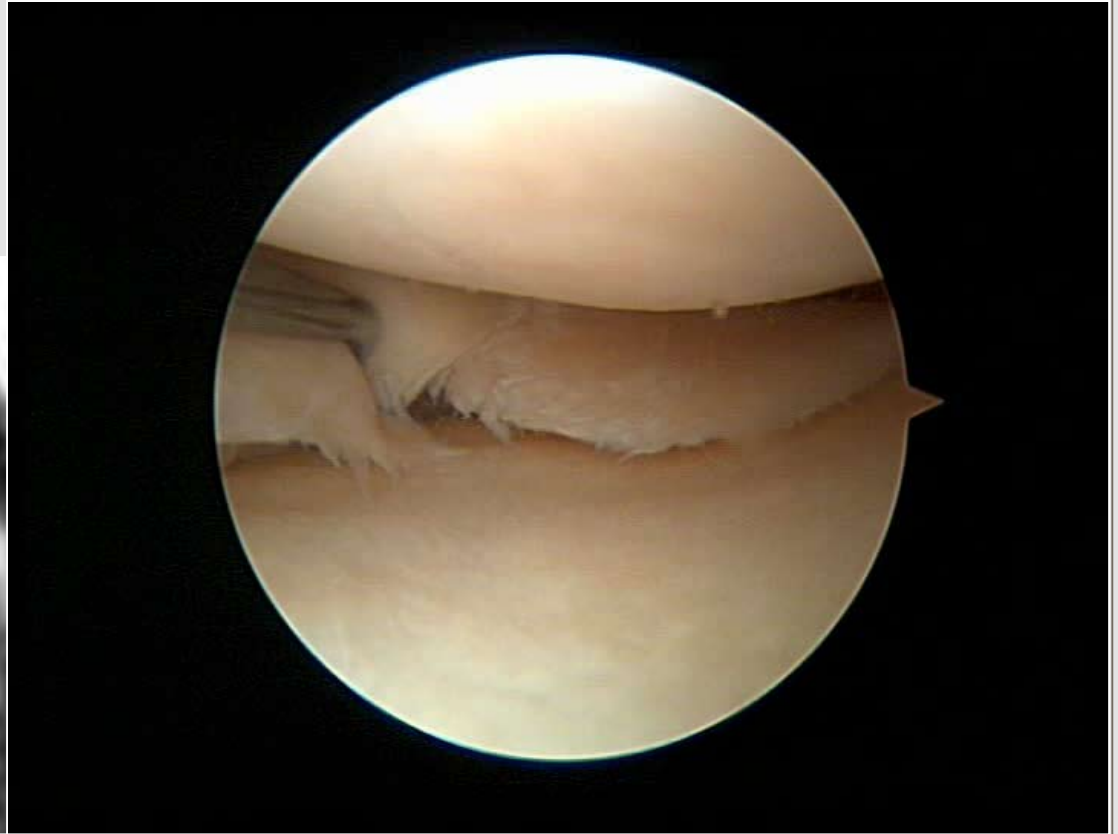

B., K. 61y, w, Arthroskopie



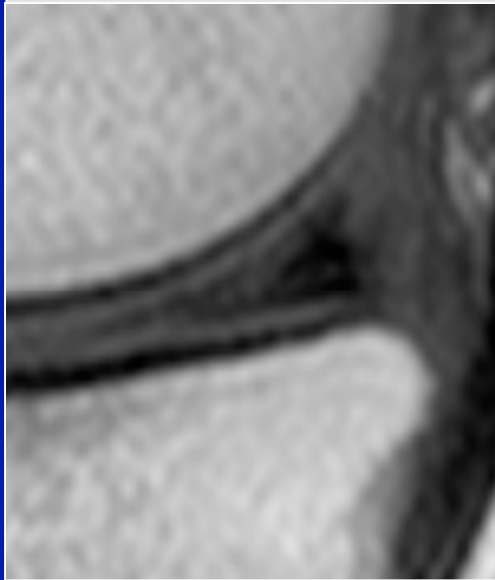

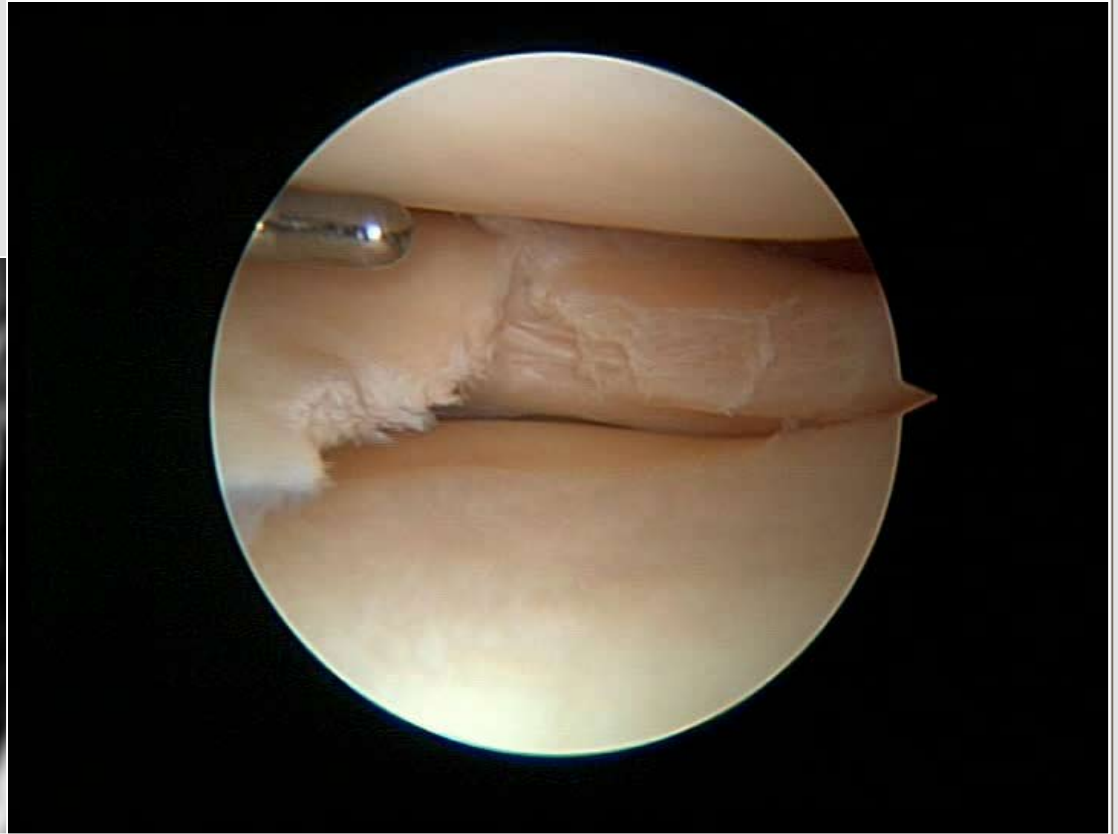

B., K. 61y, w, Arthroskopie

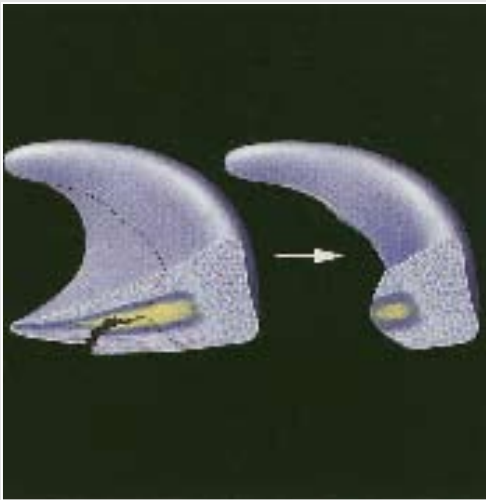

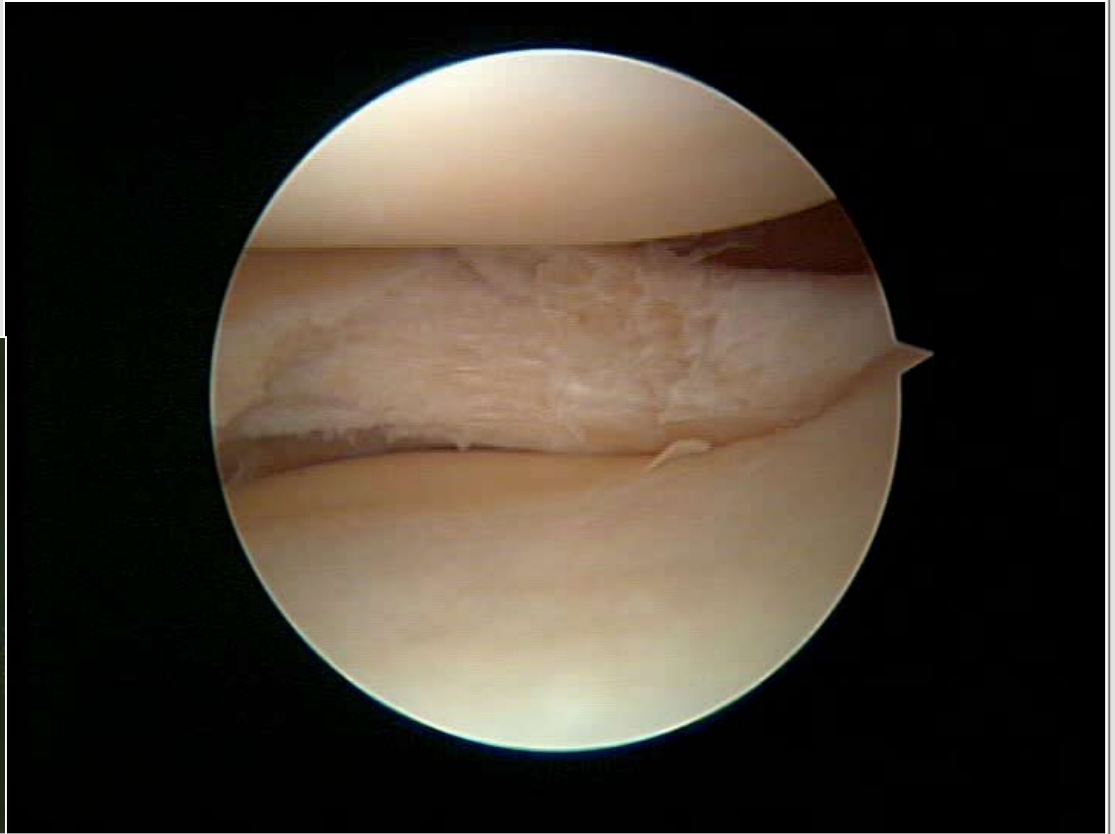

B., K. 61y, w, Arthroskopie

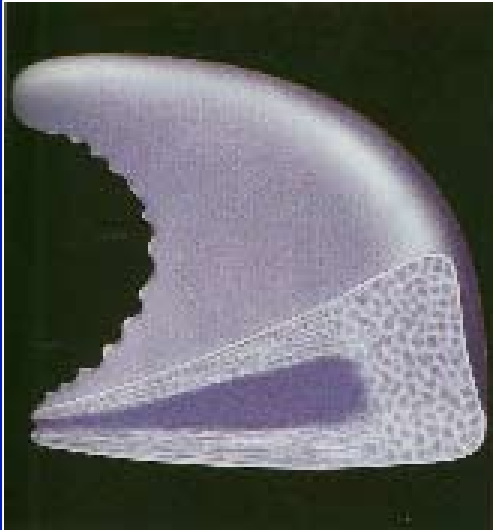

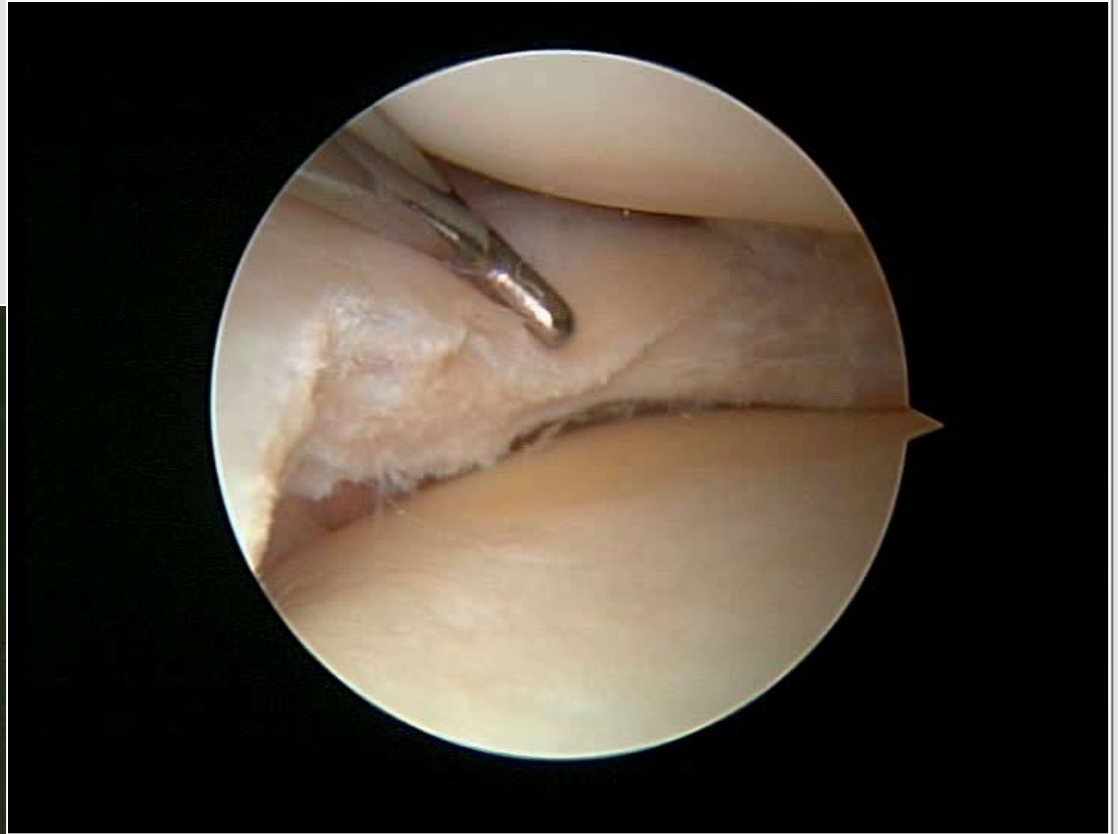

H., K., 32y, w, LCA, AM

- W, 32 J
- Alte VKB Ruptur, jetzt med. KG Sz
- MRT vom 29.11.2006
- OP vom 20.02.2007



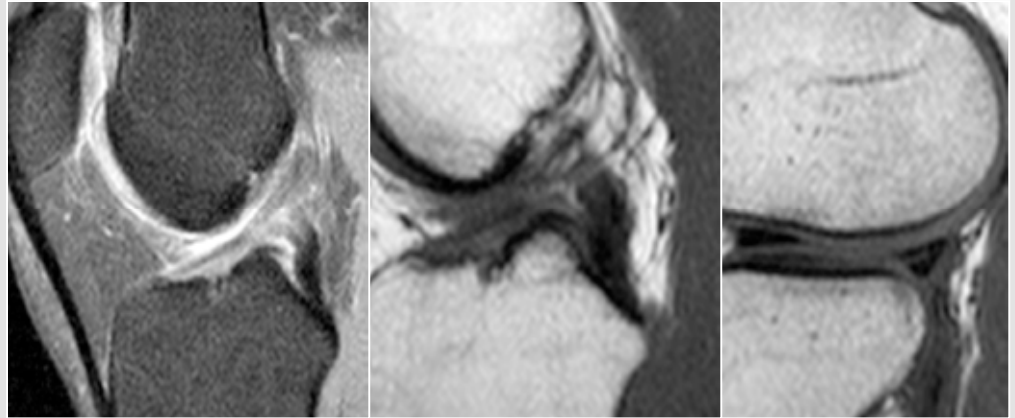

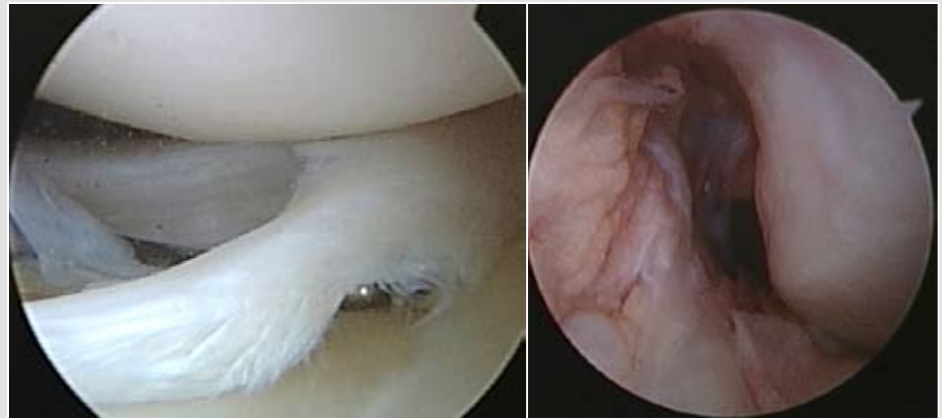

H., K., 32y, w



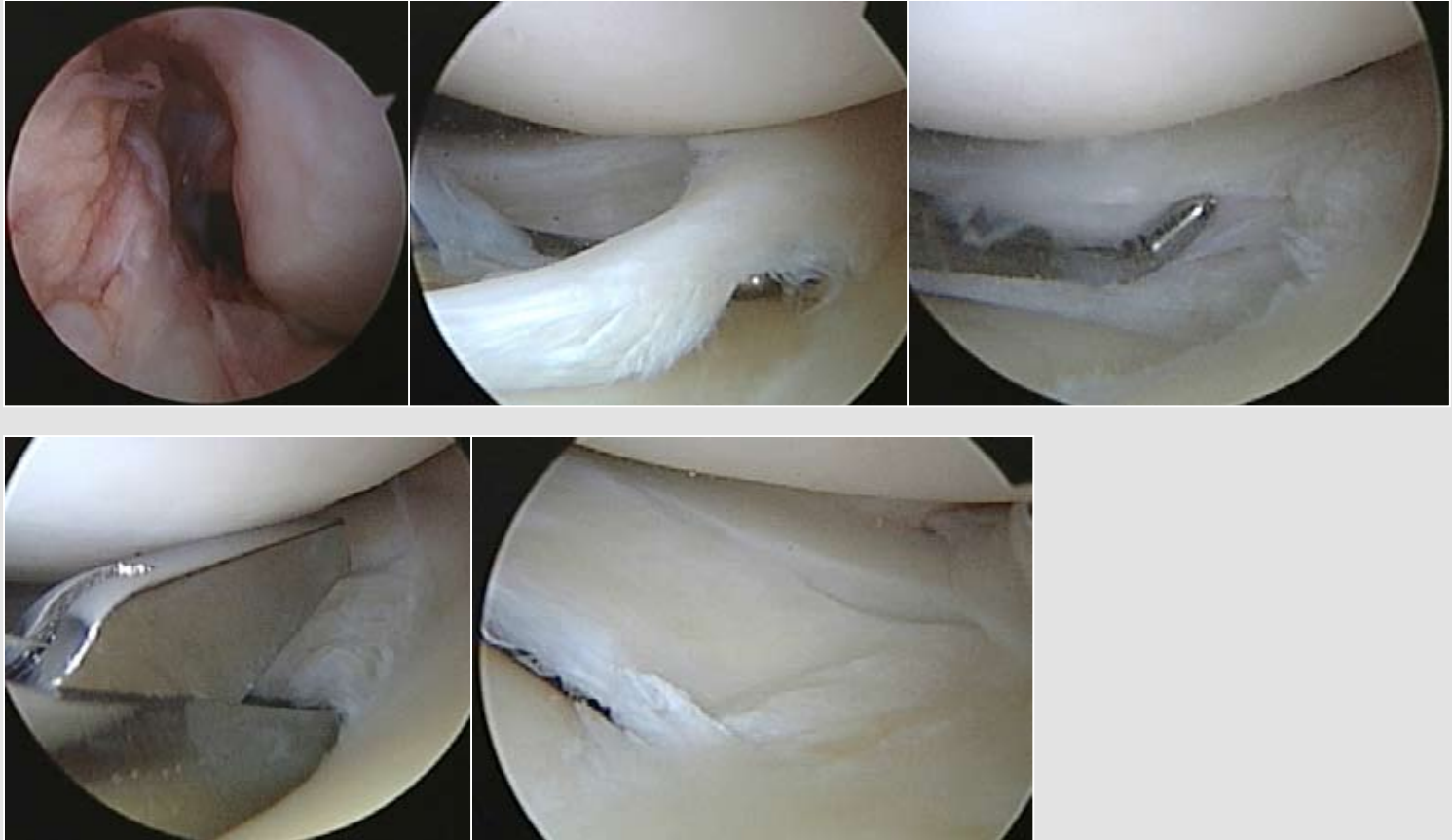

H., K., 32y, w, MRT: sag T1 TSE, cor PD FS



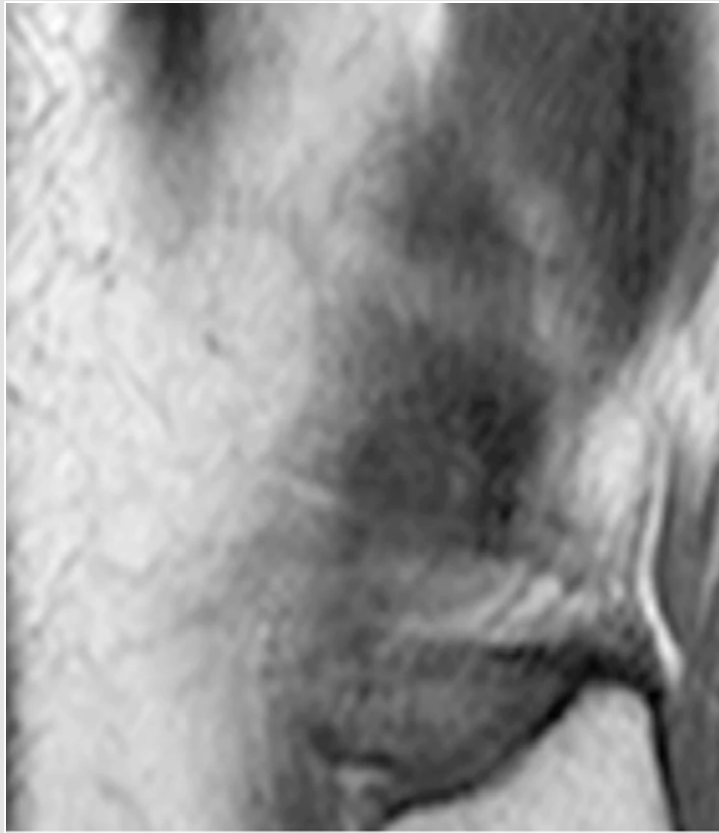

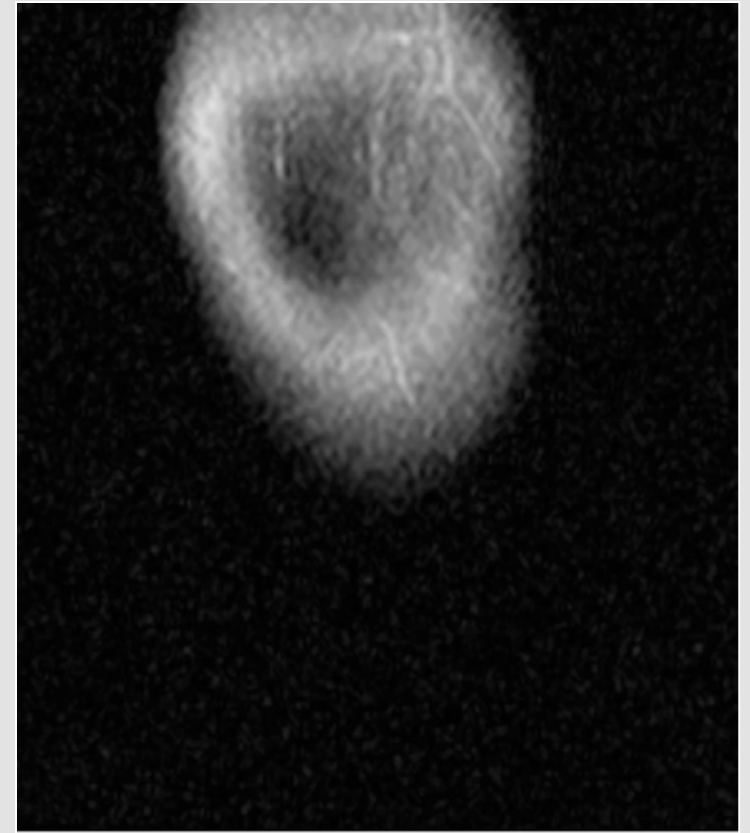

H., K., 32y, w, MRT: sag PD FS



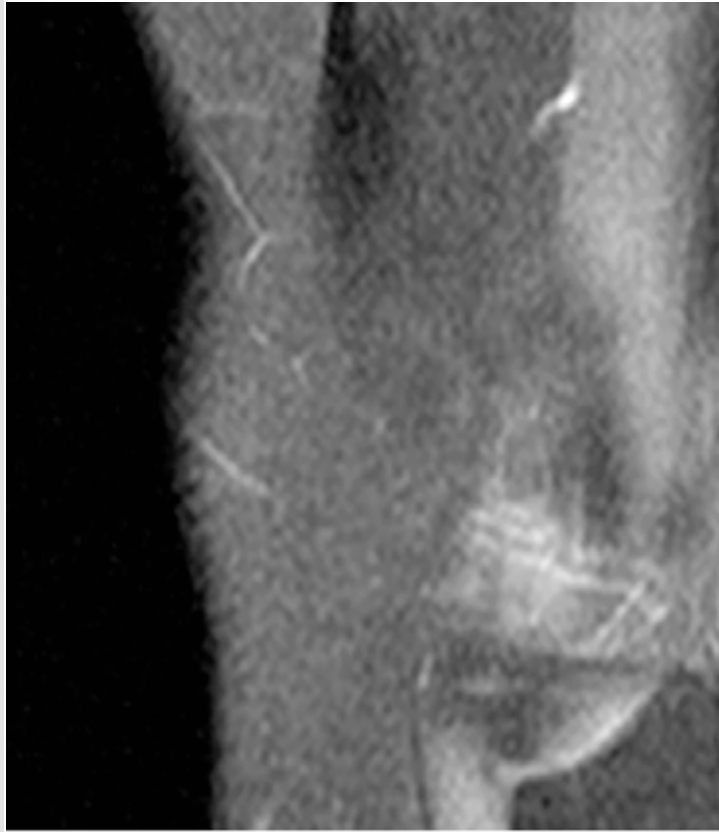

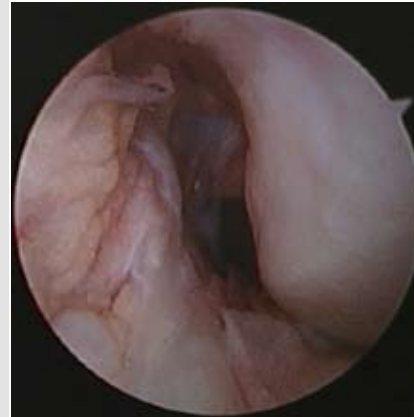

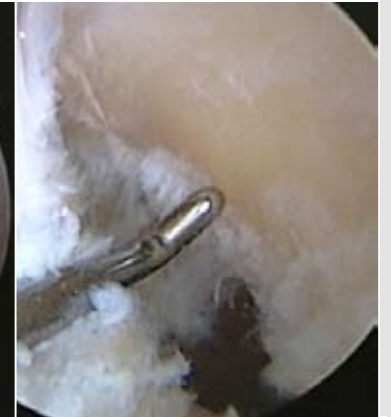

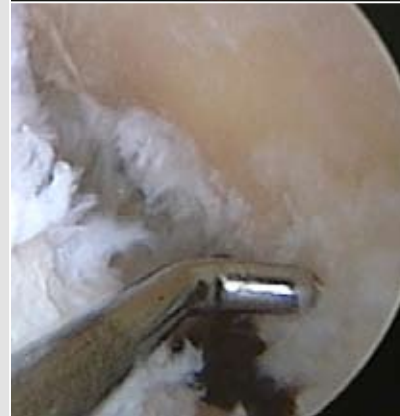

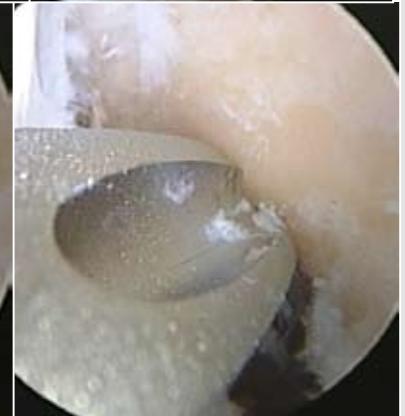

H., K., 32y, w, Arthroskopie

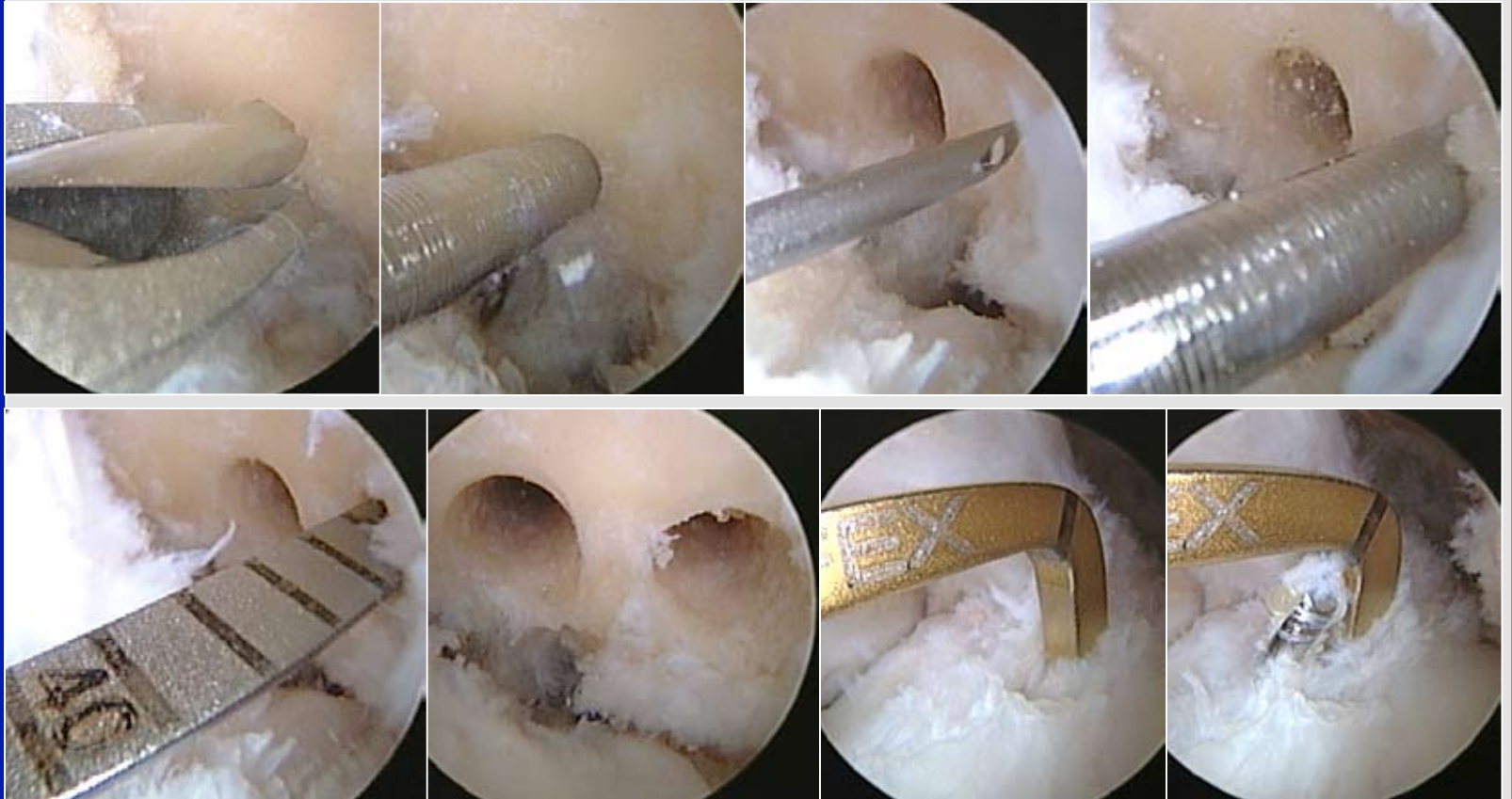

H., K., 32y, w, Arthroskopie

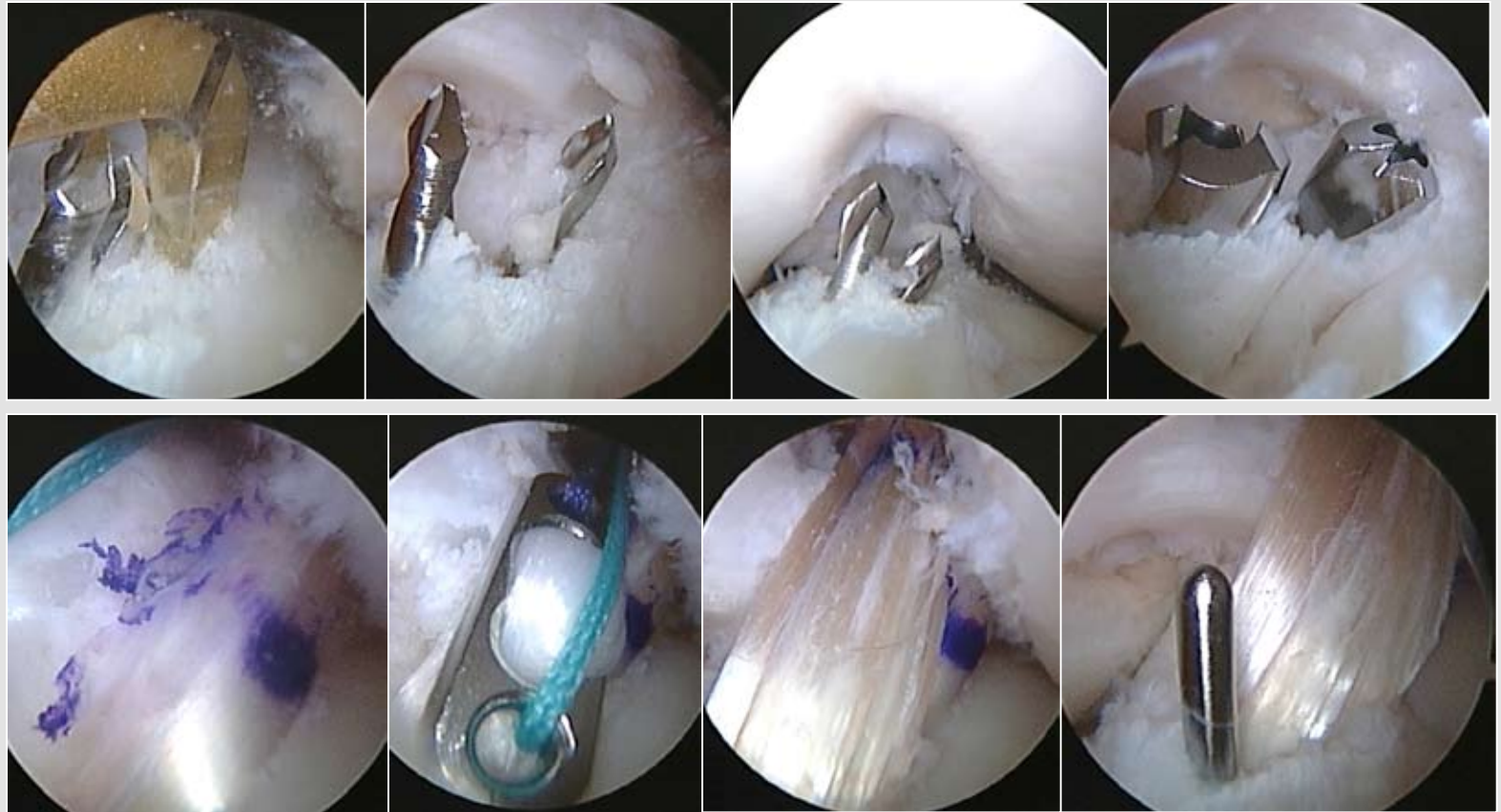

N., J., 49y, m

- M, 49J
- Regelmäßiger Fußballspieler
- Lat. KG Sz
- MRT vom 19.11.2006
- OP vom 23.01.2007



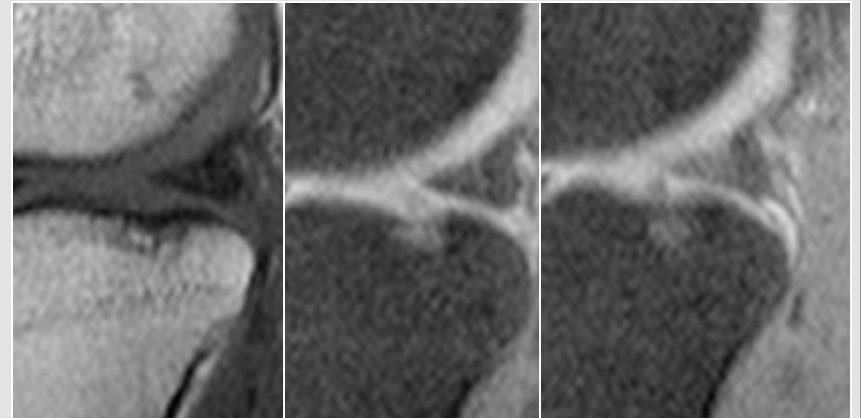

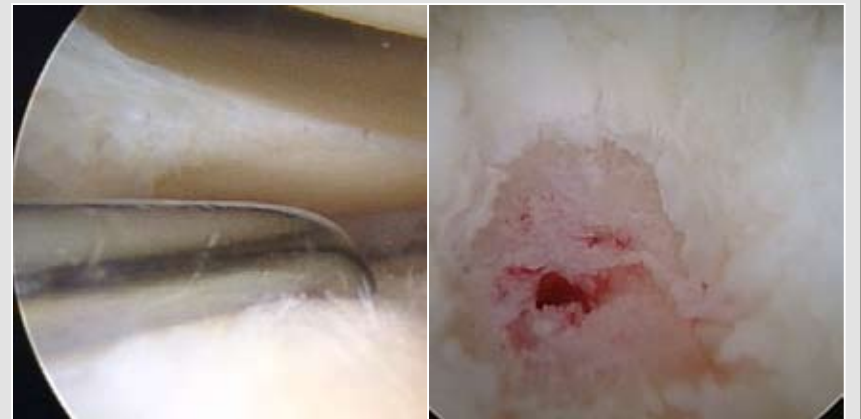

N., J., 49y, m, MRT: cor PD FS, sag T1 TSE



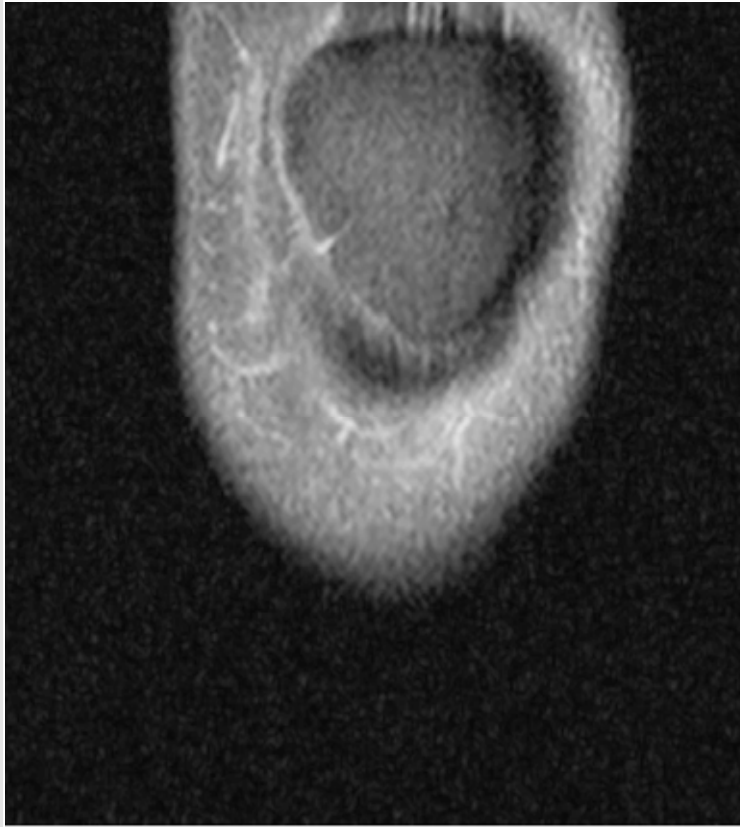

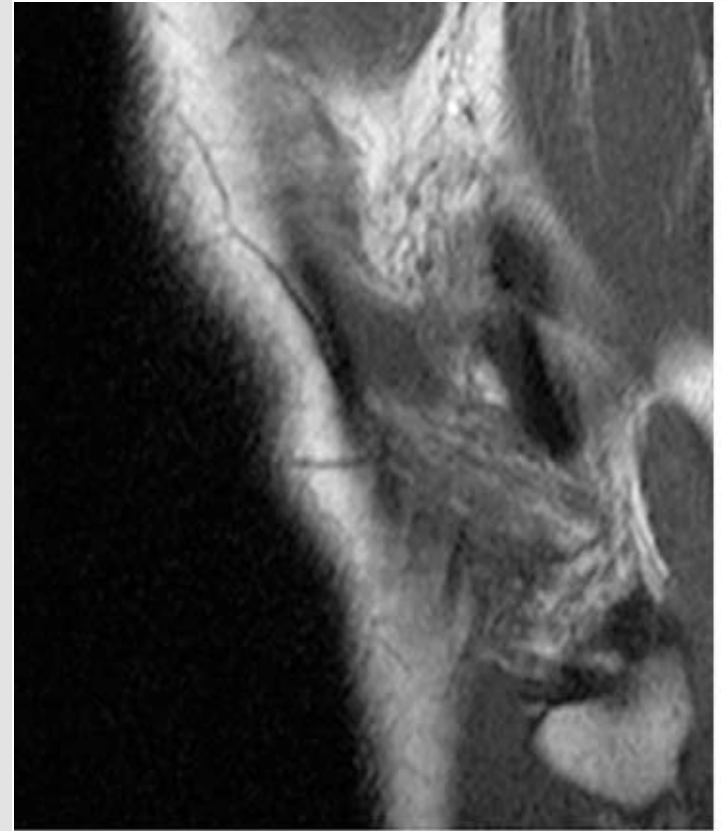

N., J., 49y, m, MRT: sag PD FS, rad T2 FFE



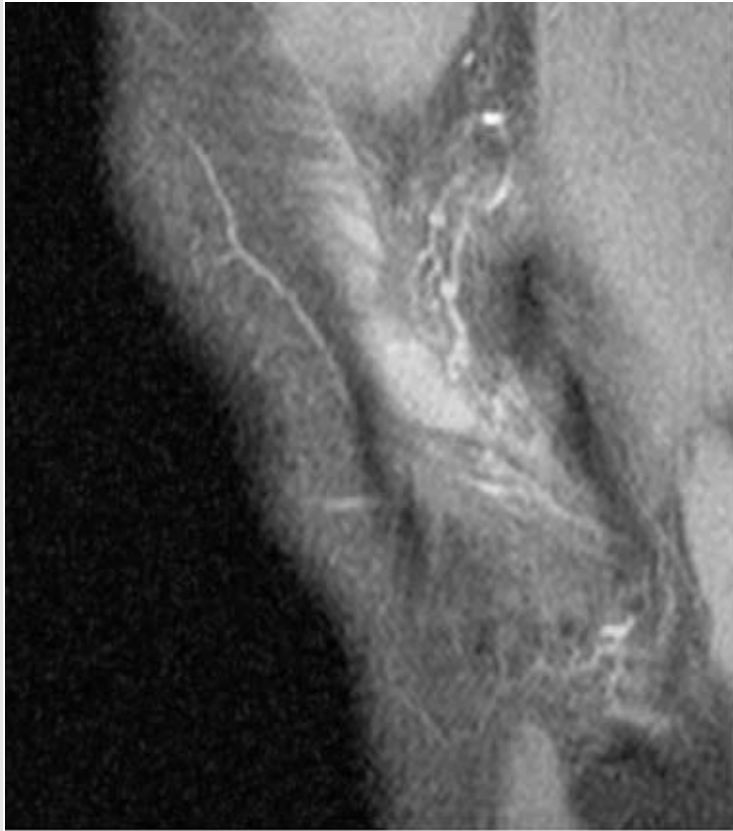

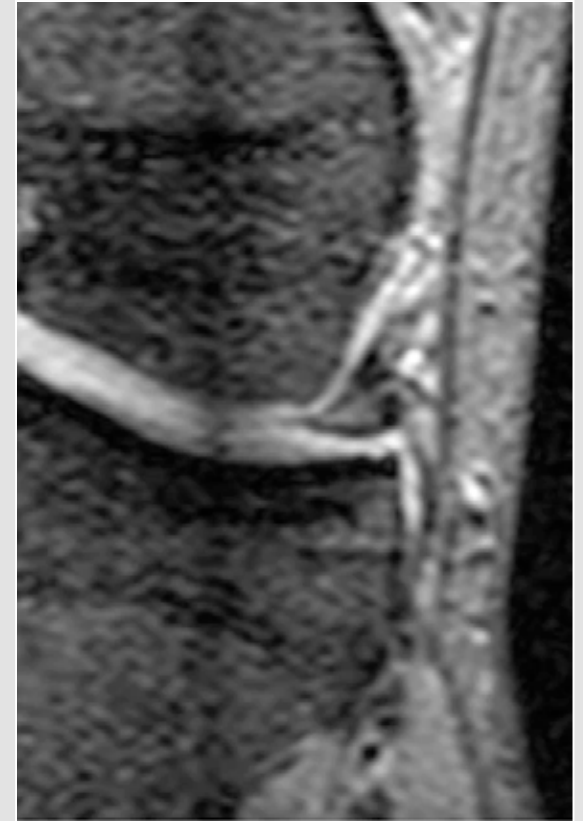

N., J., 49y, m, MRT: IV.° Knorpelschaden



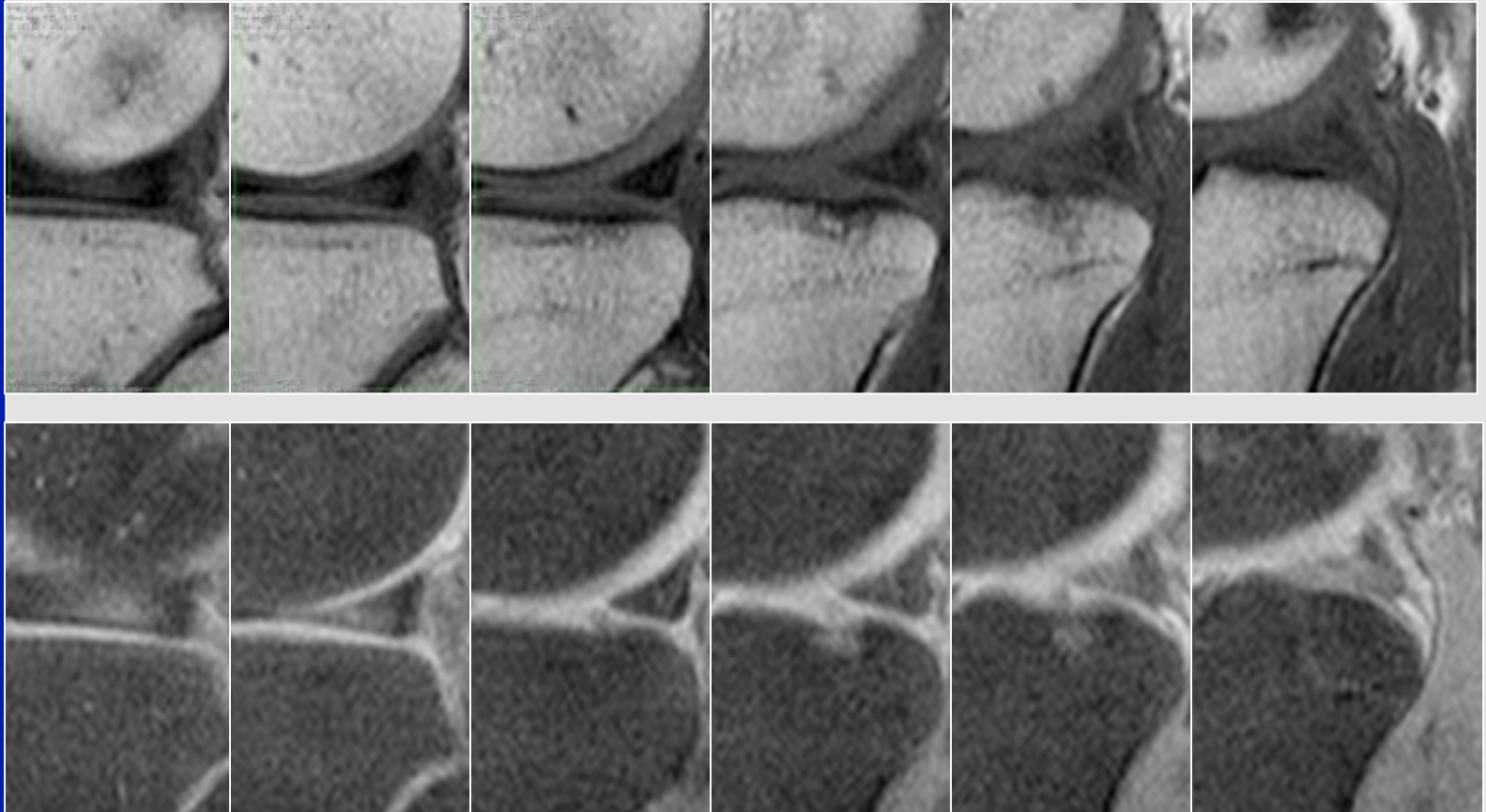

N., J., 49y, m, Arthroskopie



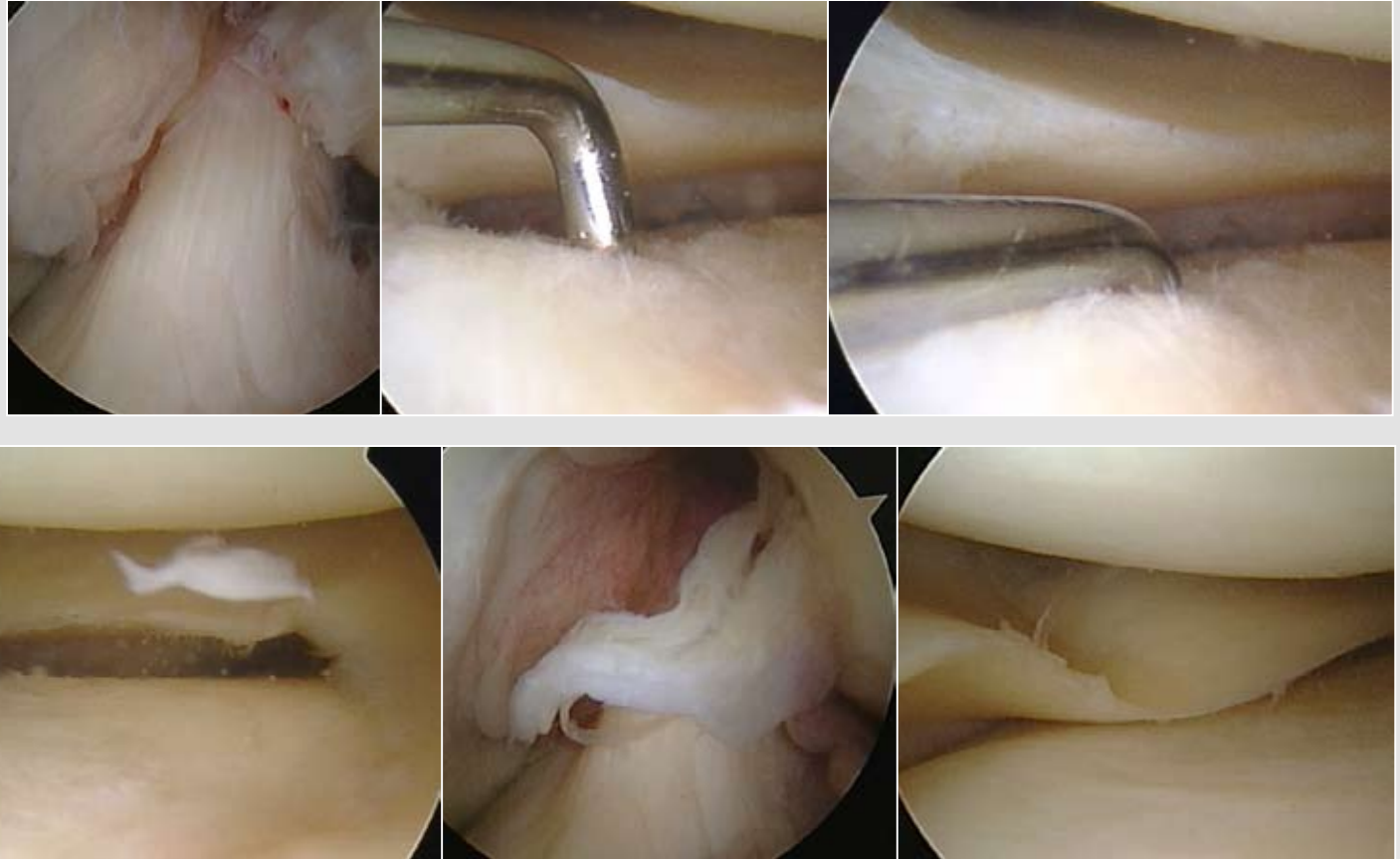

N., J., 49y, m, Arthroskopie



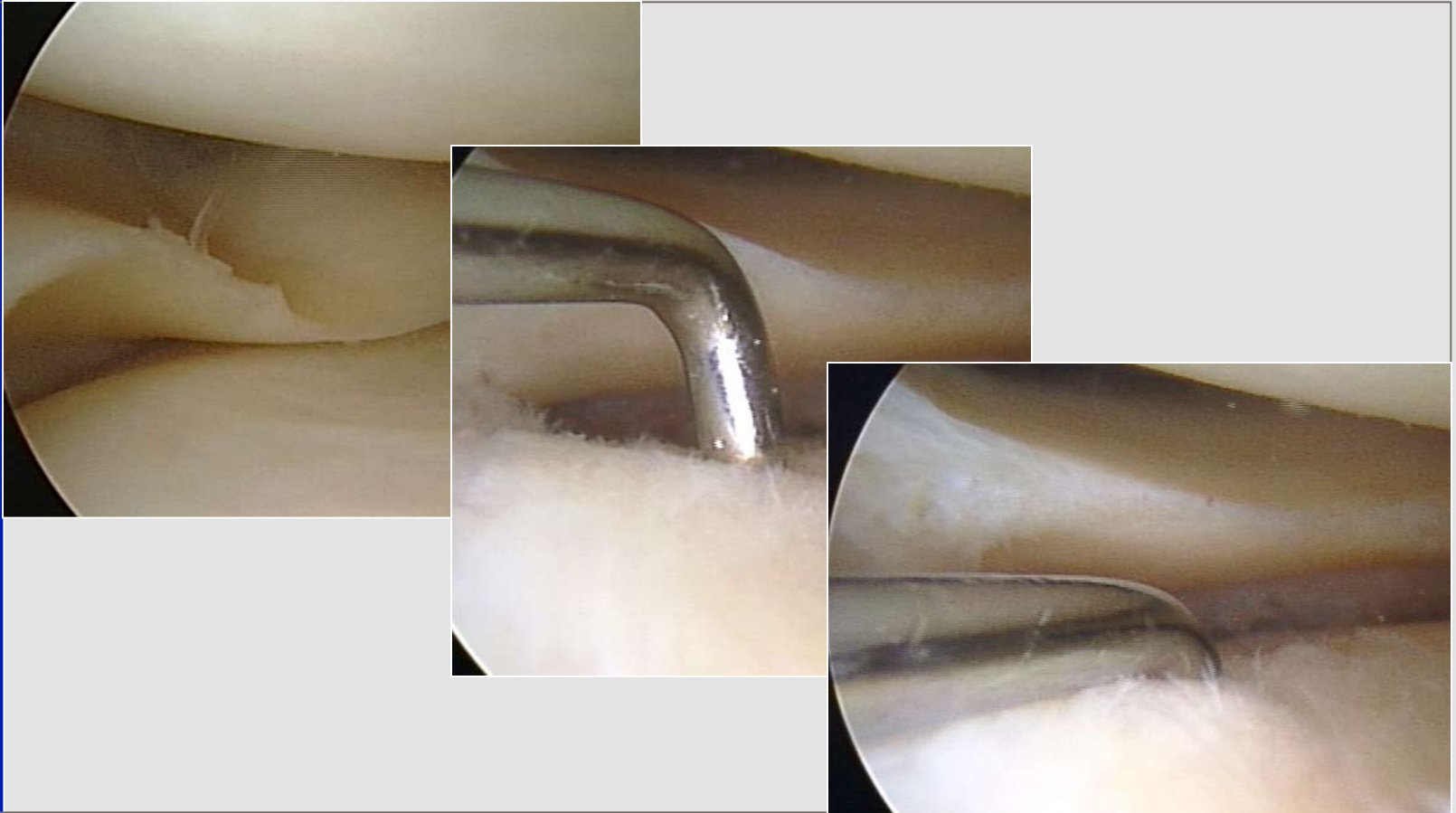

N., J., 49y, m, Arthroskopie



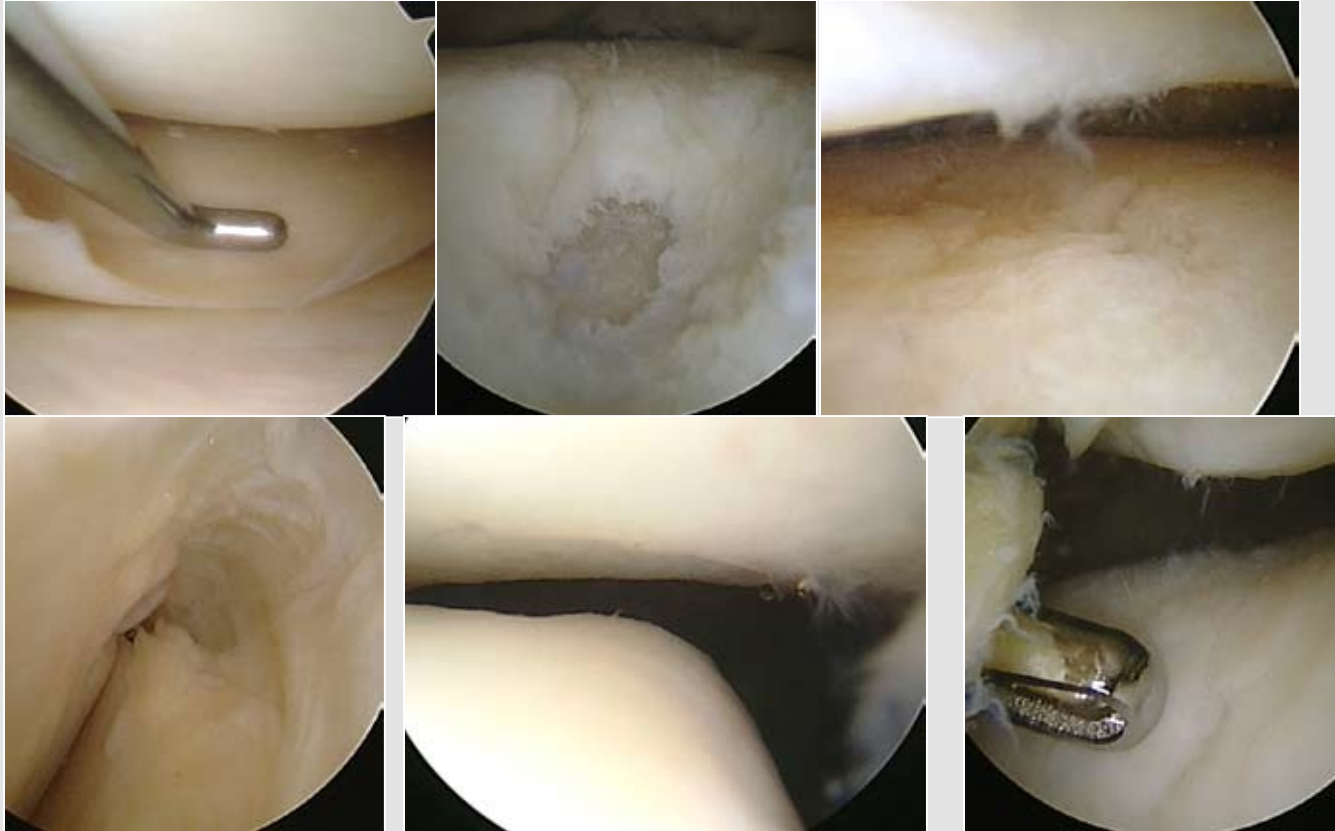

N., J., 49y, m, Arthroskopie



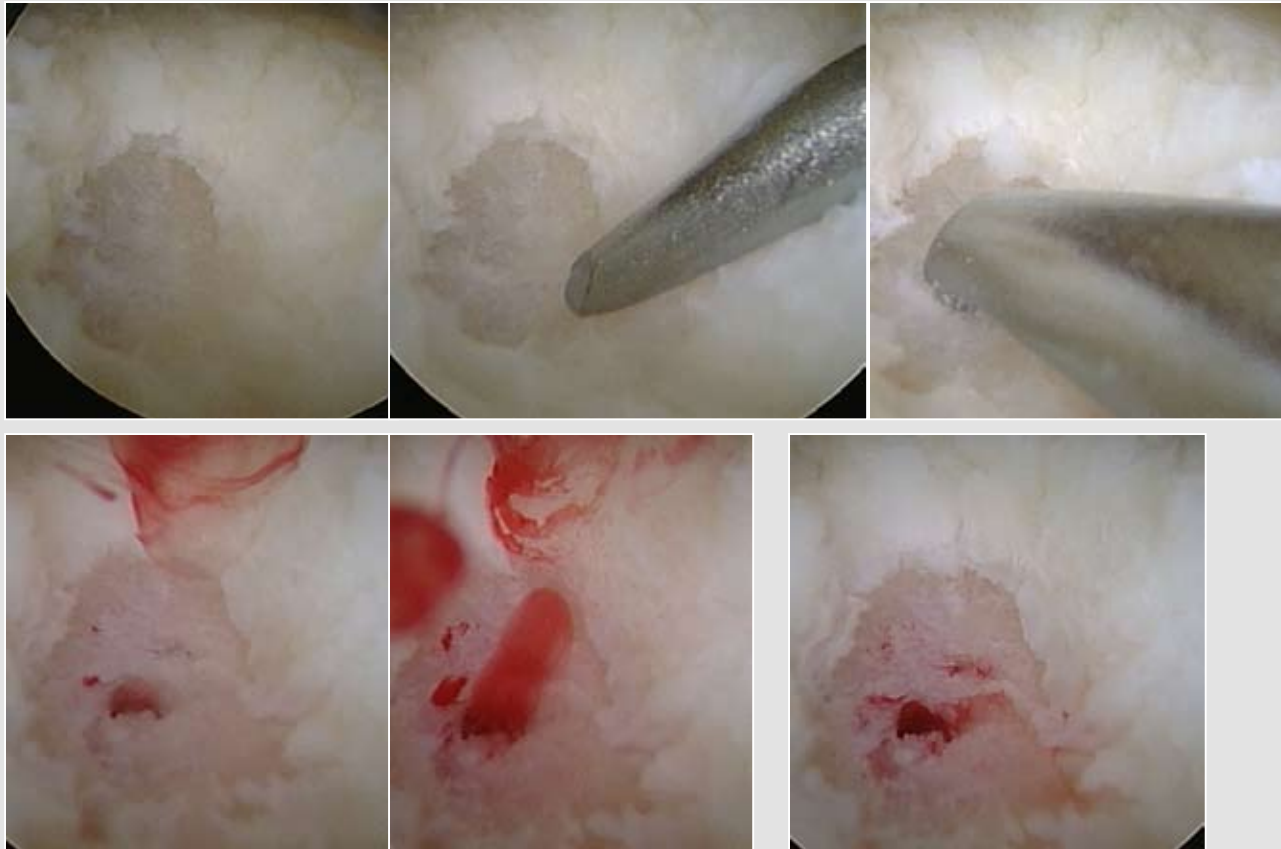

N., J., 49y, m, Arthroskopie



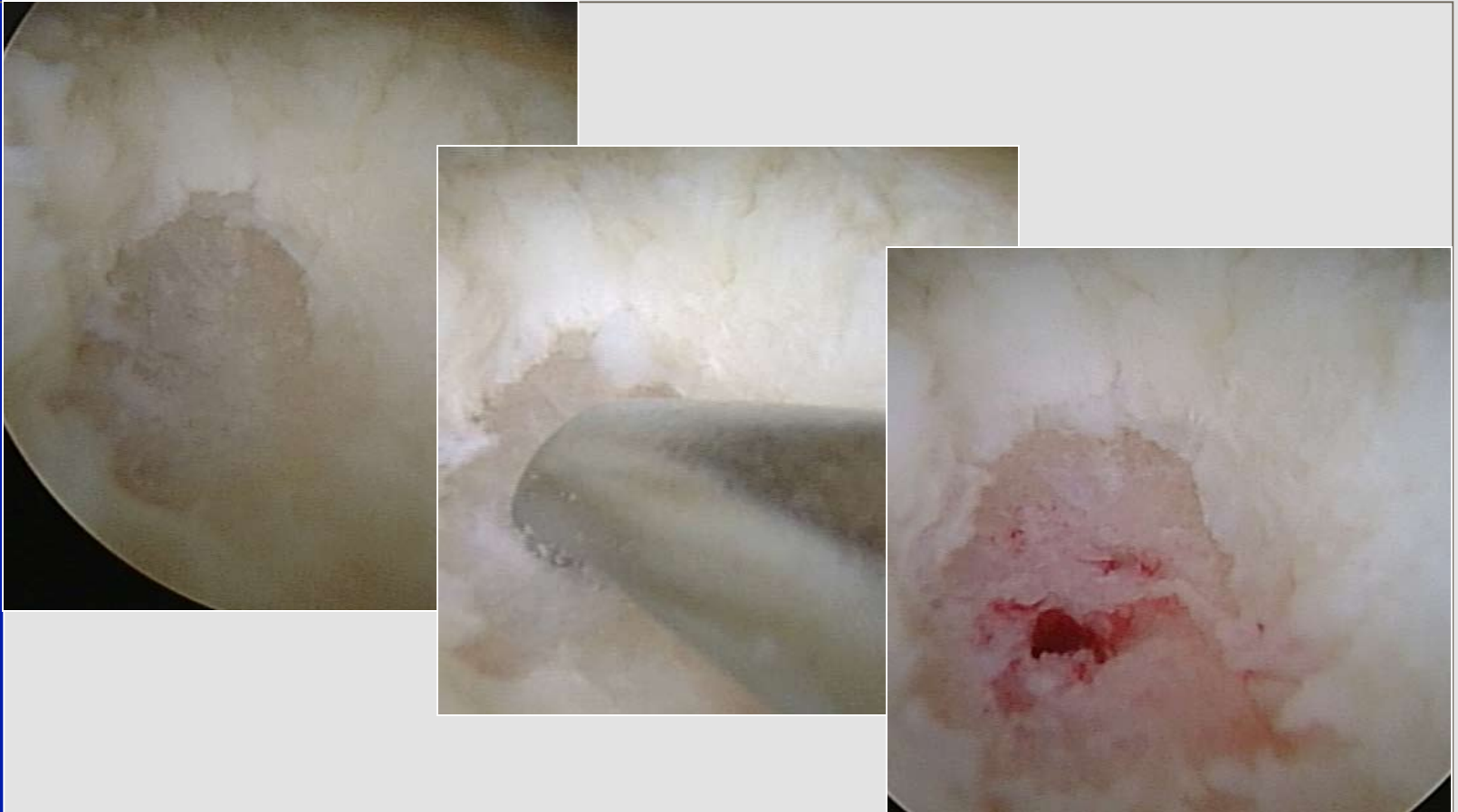

N., J., 49y, m, Arthroskopie



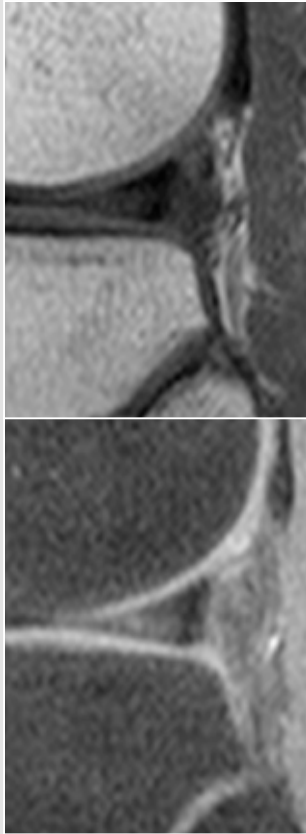

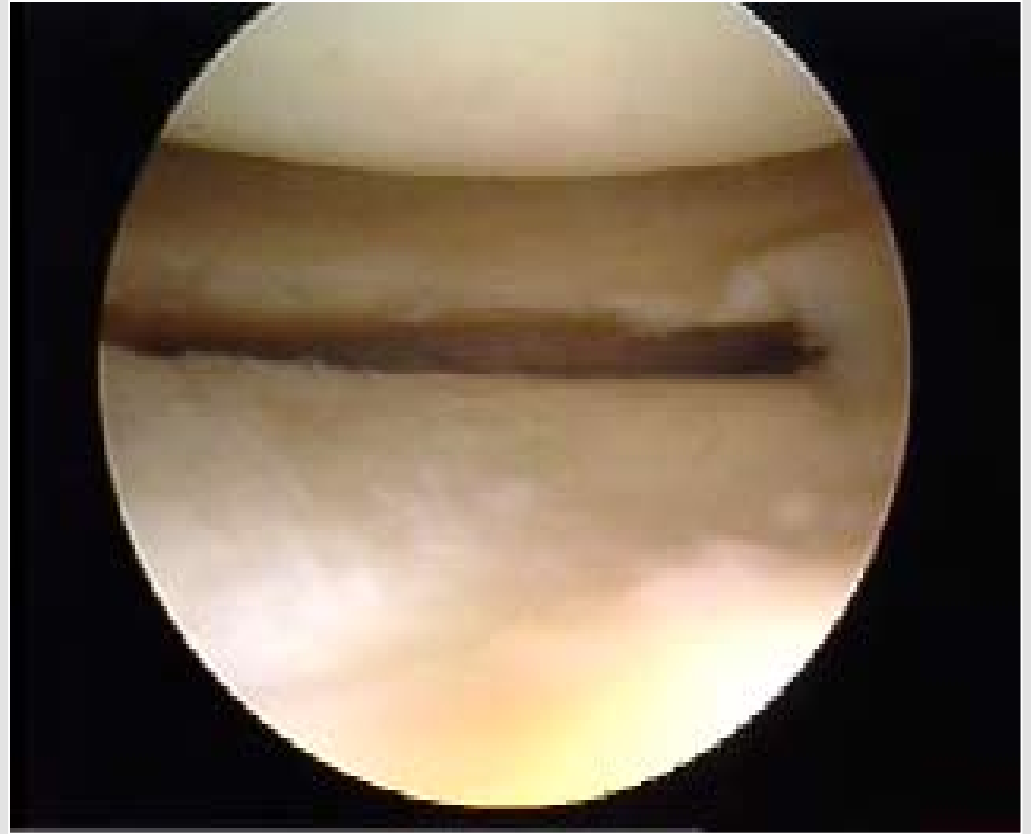

N., J., 49y, m, Knorpelschaden

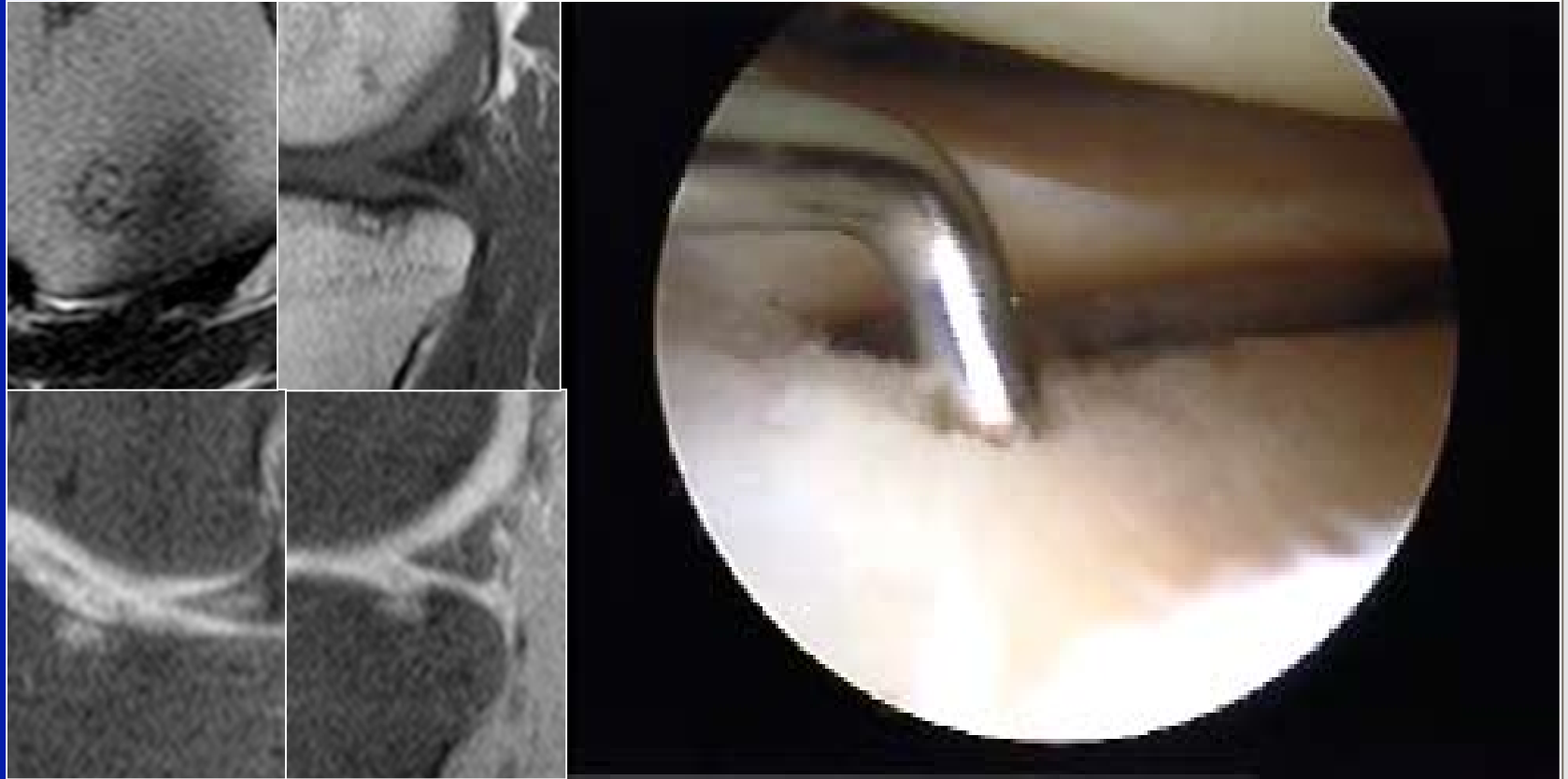

N., J., 49y, m, Arthroskopie

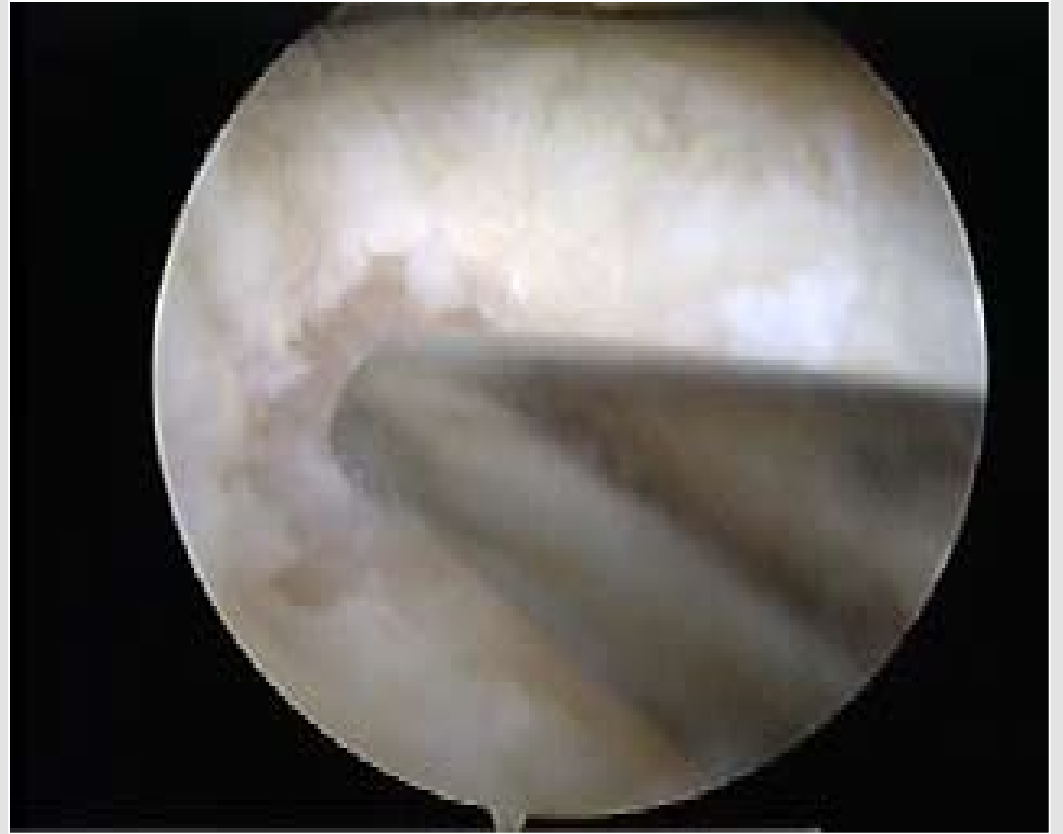

B., Th., 42y, m

- M, 42y
- Verdrehtrauma vor 10 Tagen
- Lat. KG Sz
- MRT vom 15.01.2007
- OP vom 06.02.2007



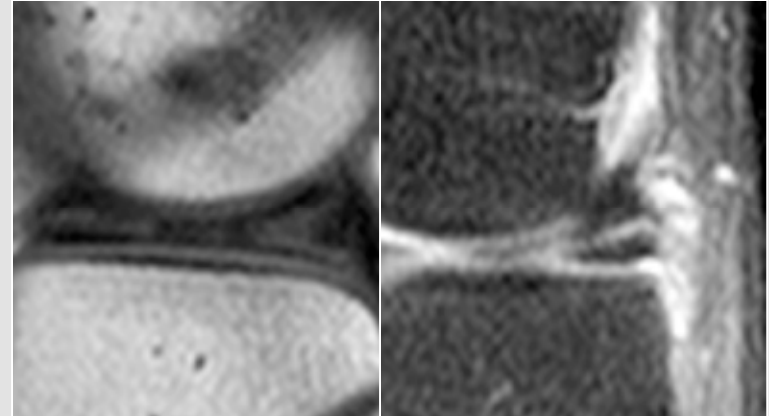

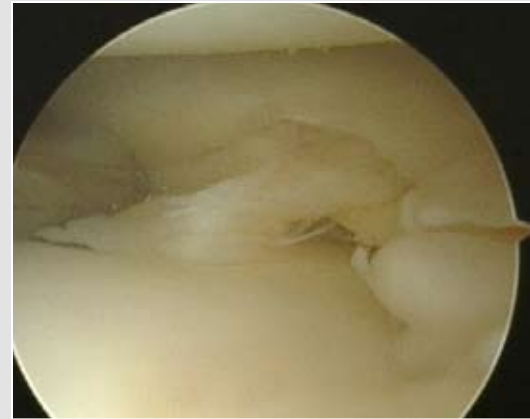

B., Th., 42y, m, MRT: sag T1 TSE, cor PD FS



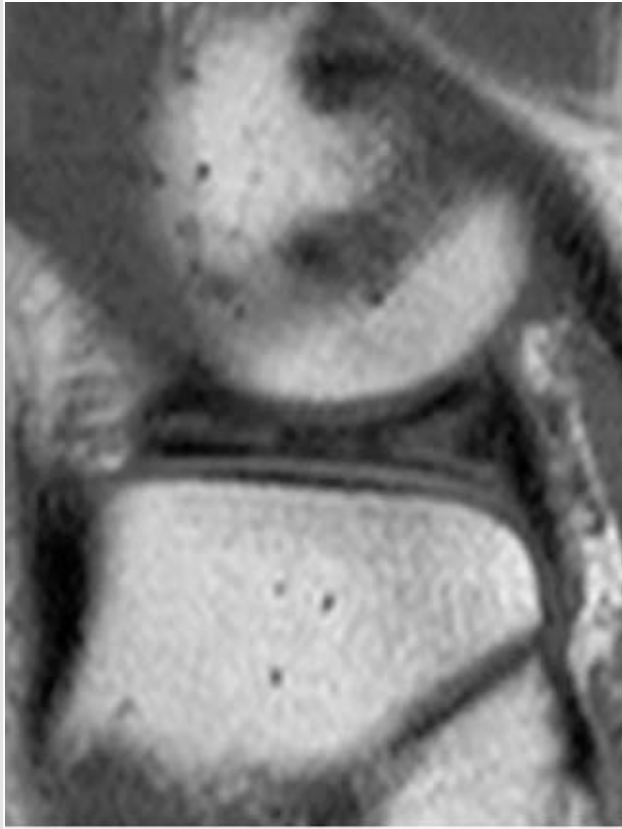

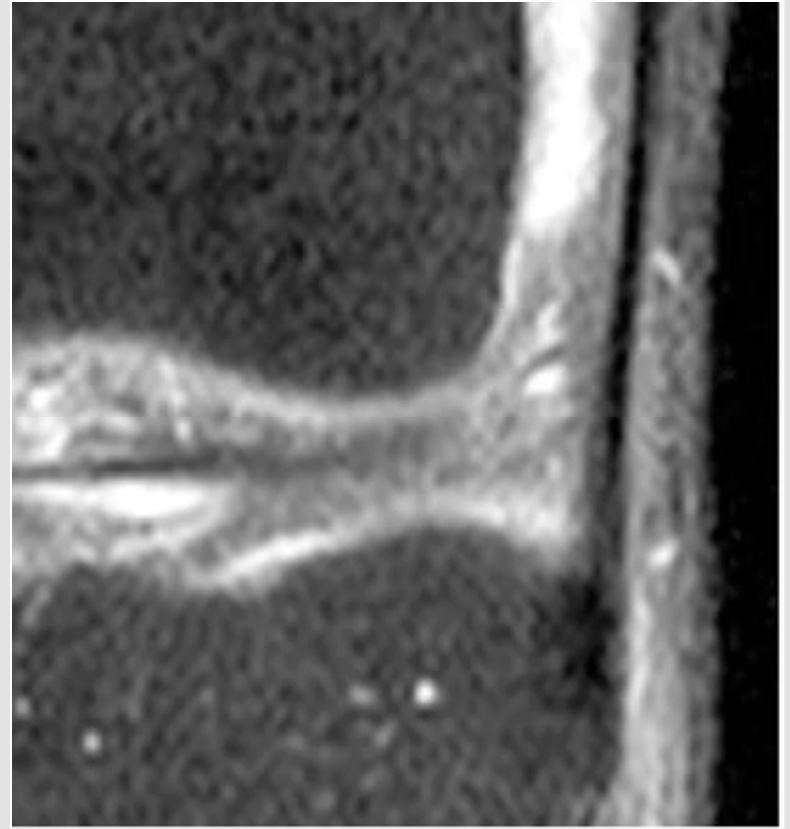

B., Th., 42y, m, MRT: sag T1 TSE, cor PD FS

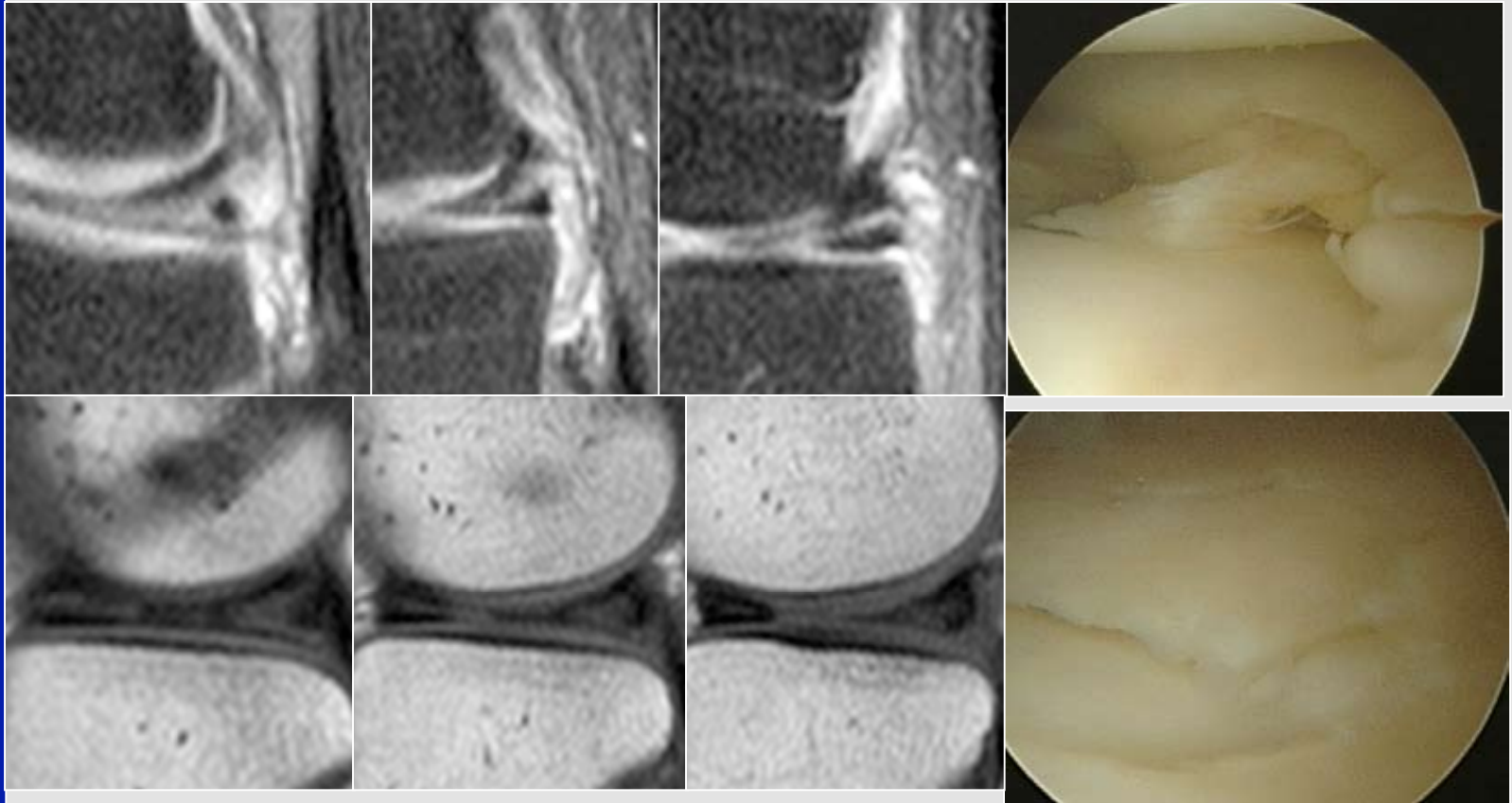

B., Th., 42y, m, Arthroskopie

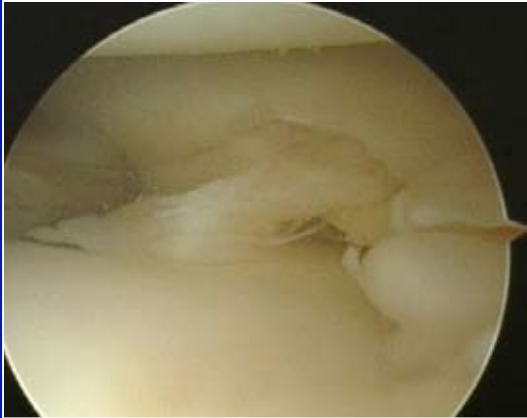

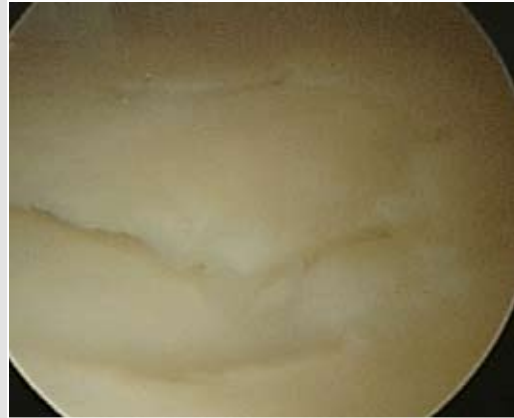

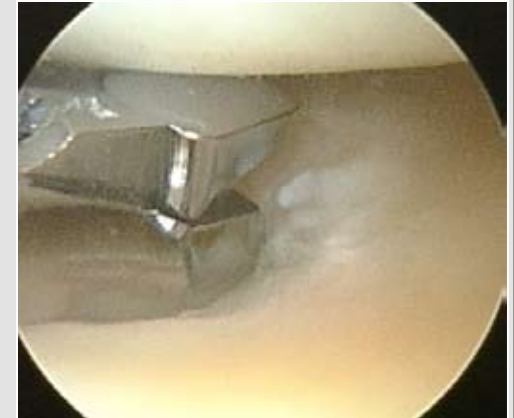

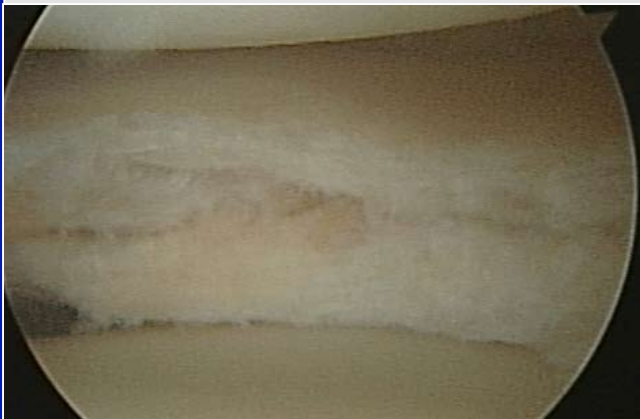

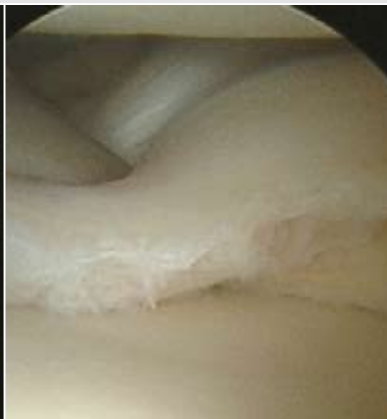

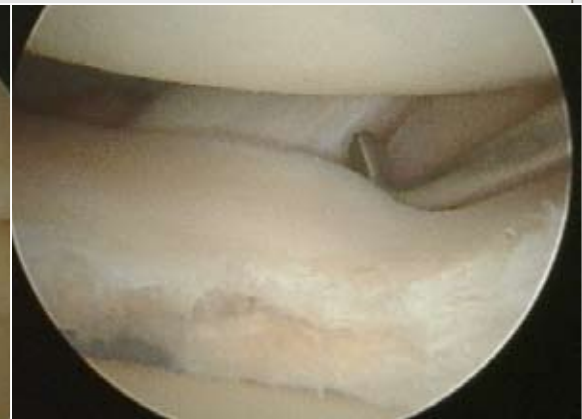

Sch., H., 42y, w

- W, 42y
- Langstreckenläuferin
- Z.n. Patellalux. links. Z.n. 2x Arthroskopie
- V.a. Knorpelschaden
- Linkes Knie
- MRT vom 01.12.2006
- OP vom 15.01.2007



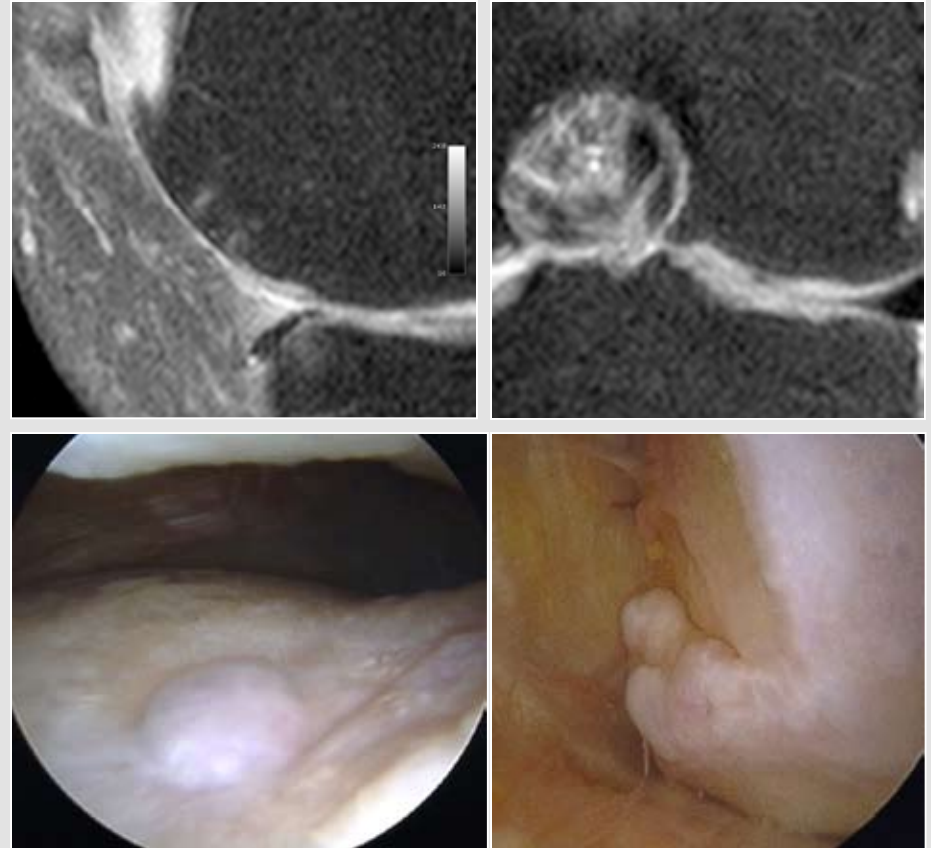

Sch., H., 42y, w, MRT: sag T1 TSE, cor PD FS



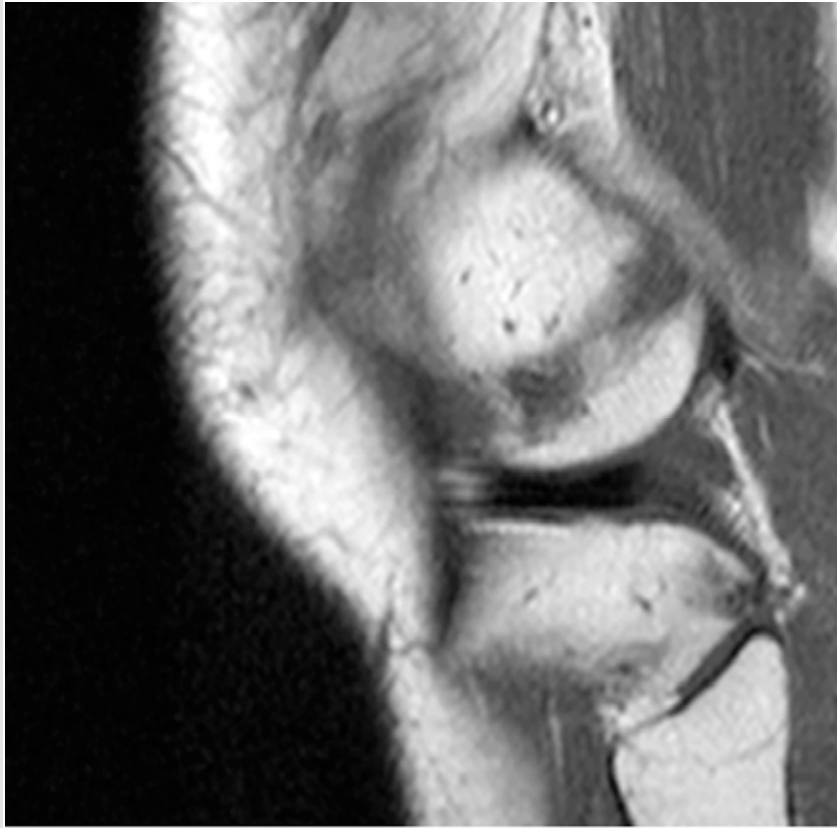

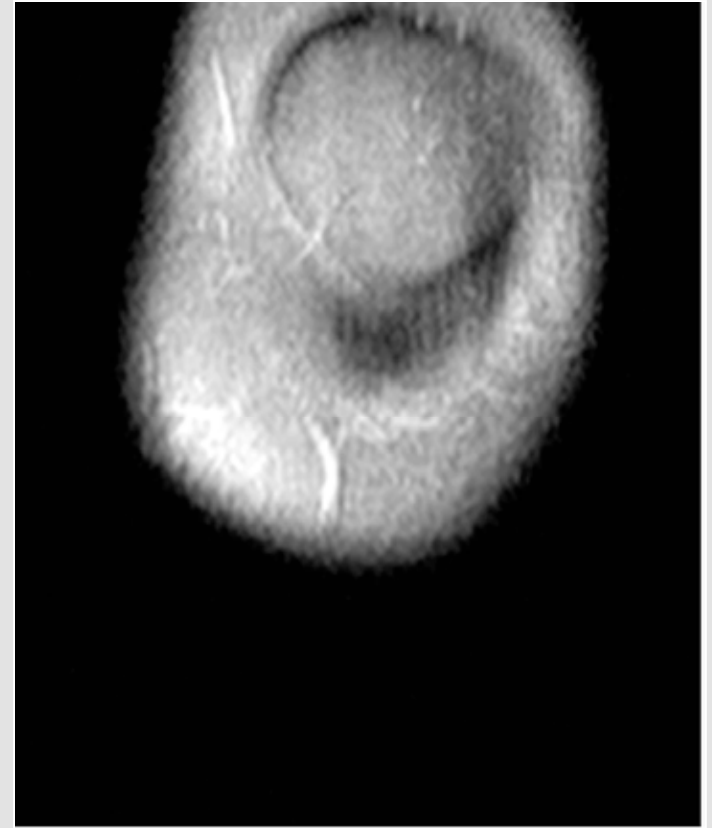

Sch., H., 42y, w, MRT: sag PD FS, ax T2 TSE



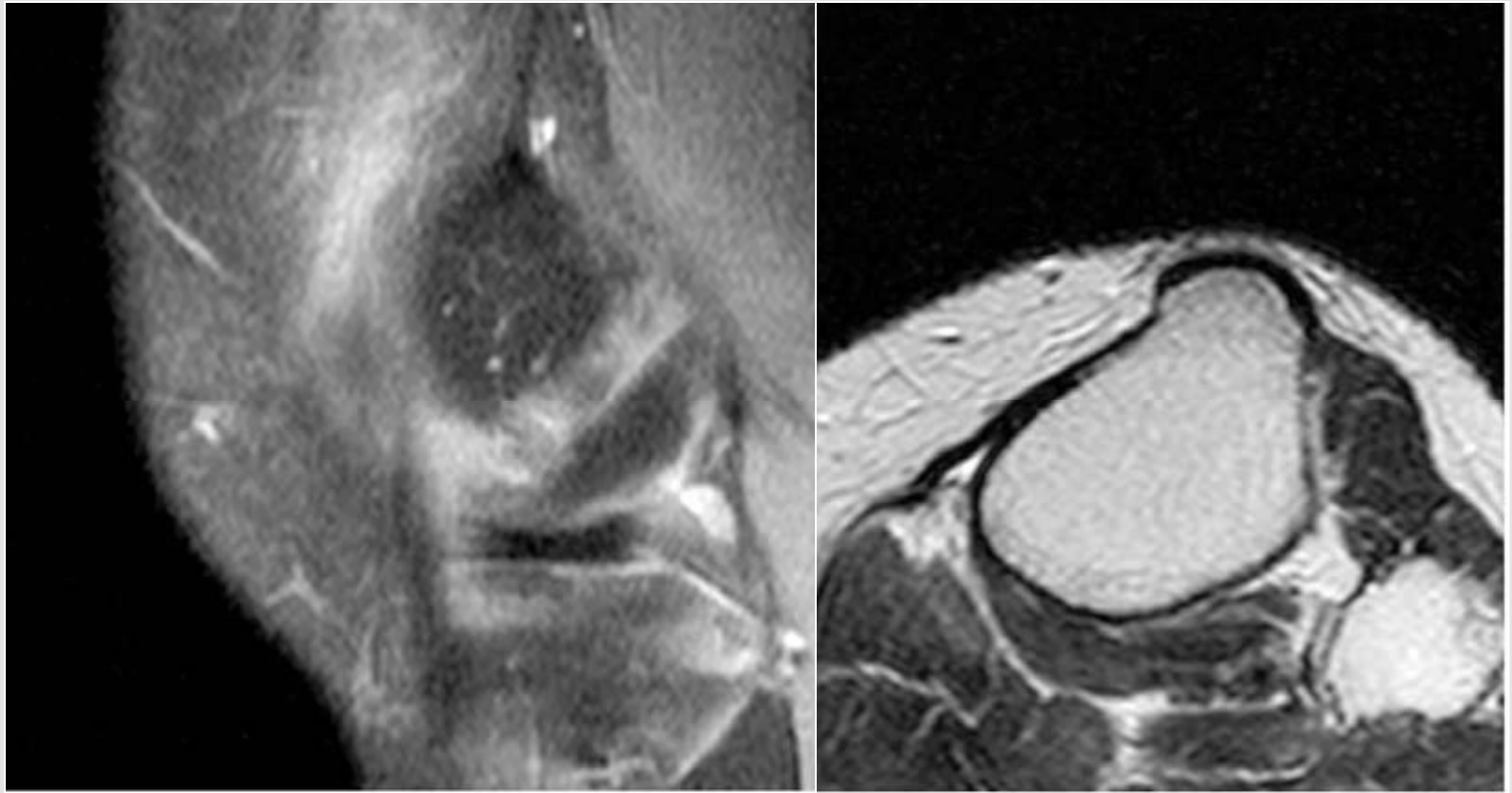

Sch., H., 42y, w, Arthroskopie



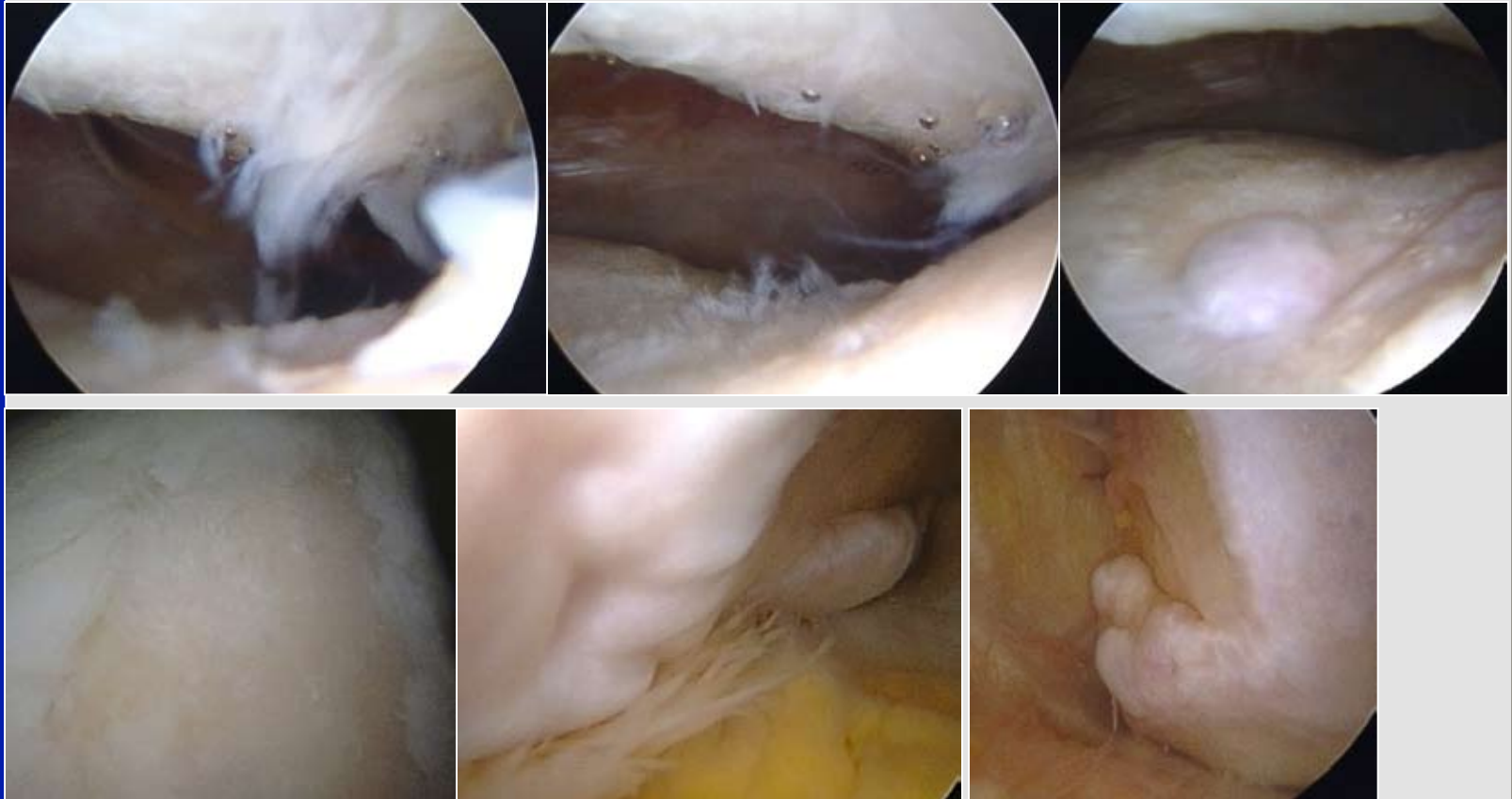

Sch., H., 42y, w, Arthroskopie



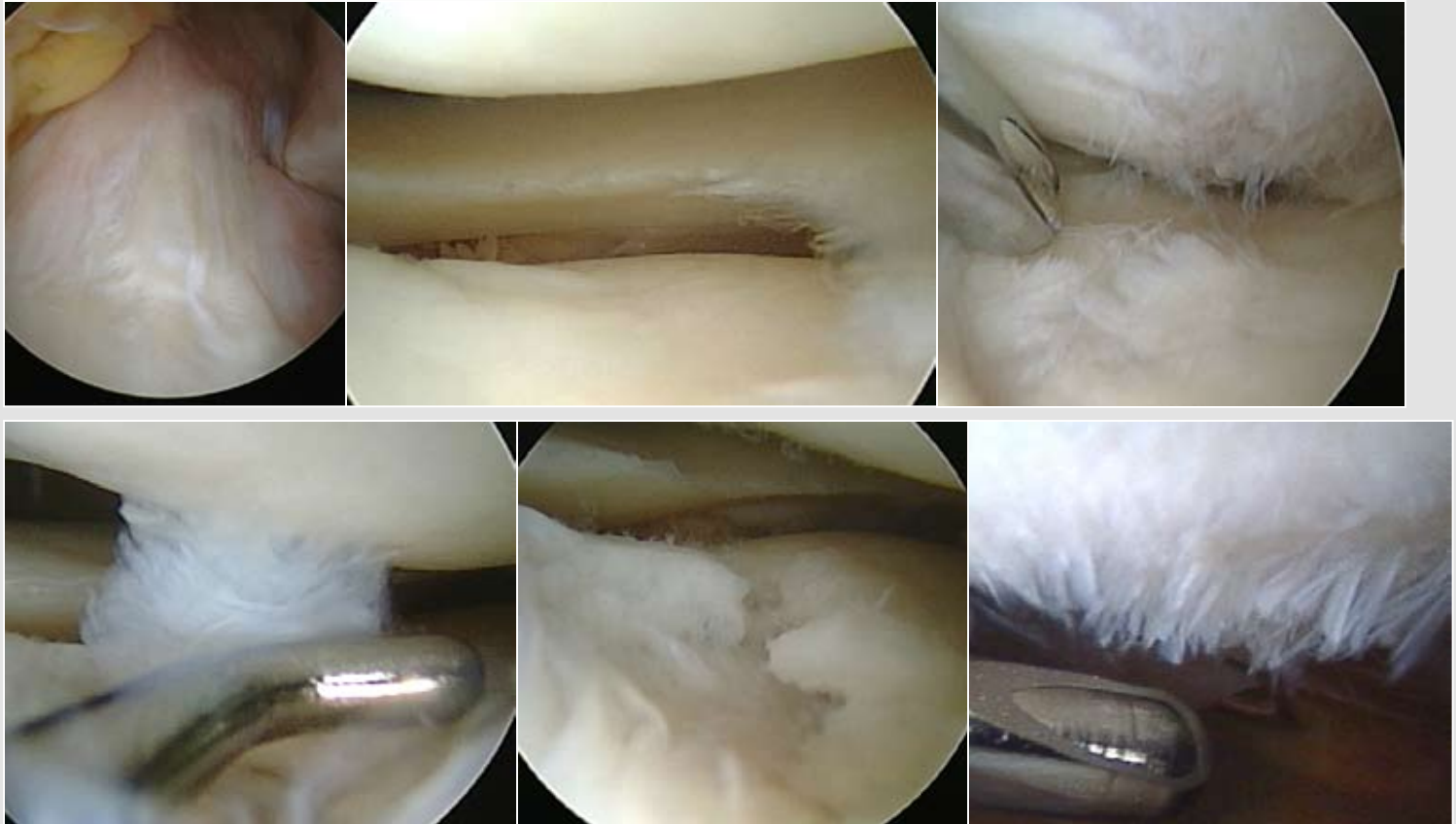

Sch., H., 42y, w, Arthroskopie



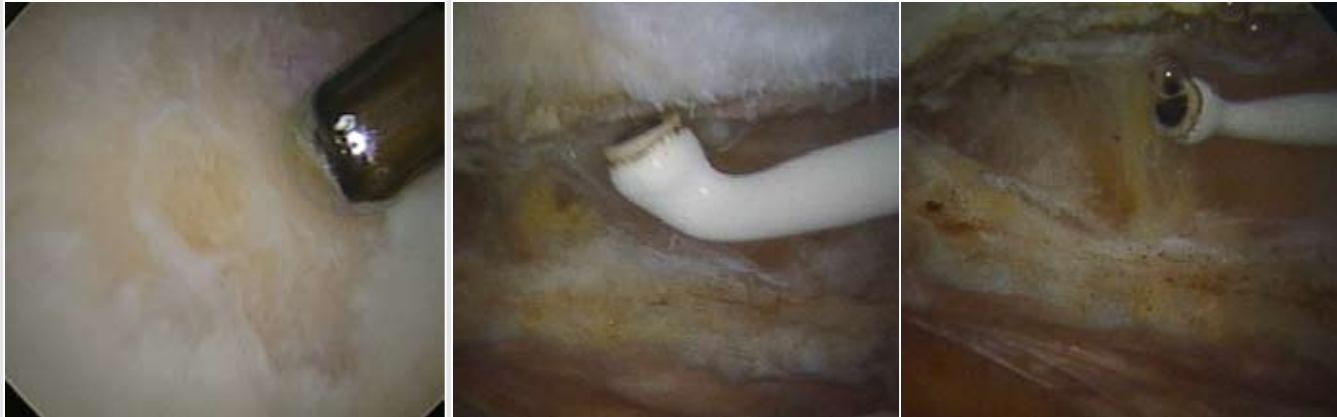

Sch., H., 42y, w, Osteophyt



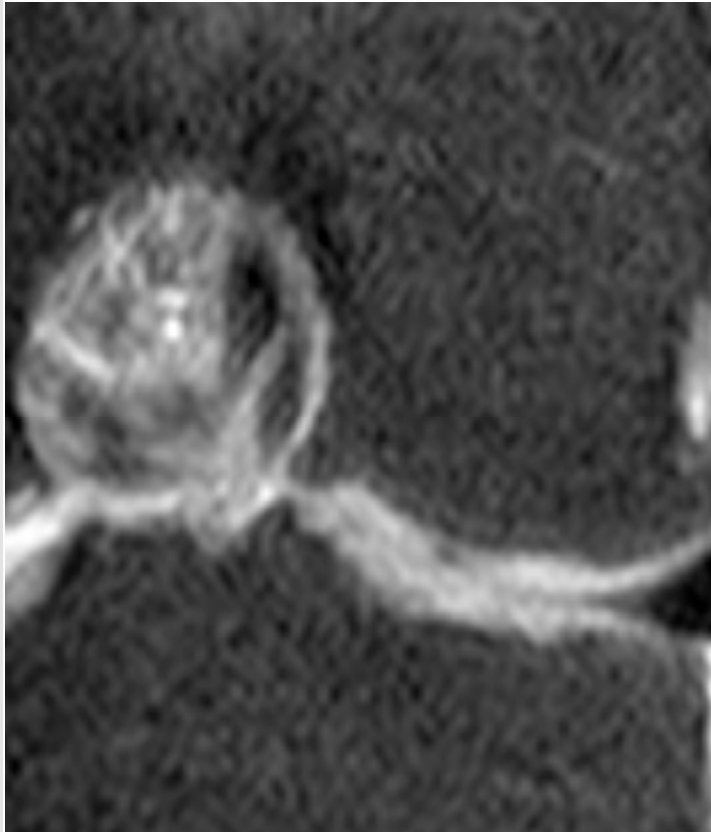

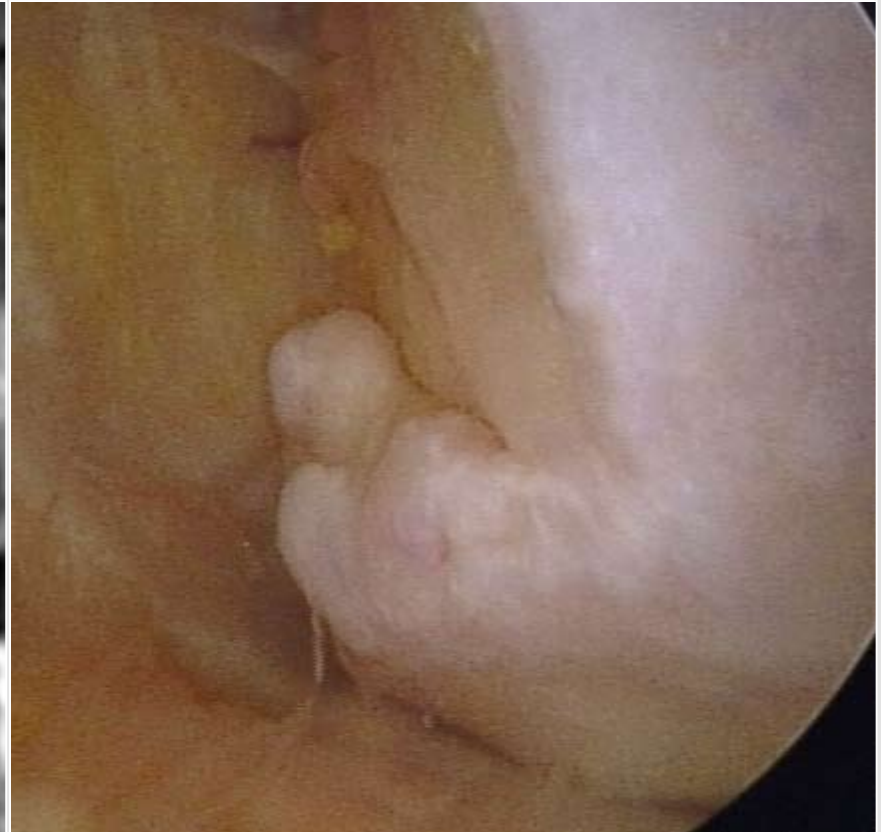

Sch., H., 42y, w, Arthroskopie



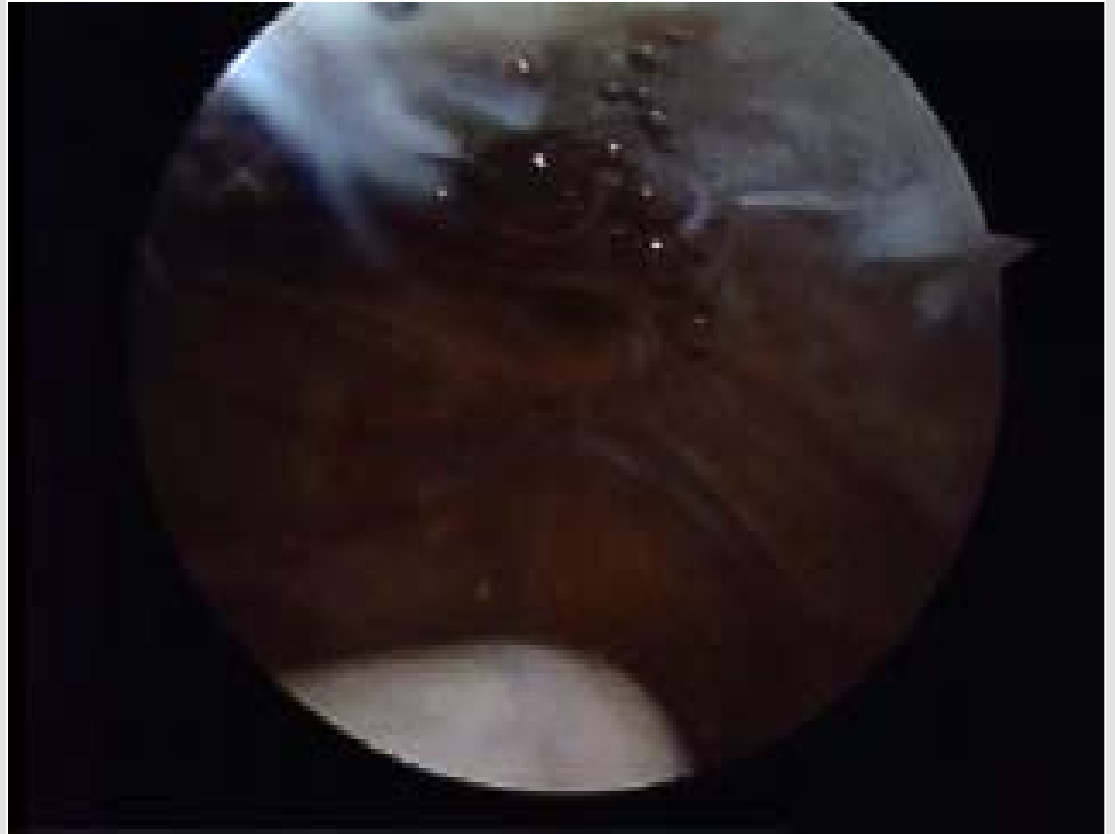

Sch., H., 42y, w, Arthroskopie



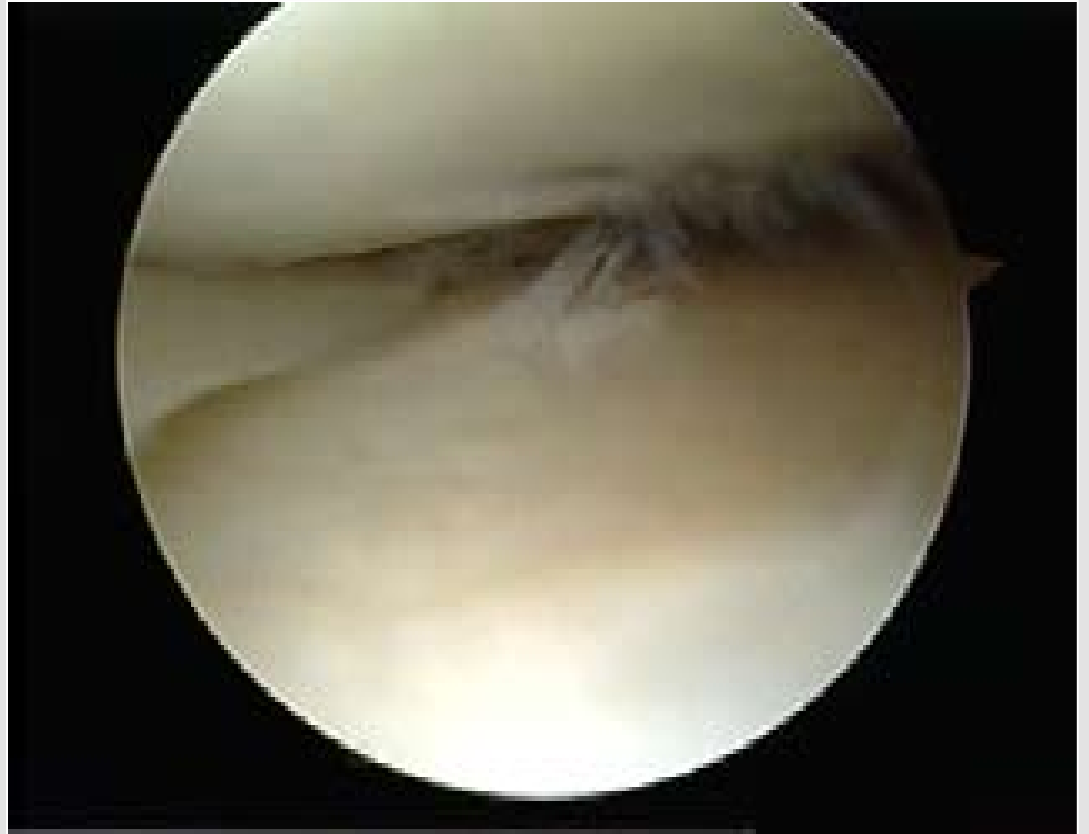

Sch., H., 42y, w, Arthroskopie



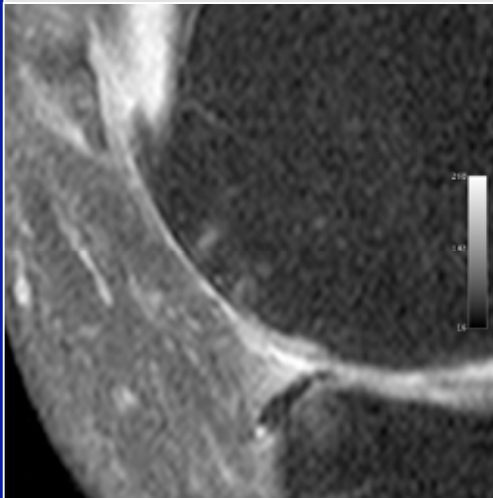

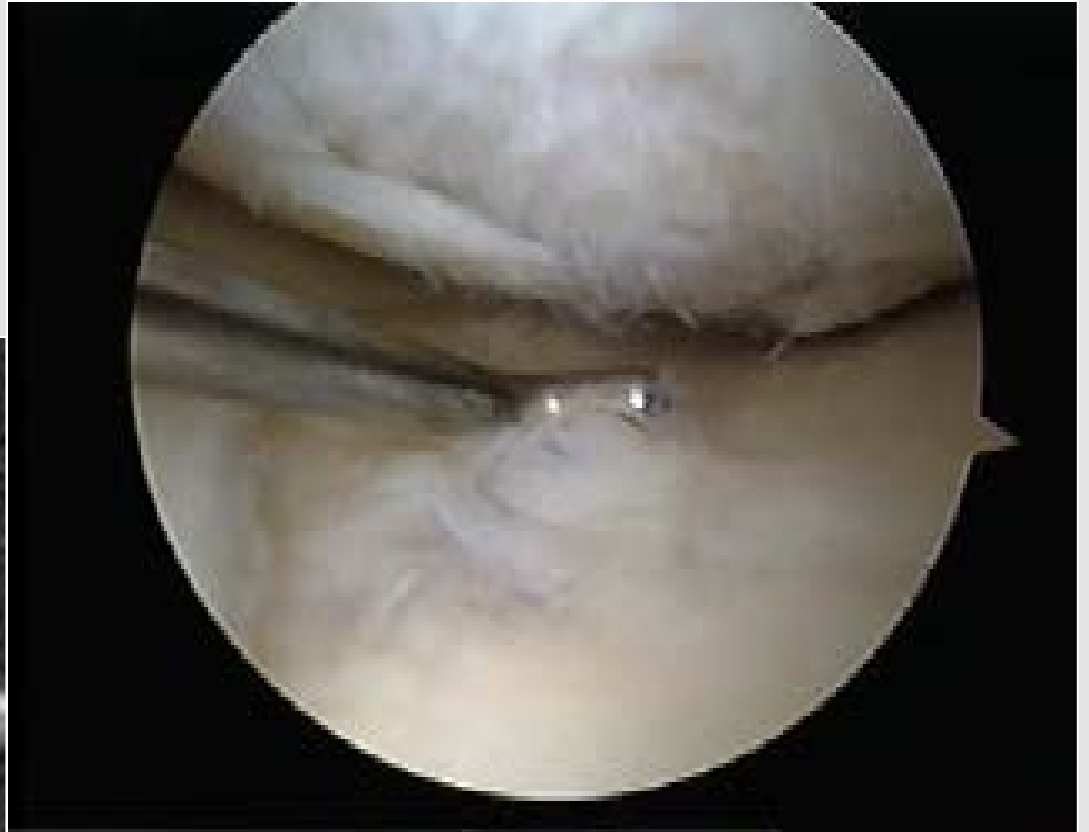

Sch., H., 42y, w, Arthroskopie



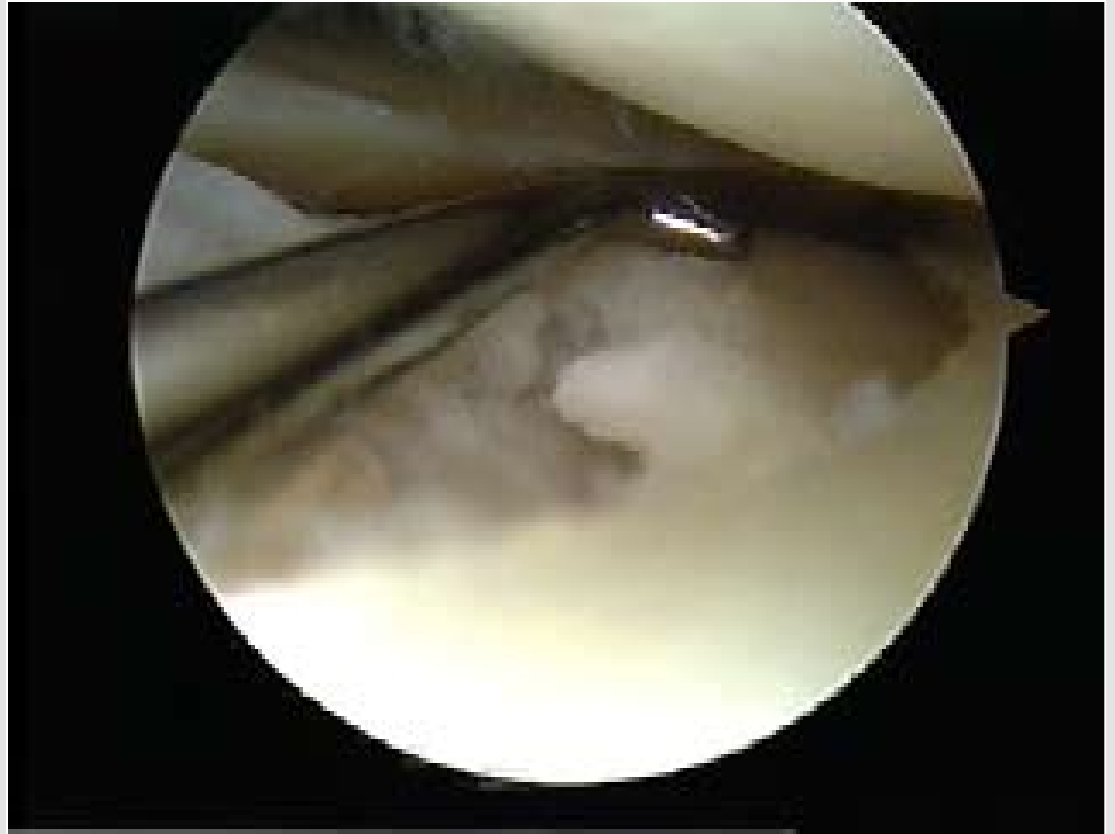

Sch., H., 42y, w, Arthroskopie



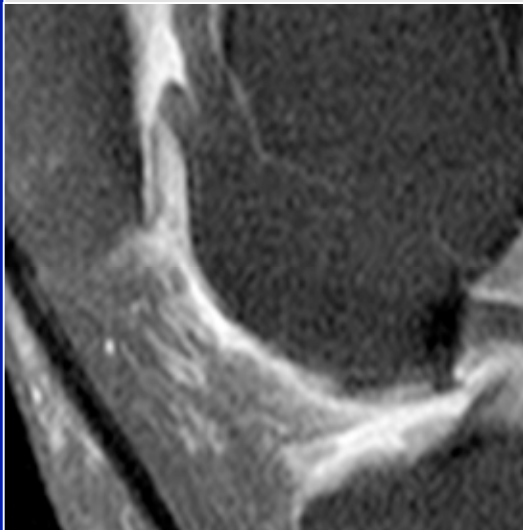

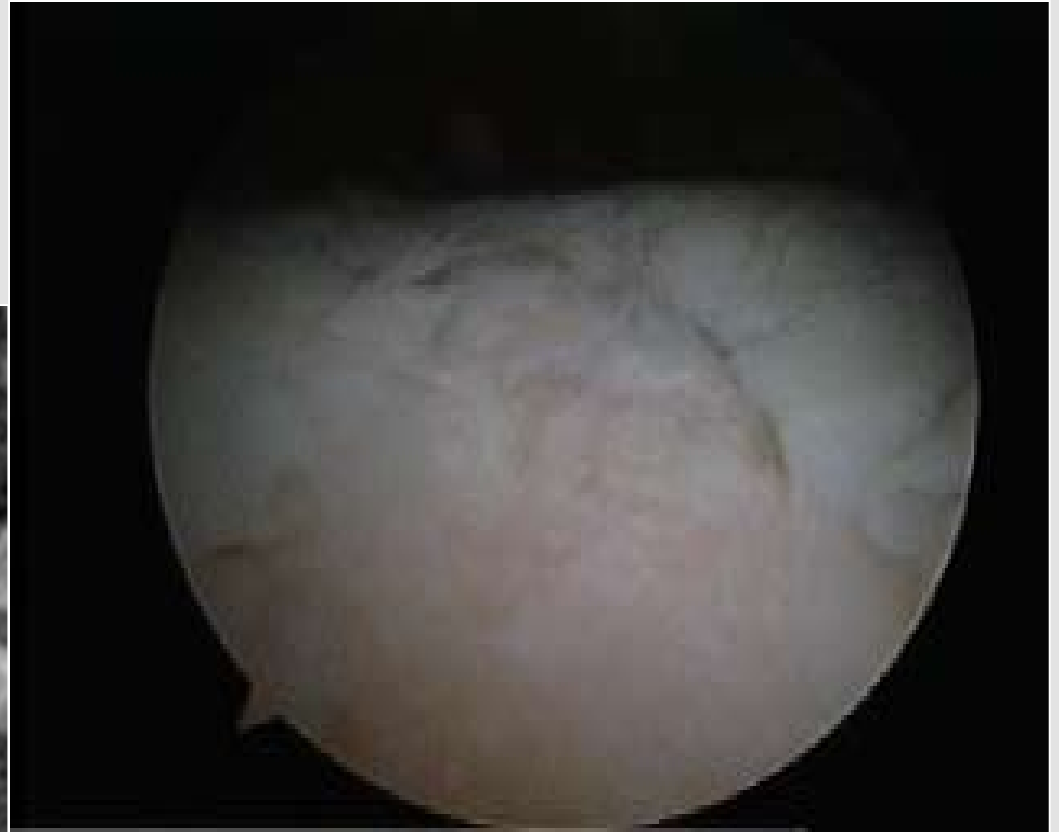

Sch., H., 42y, w, Arthroskopie

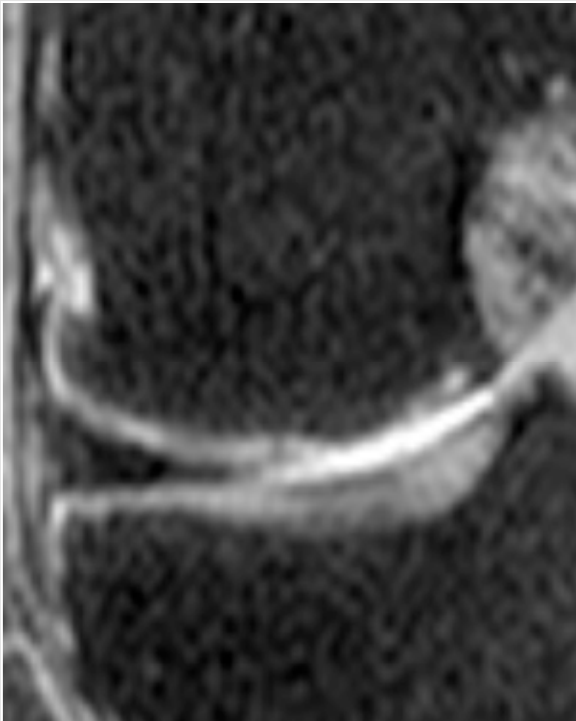

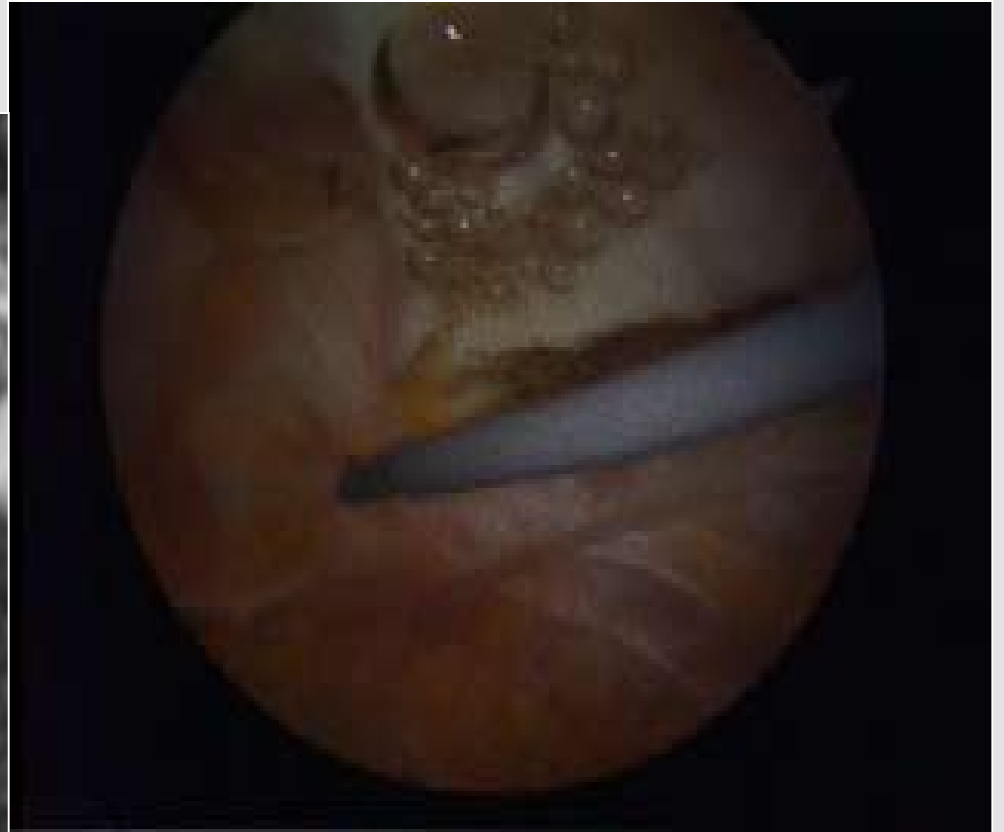

Sch., H., 42y, w, Arthroskopie

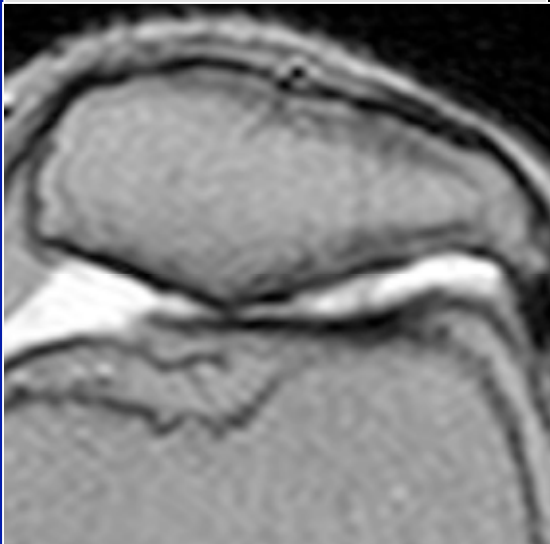

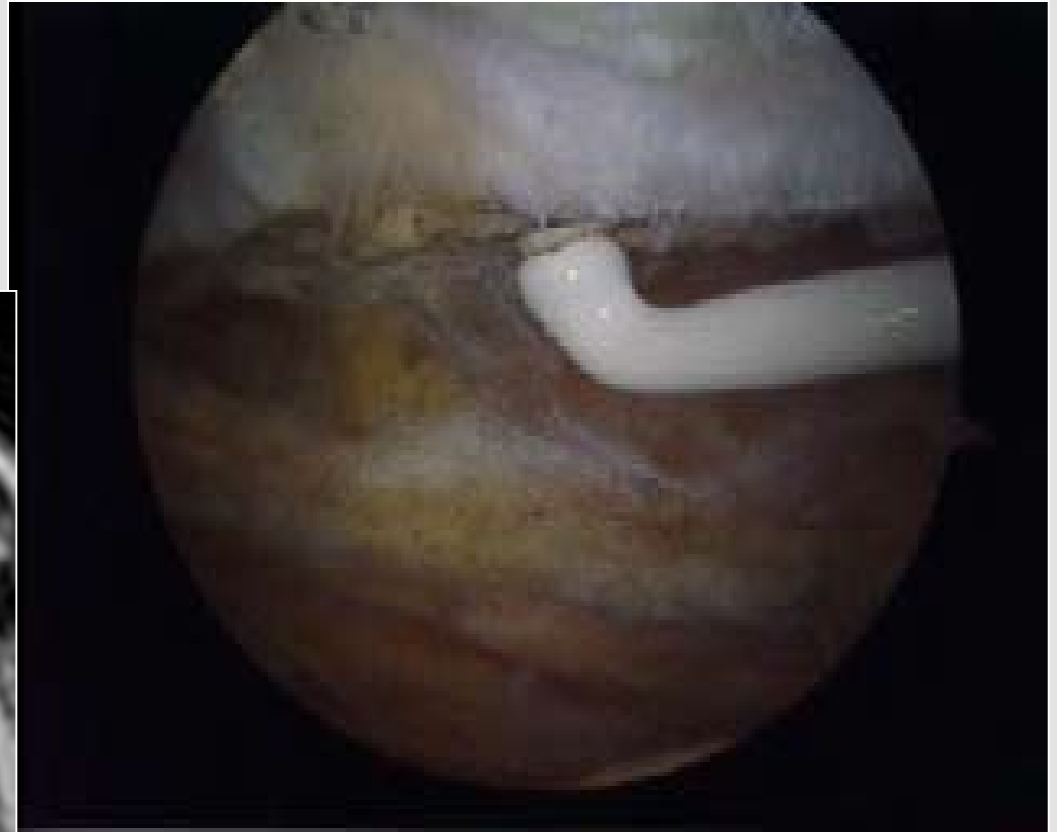

H., J., 27y, w

- W, 27y
- Z.n. VKB Plastik vor 1 J.
- Streckdefizit 15°
- Rechtes Knie
- MRT vom 28.11.2006
- OP vom 18.01.2007



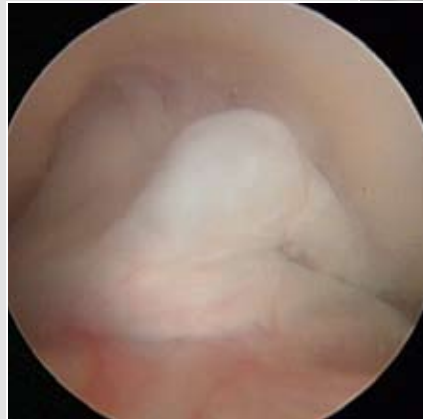

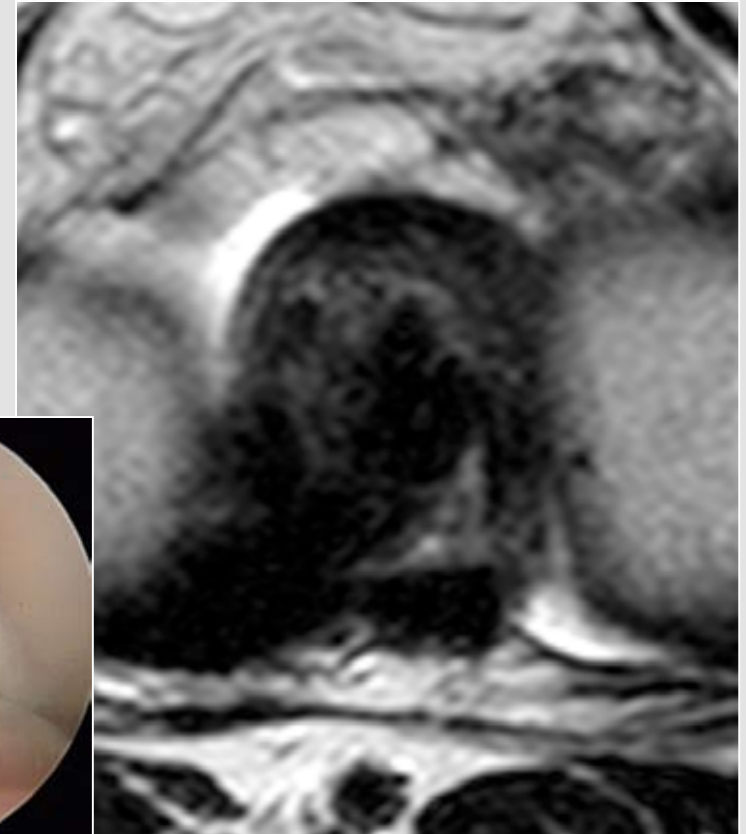

H., J. 27y, w, MRT: sag T1 TSE, cor PD FS



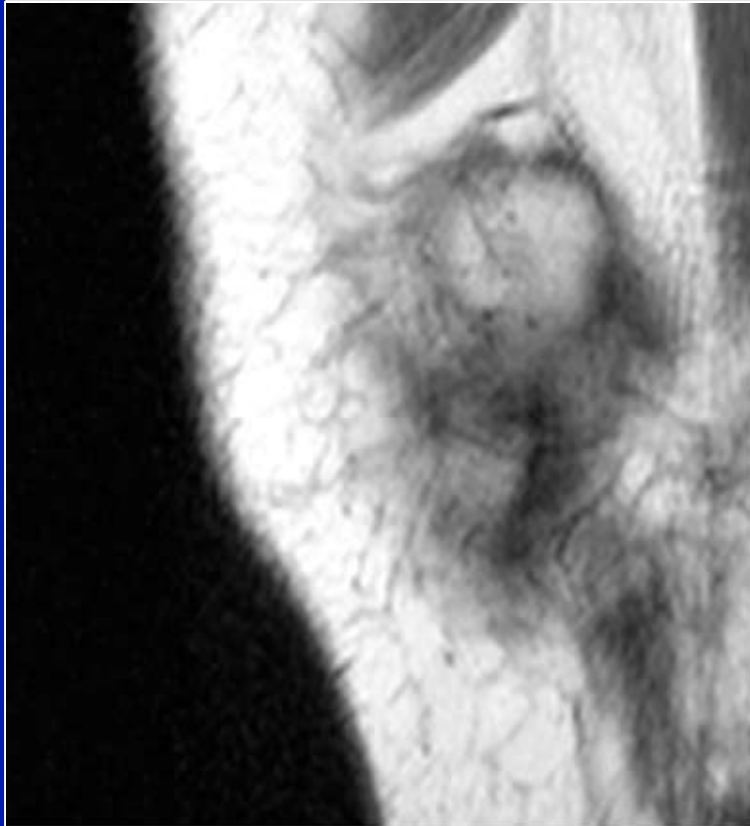

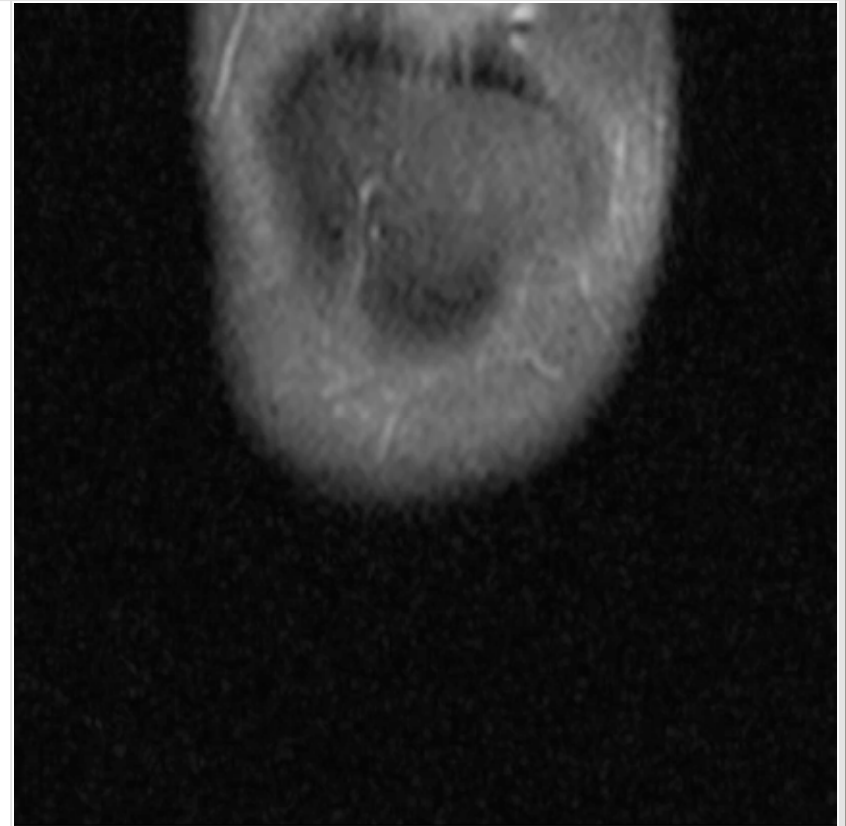

H., J. 27y, w, MRT: ax. WATS



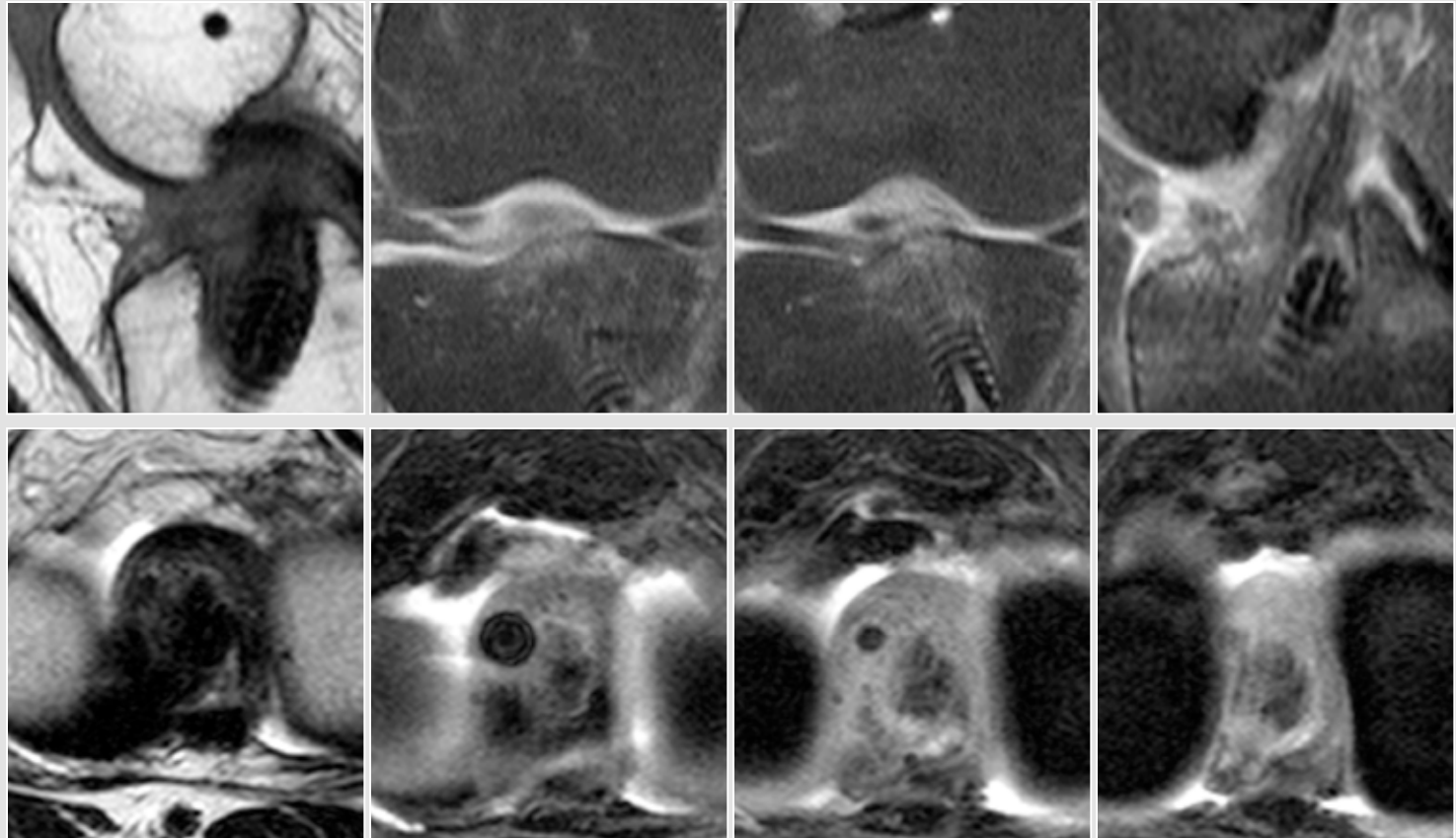

H., J. 27y, w, ax. 3D WATS Dünnschicht



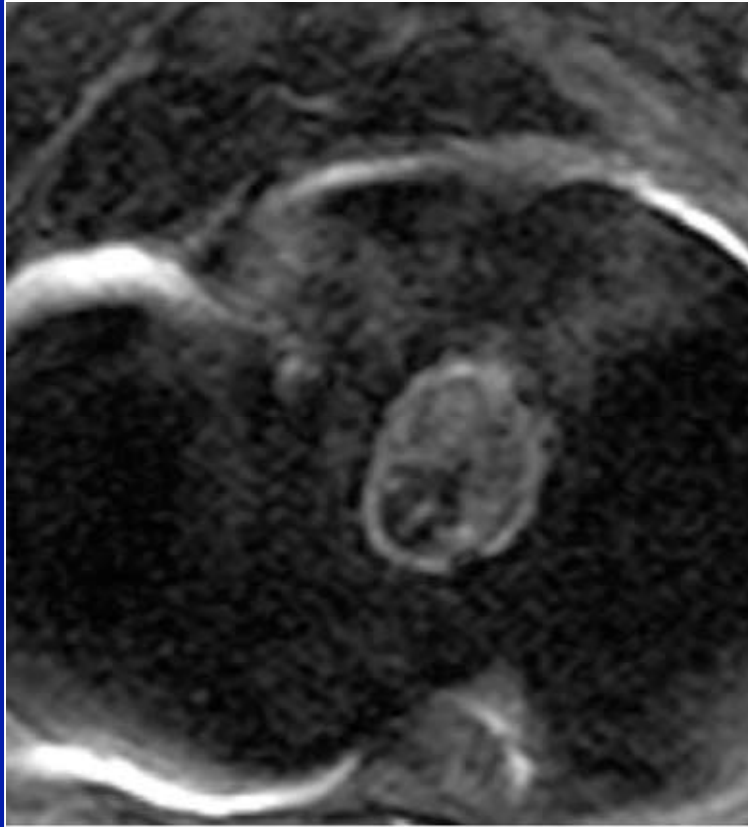

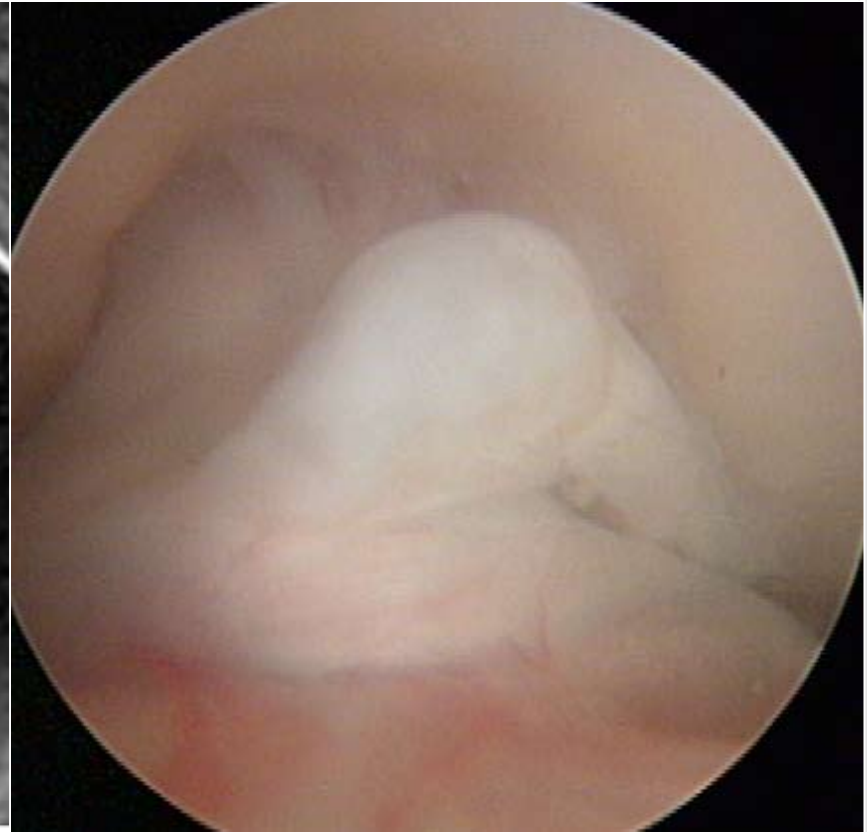

H., J. 27y, w, Arthroskopie



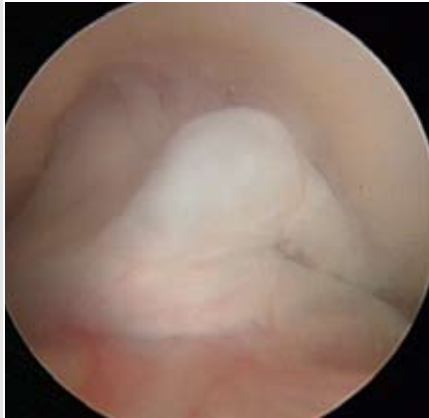

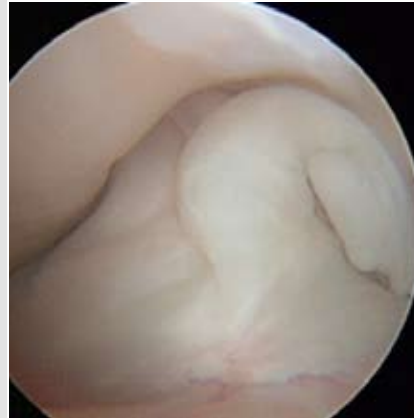

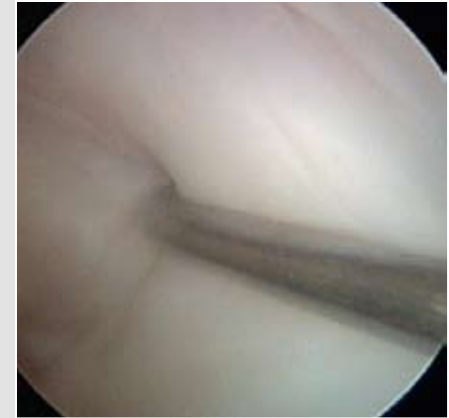

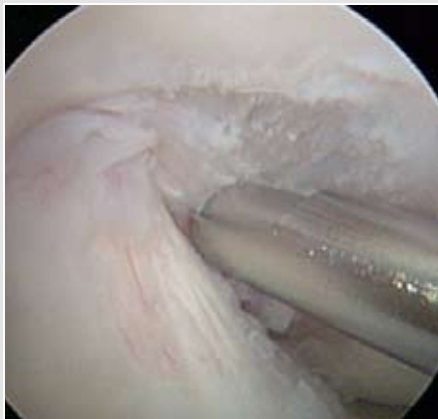

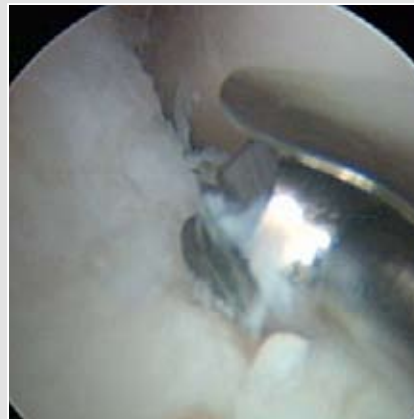

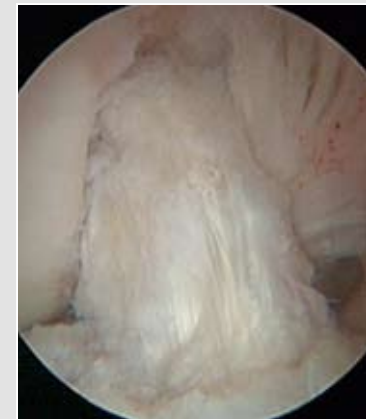

H., J. 27y, w, Arthroskopie



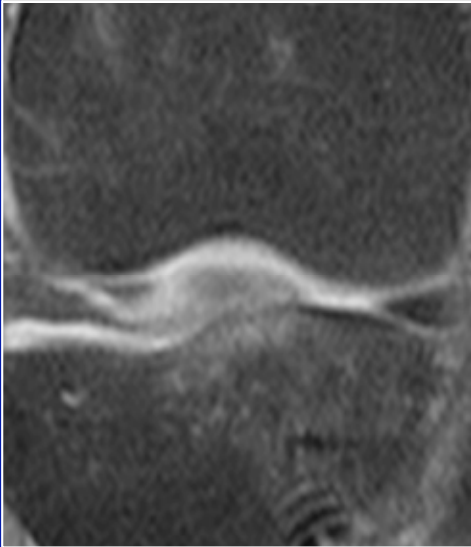

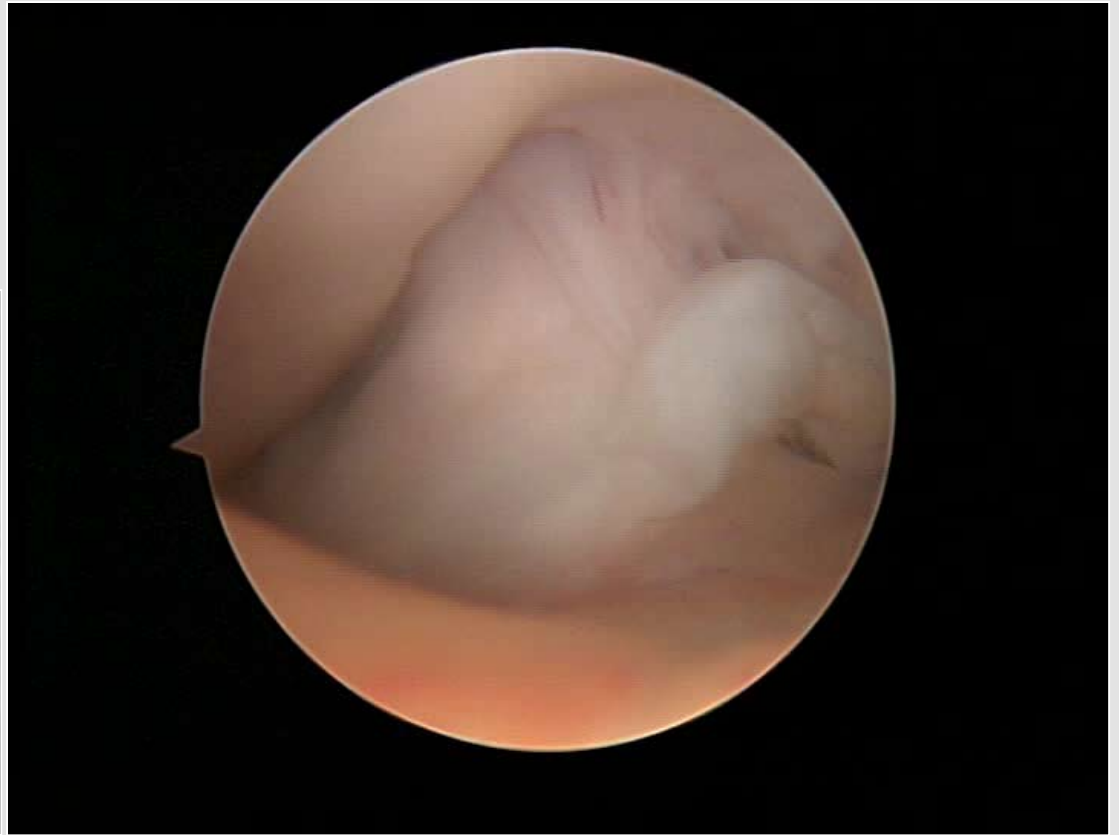

H., J. 27y, w, Arthroskopie

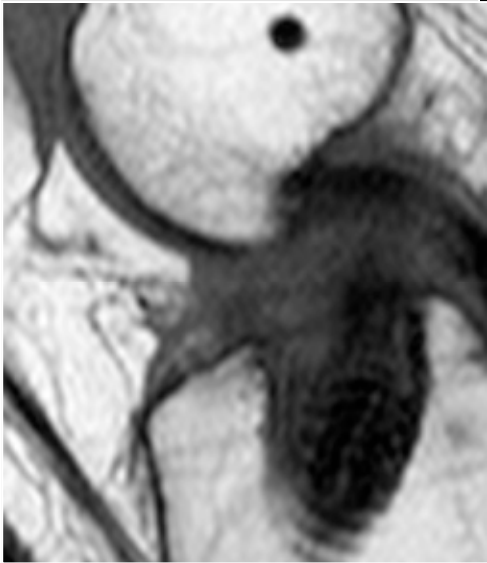

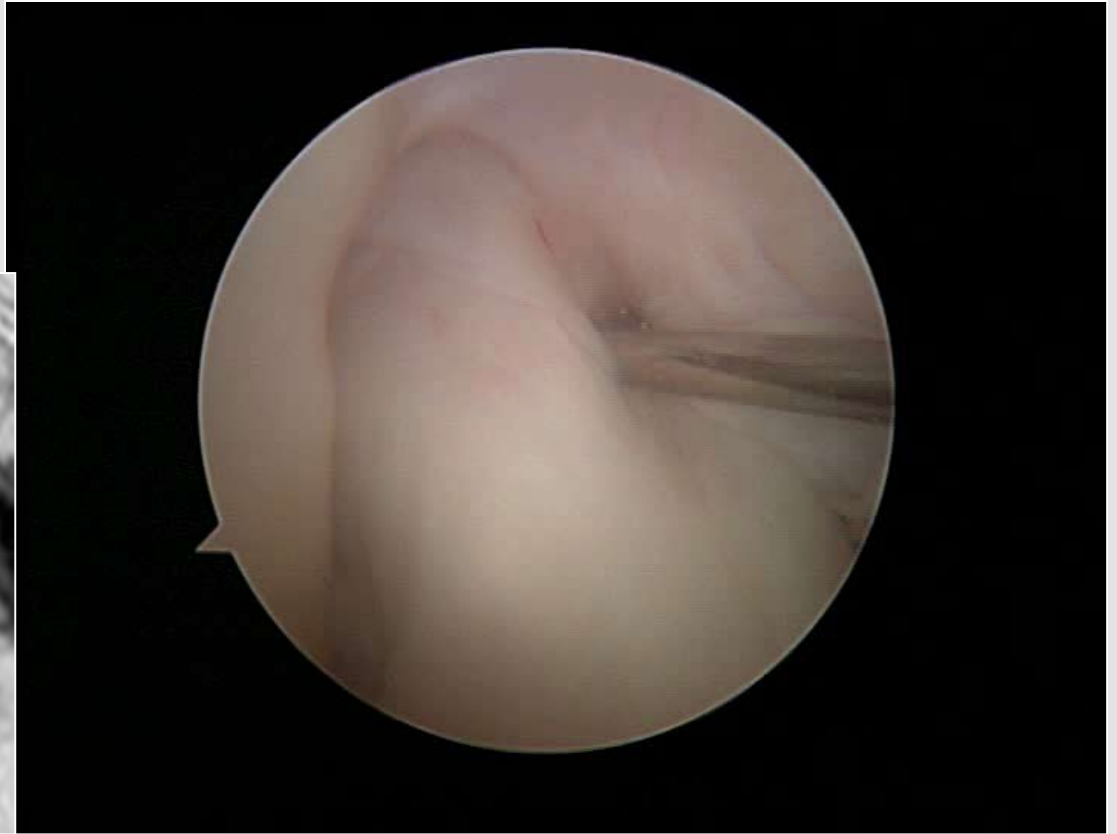

H., J. 27y, w, Arthroskopie

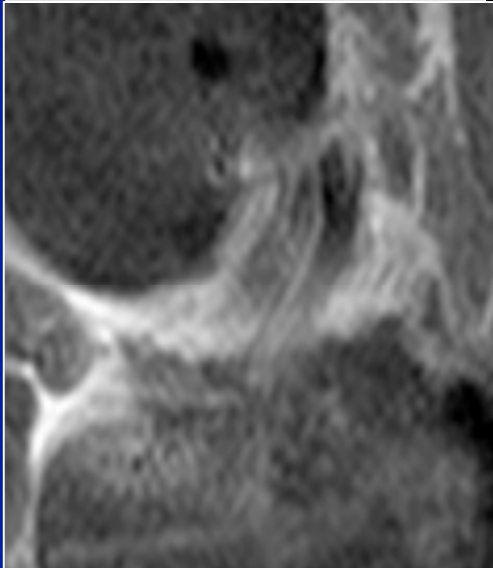

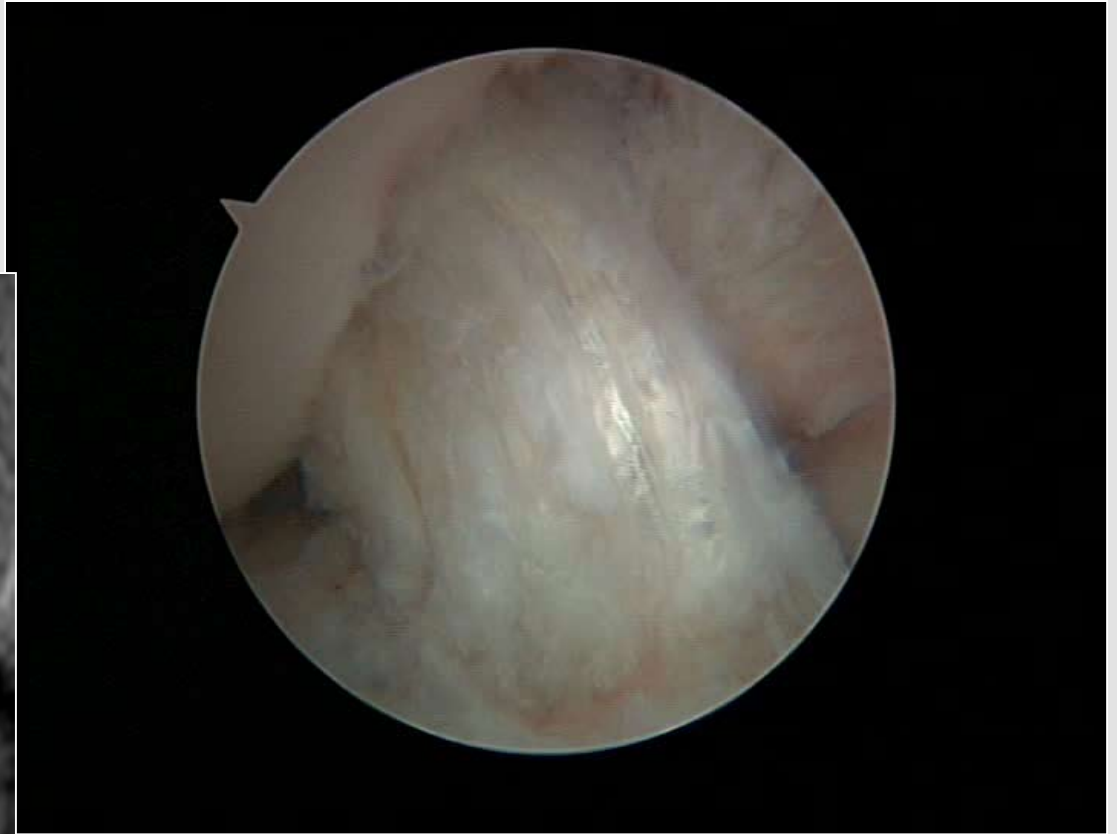

F., Th., 53y, m

- M, 53y
- Rechtes Knie
- Rechtsbetonte
Varusgonarthrose
- MRT vom 17.05.2006
- OP vom 15.01.2007



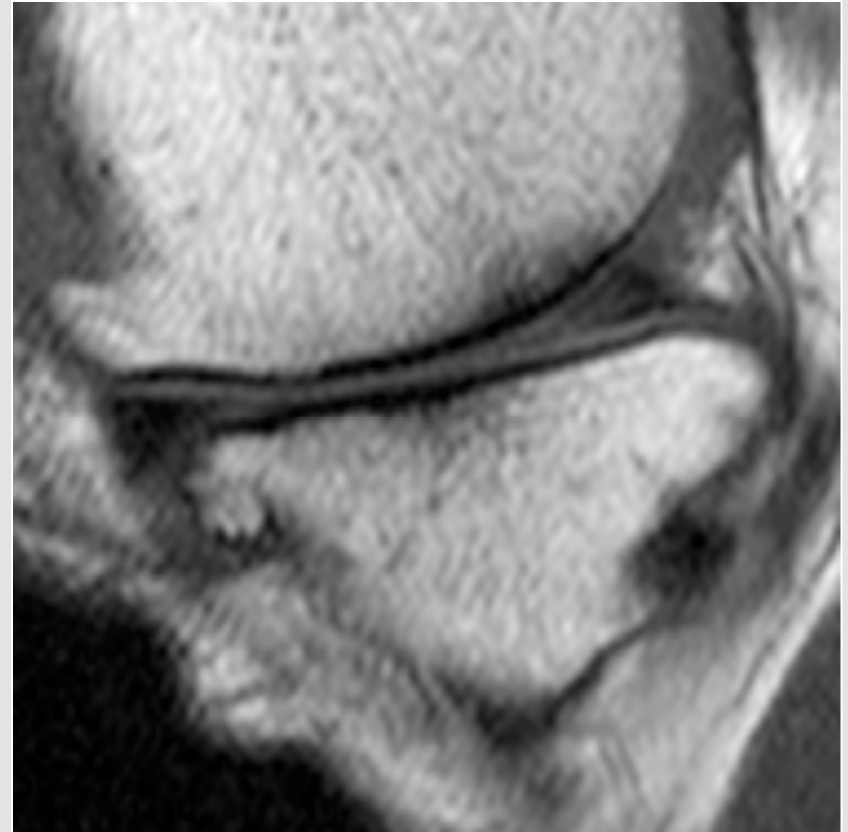

F., Th., 53y, m, MRT: sag T1 TSE, cor PD FS



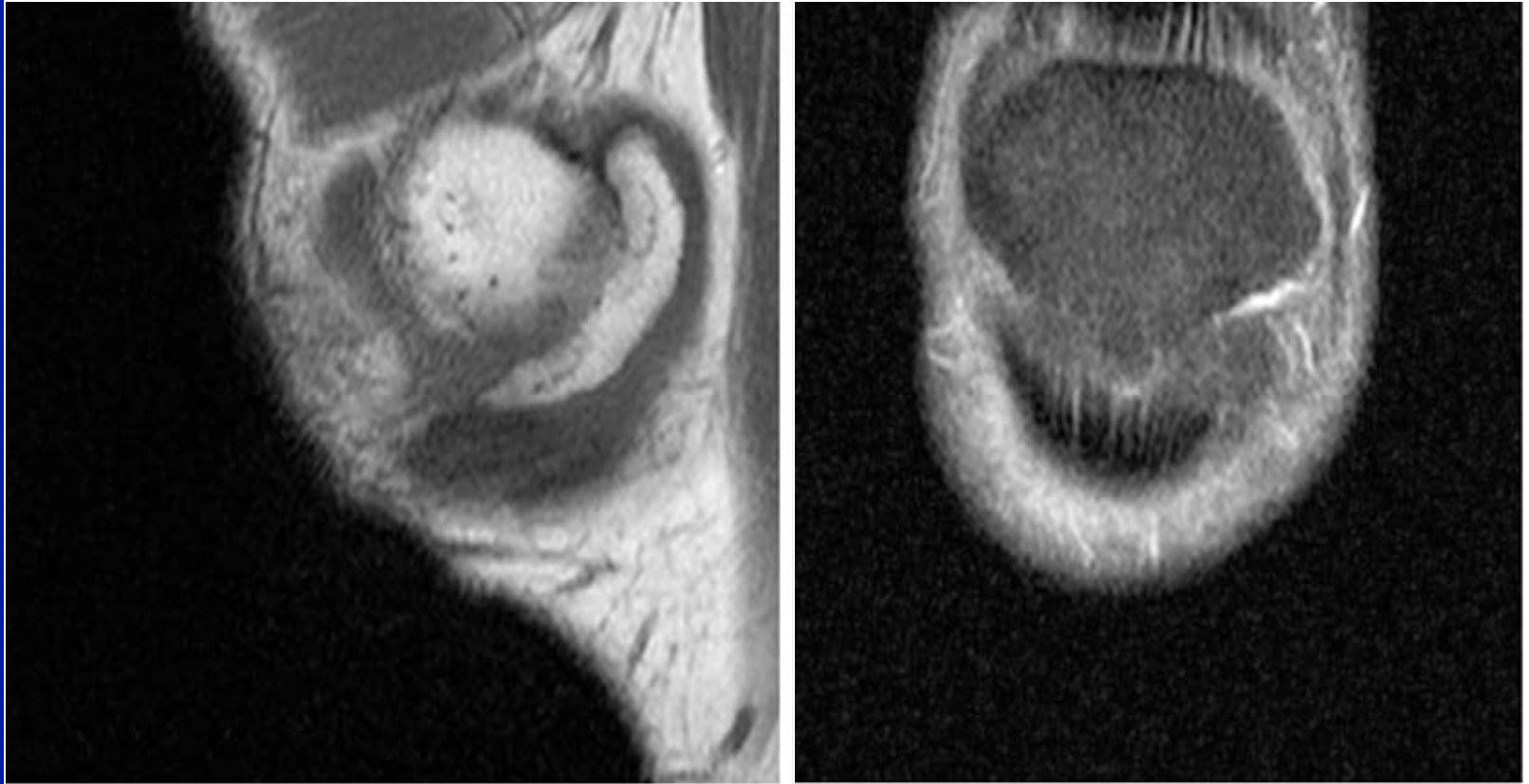

F., Th., 53y, m, sag PD FS, ax 3D WATS



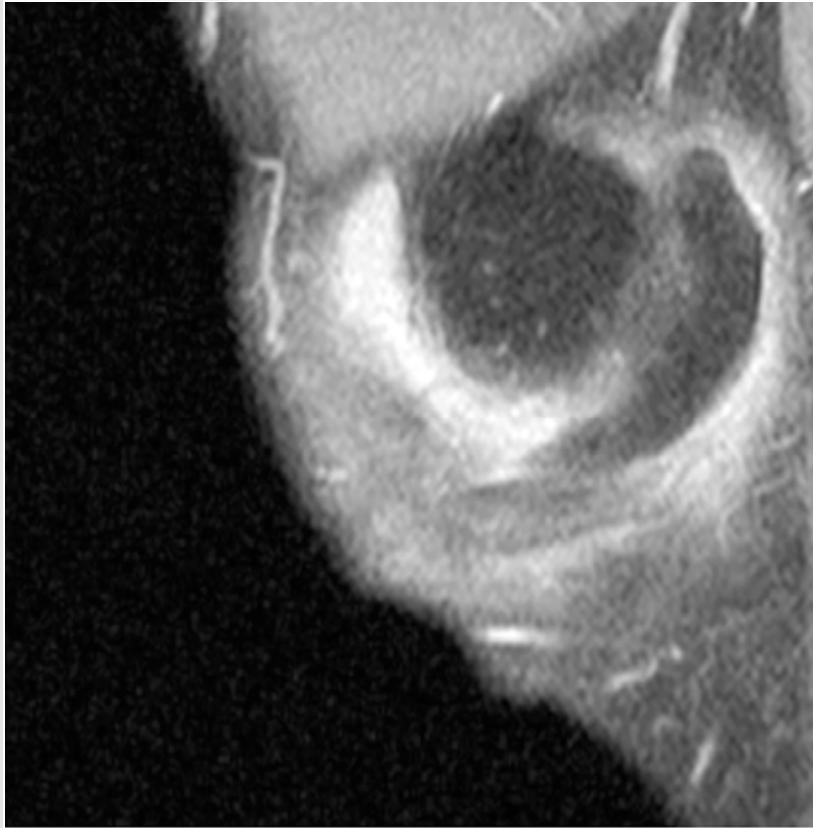

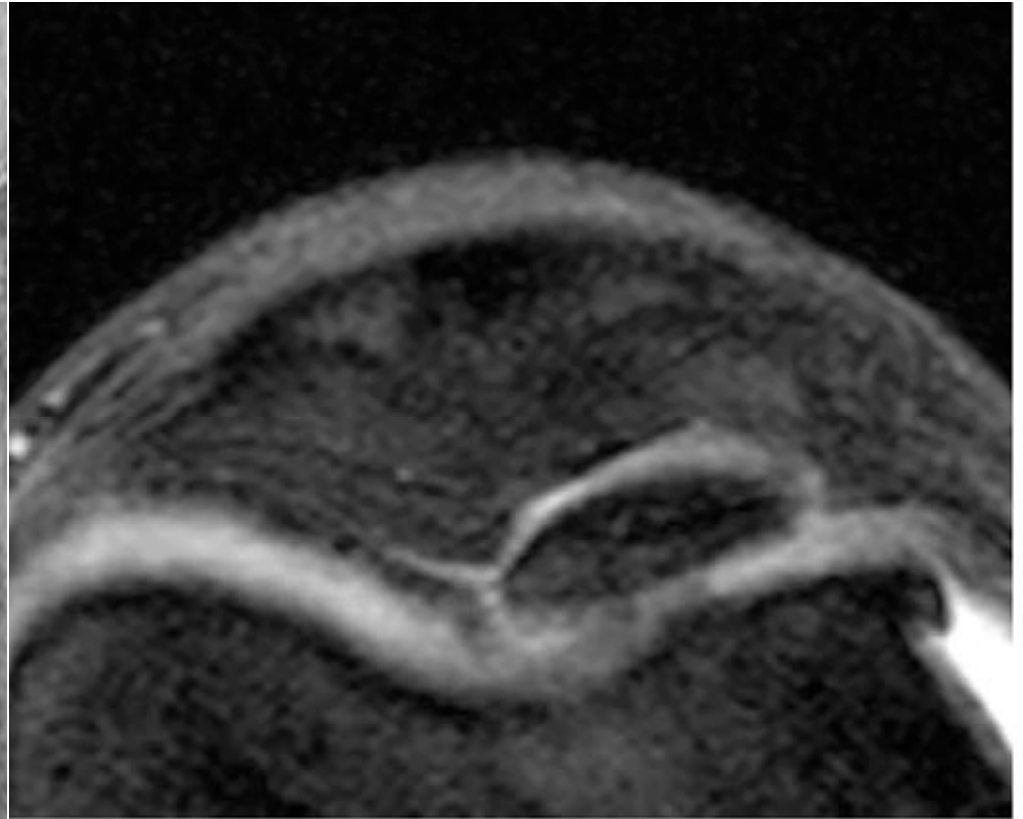

F., Th., 53y, m, Arthroskopie



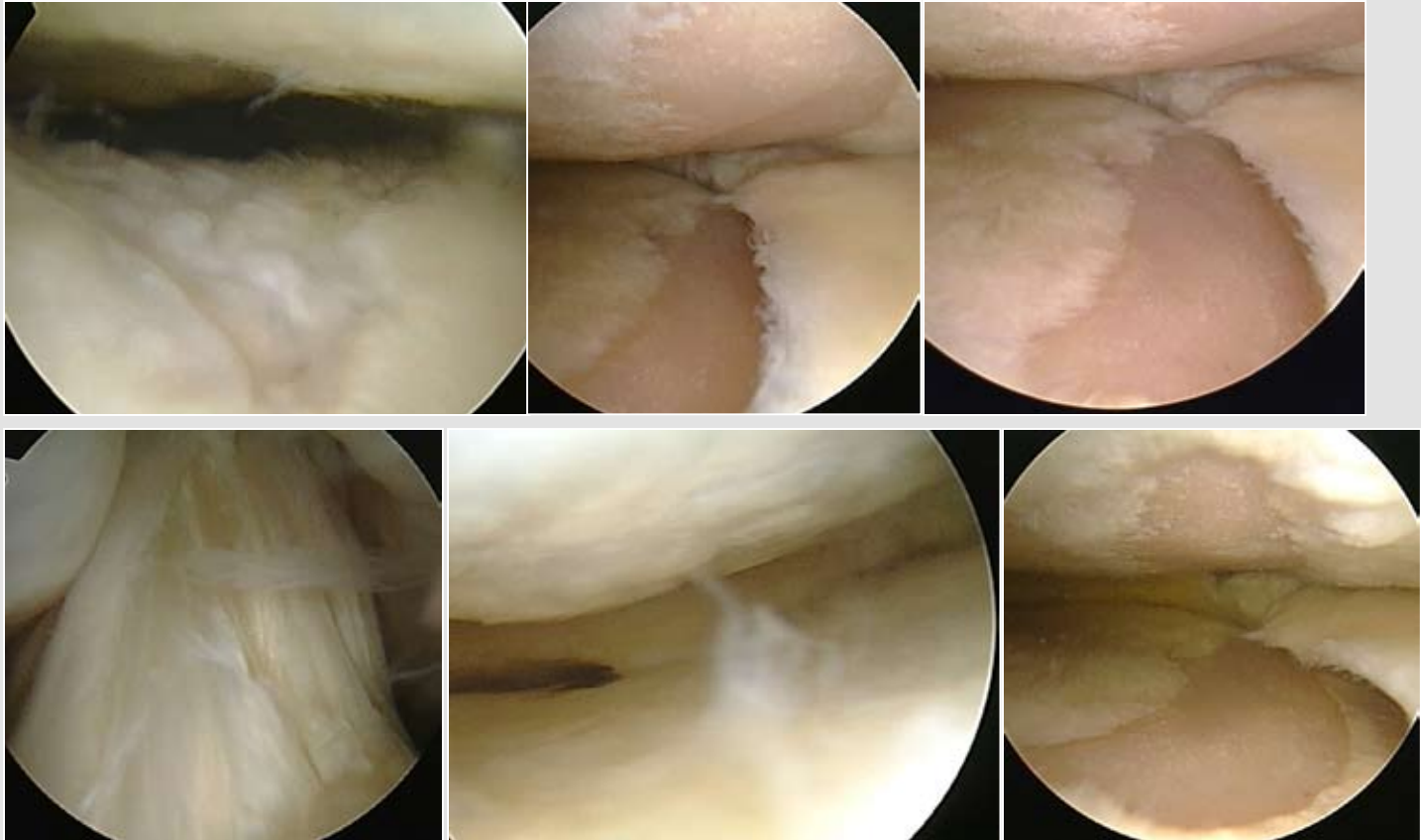

F., Th., 53y, m, Arthroskopie



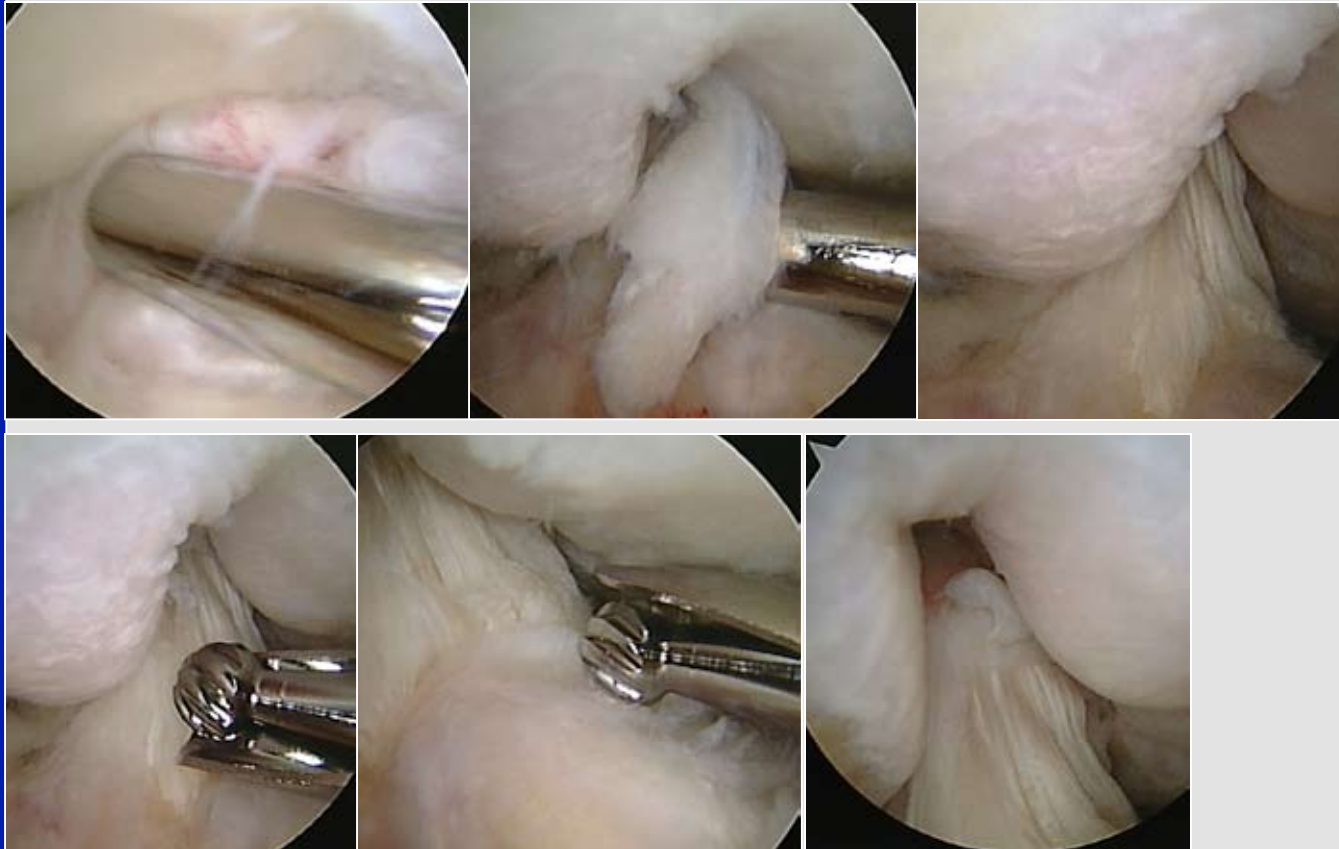

F., Th., 53y, m



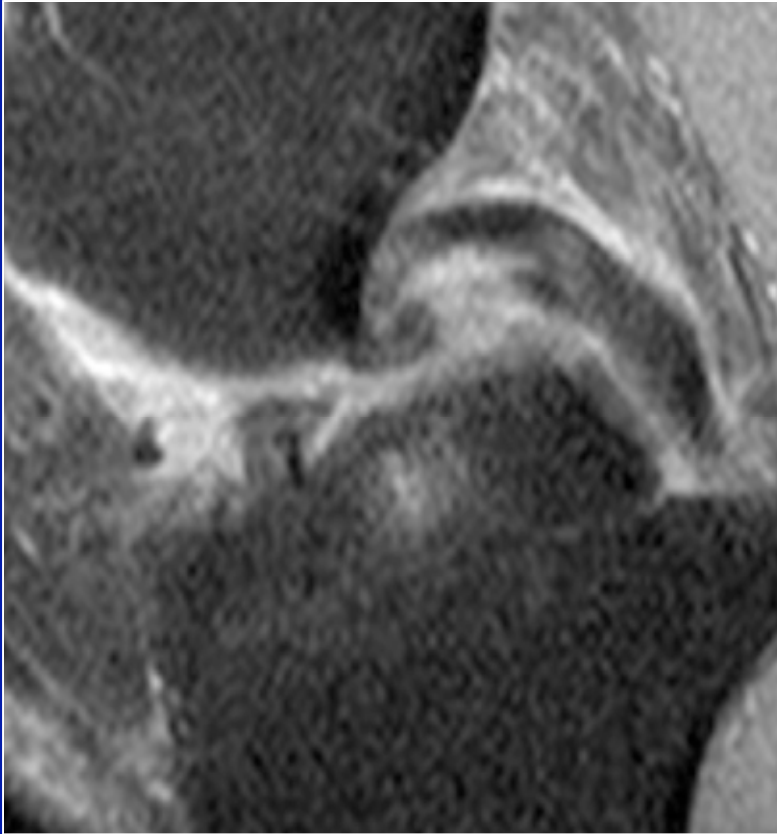

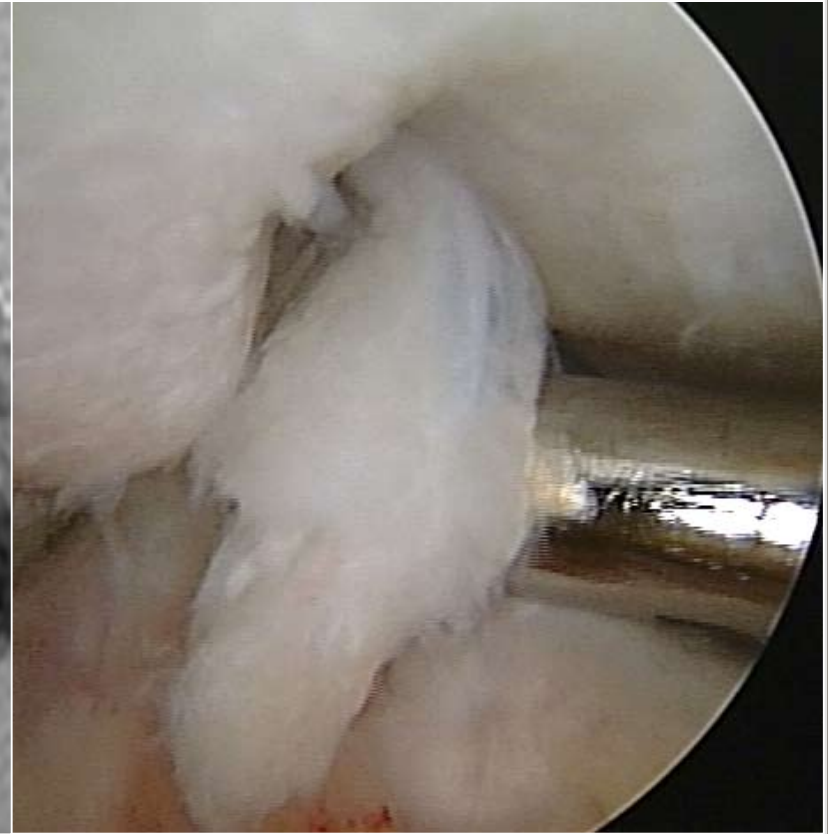

F., Th., 53y, m, Arthroskopie



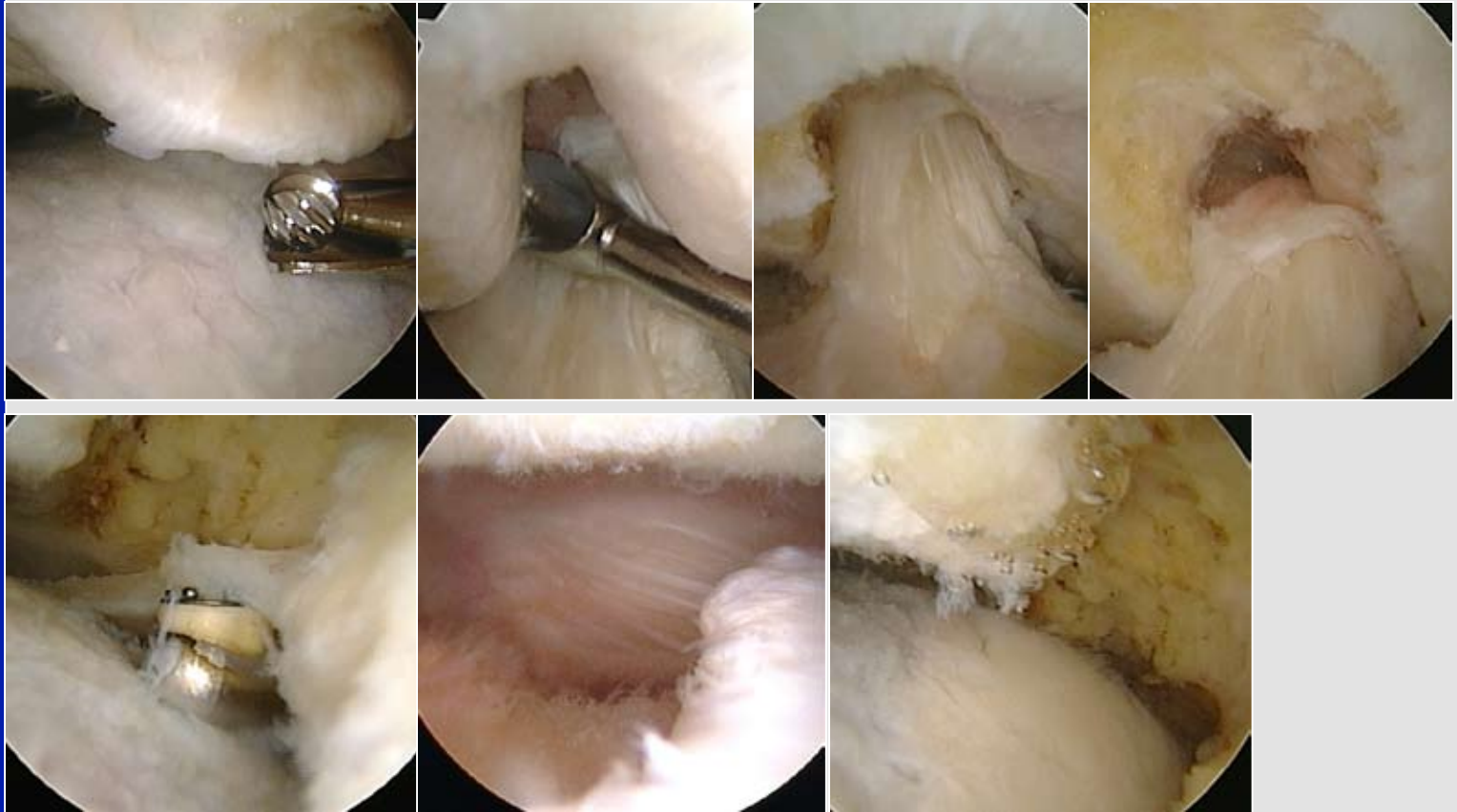

F., Th., 53y, m, med. Kompartiment



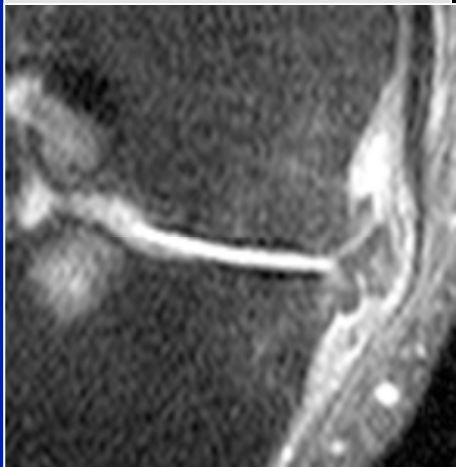

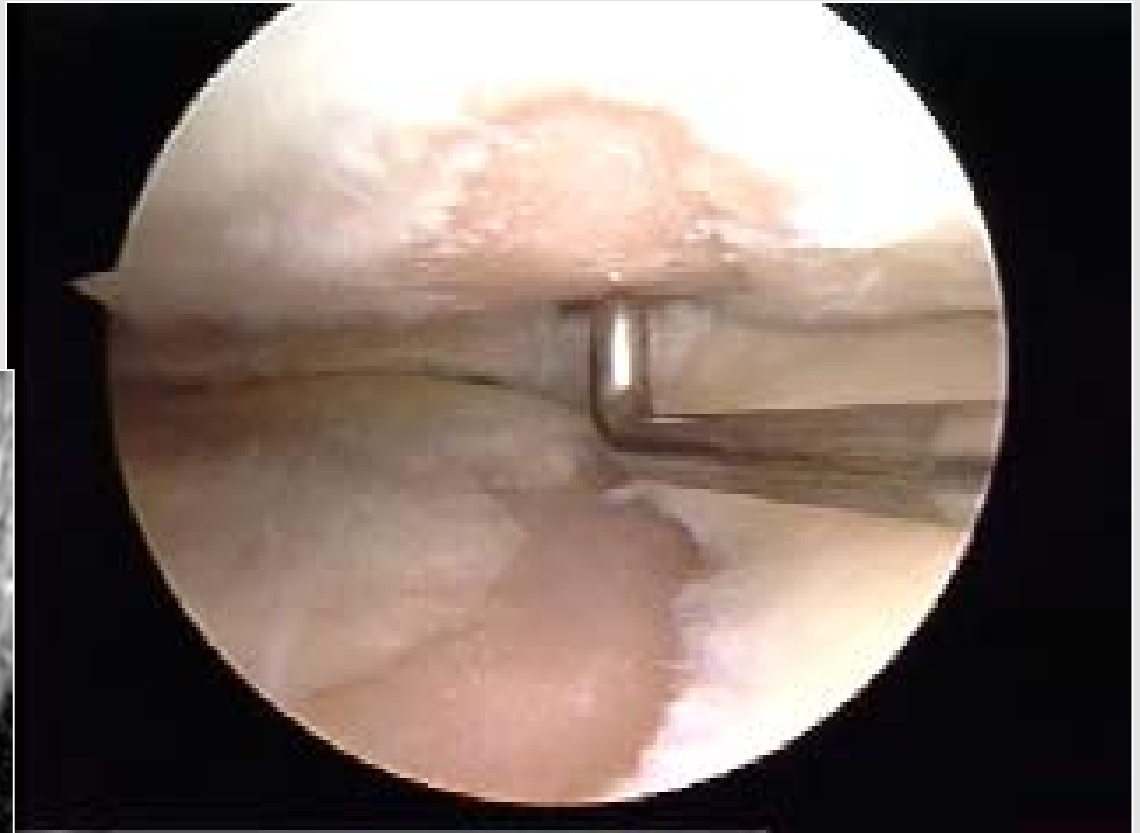

F., Th., 53y, m, Meniskusglättung



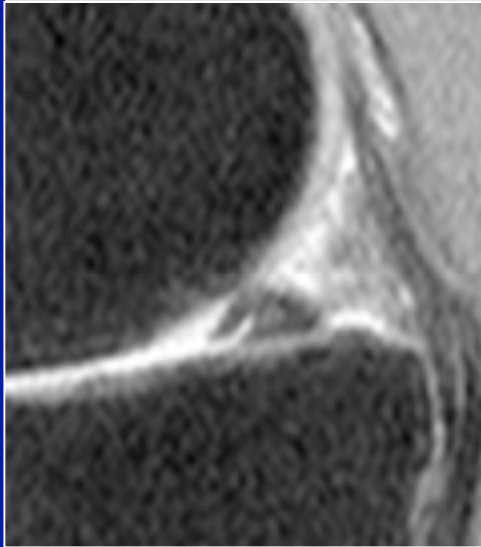

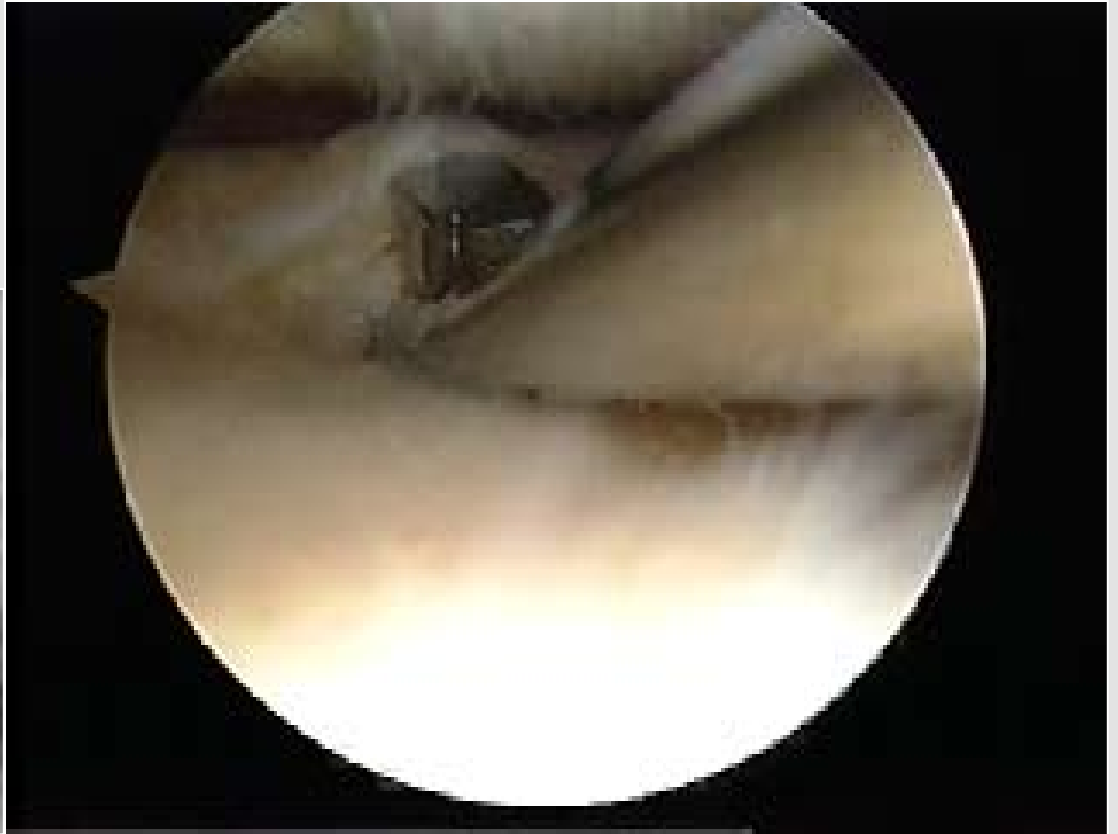

F., Th., 53y, m, interkondyläre Chondroplastik



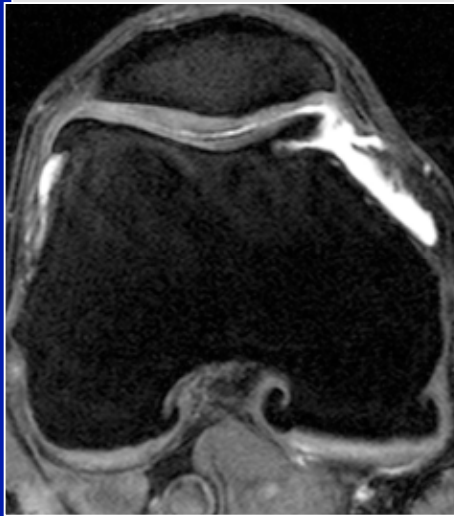

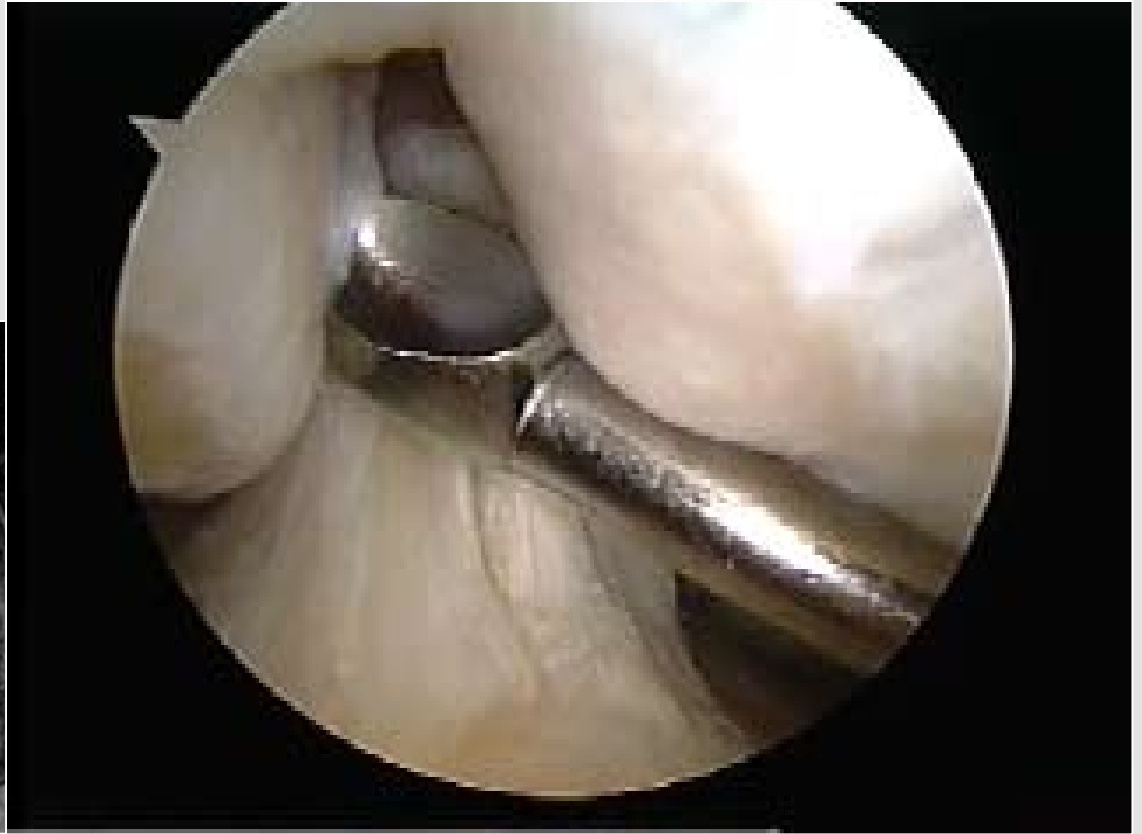

F., Th., 53y, m, retropatellar?



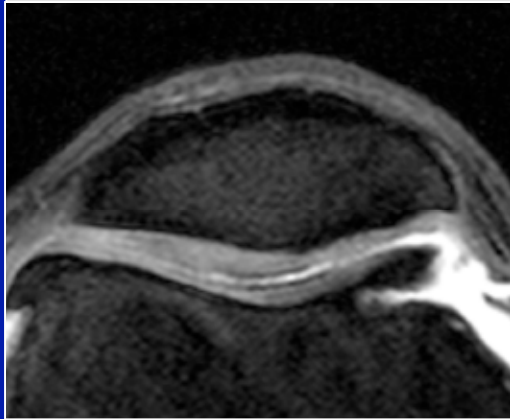

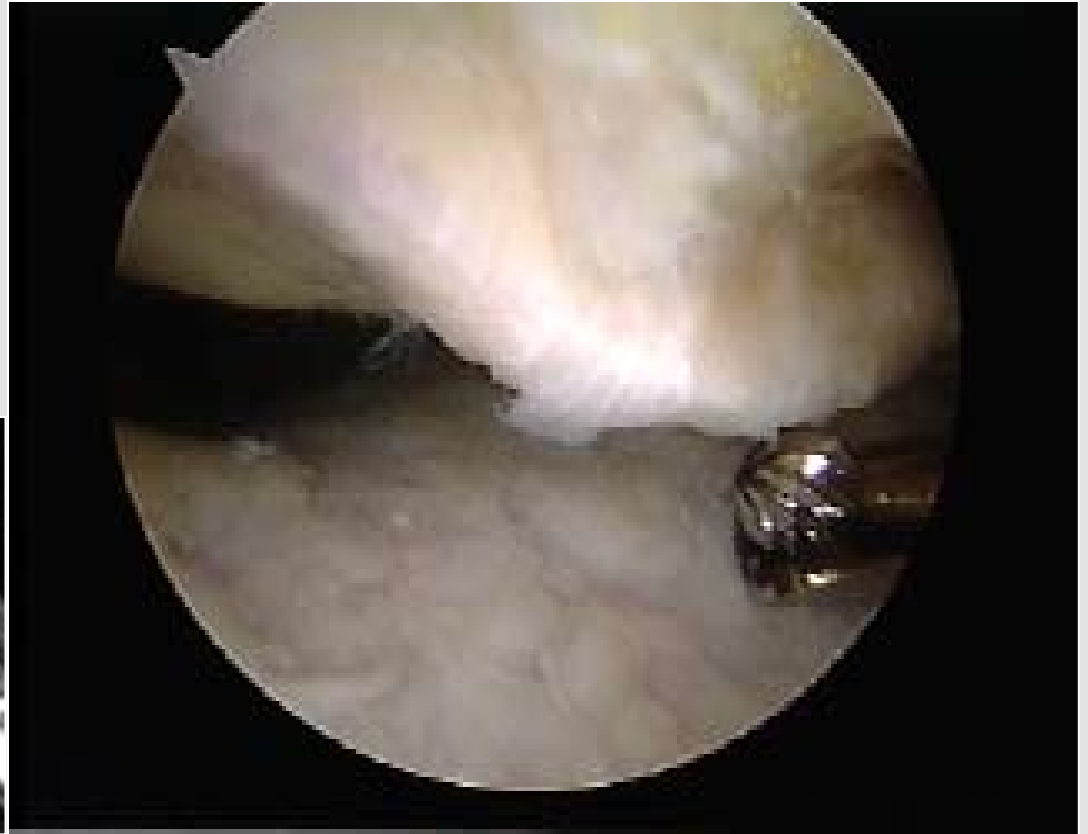

F., Th., 53y, m



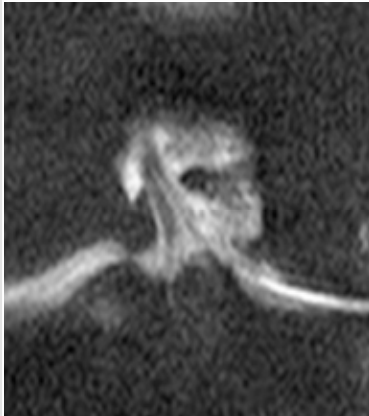

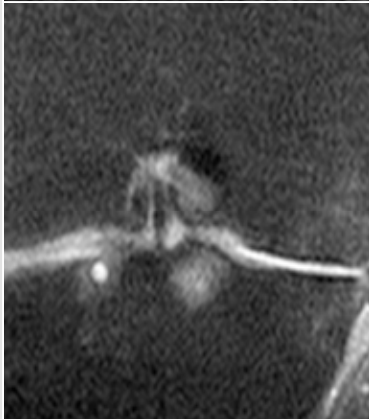

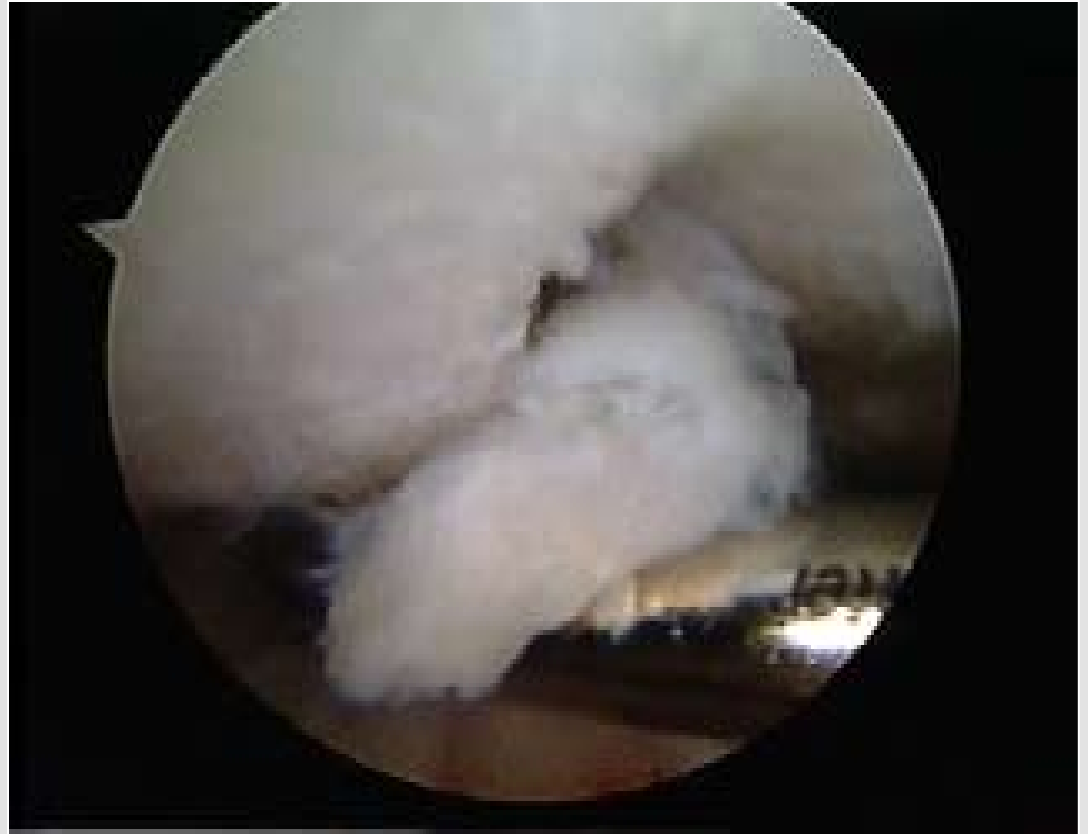

F., Th., 53y, m, Arthroskopie



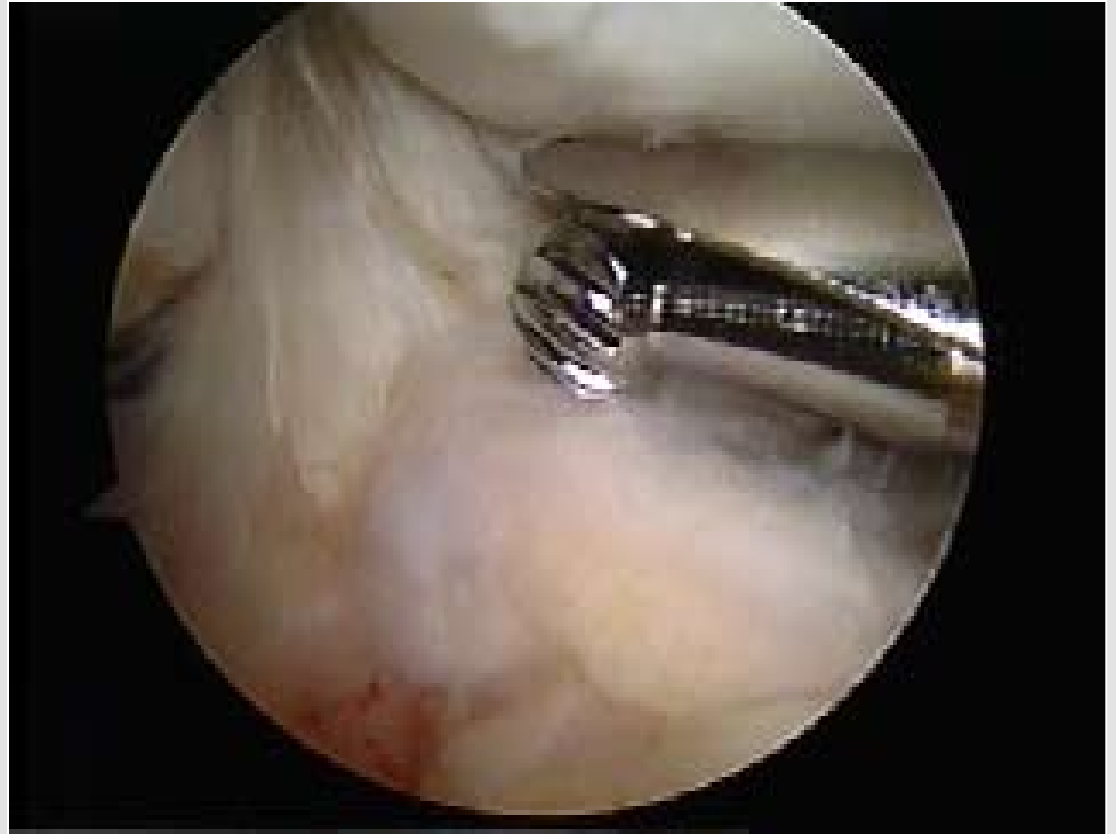

F., Th., 53y, m, med. Kompartiment



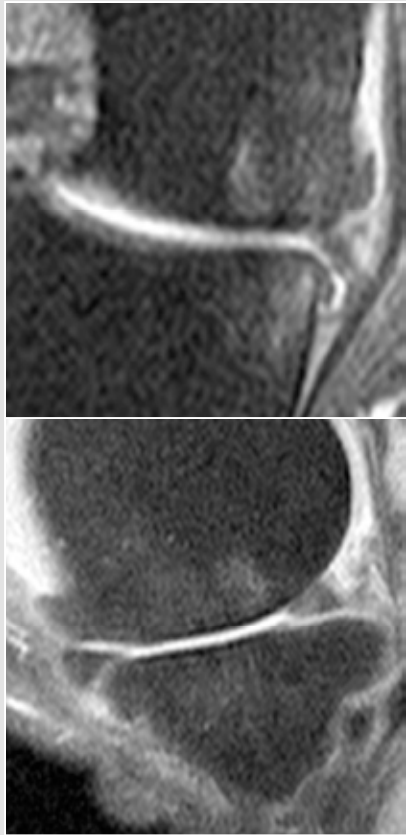

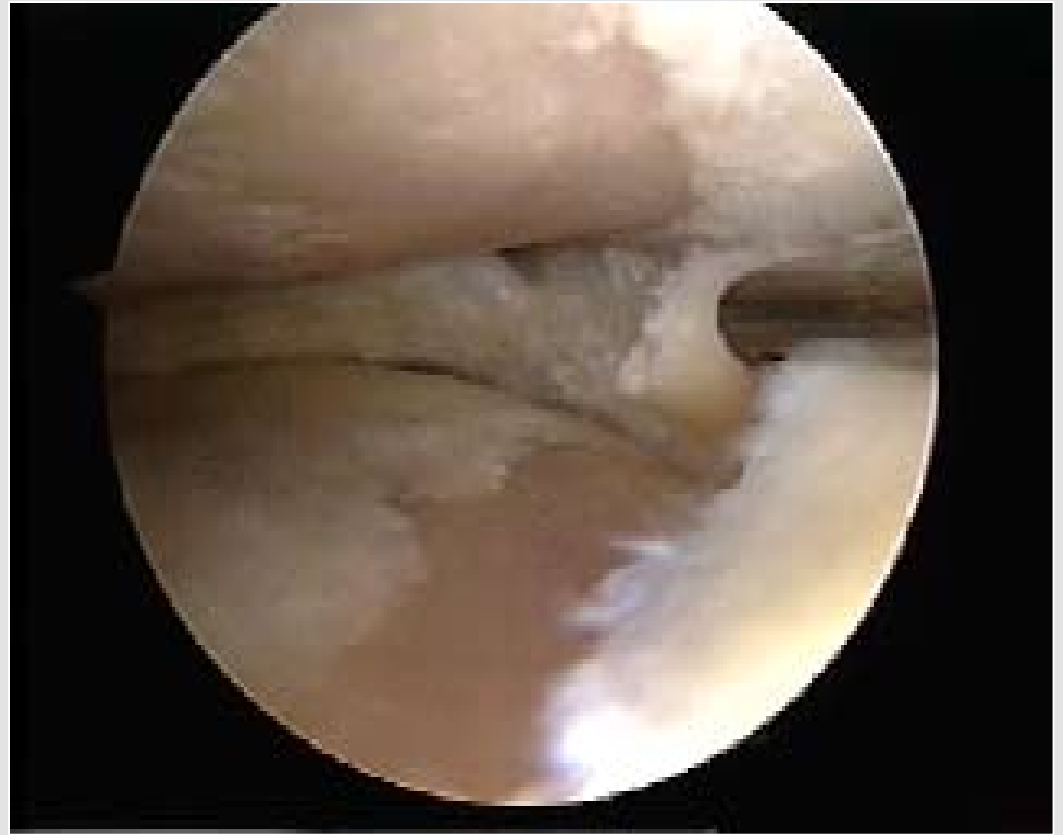

F., Th., 53y, m, Shaver



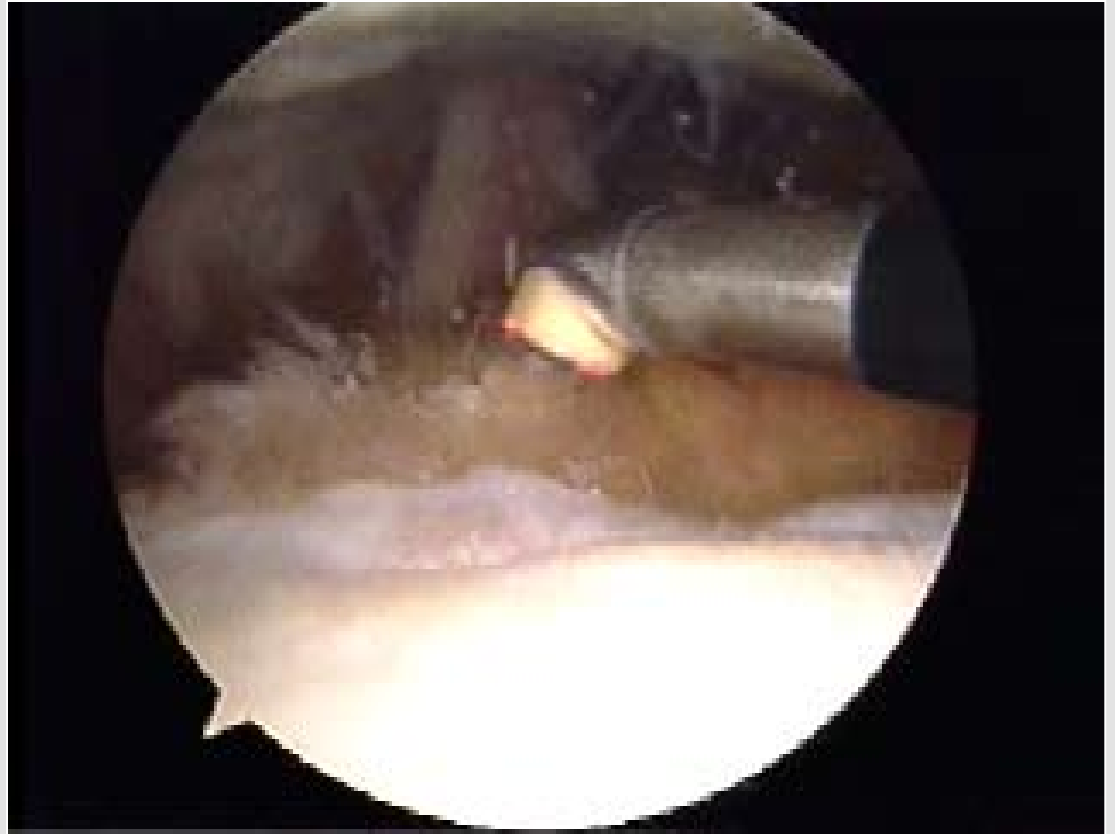

S., J., 19y, m

- M, 19y
- Rechtes Knie
- Osteochondrosis dissecans
- OP vom 01.06.2006
- 1. MRT vom 21.11.2006
- 2. MRT vom 25.05.2007

S., J., 19y, m, Arthroskopie 01.06.2006



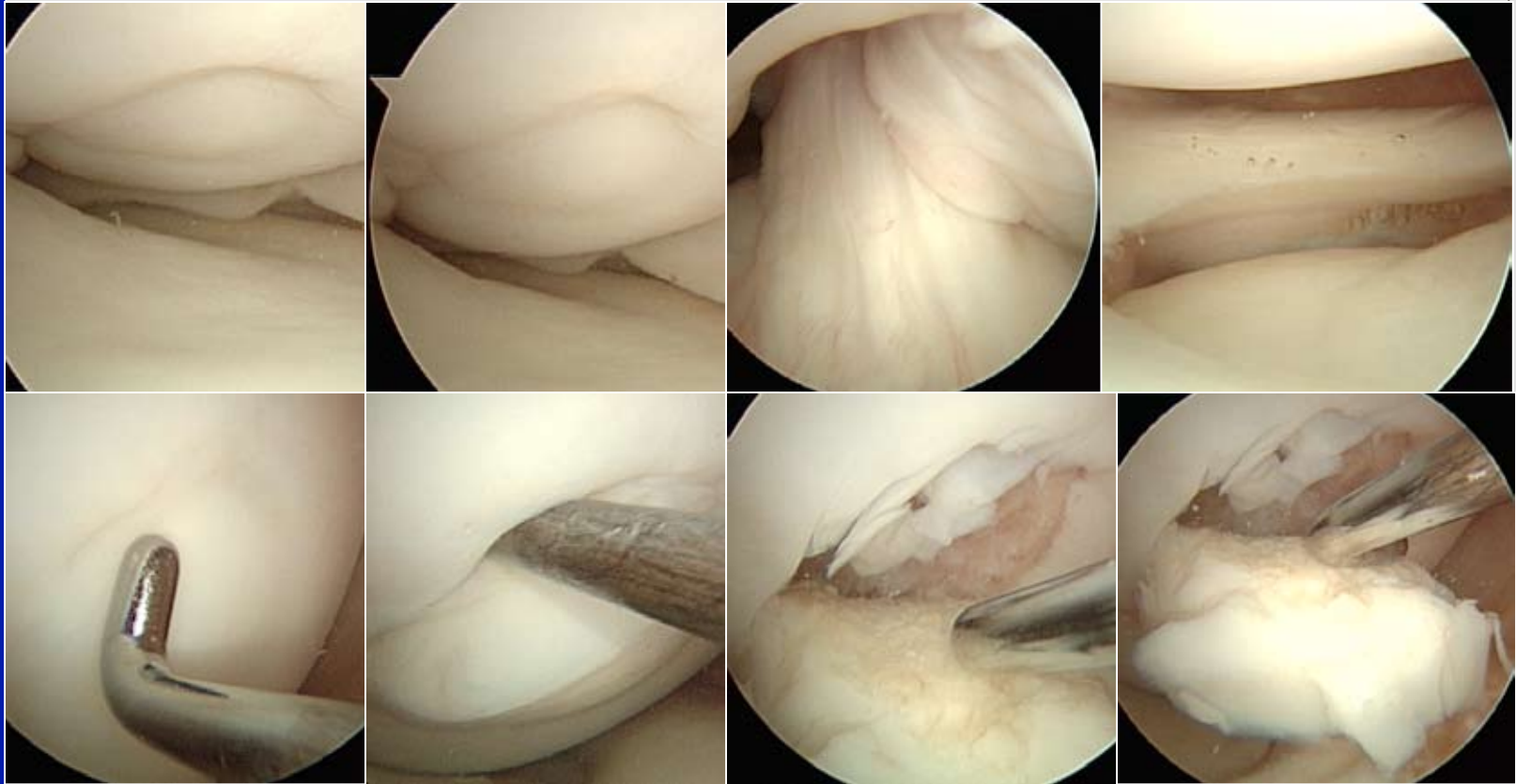

S., J., 19y, m, Arthroskopie 01.06.2006



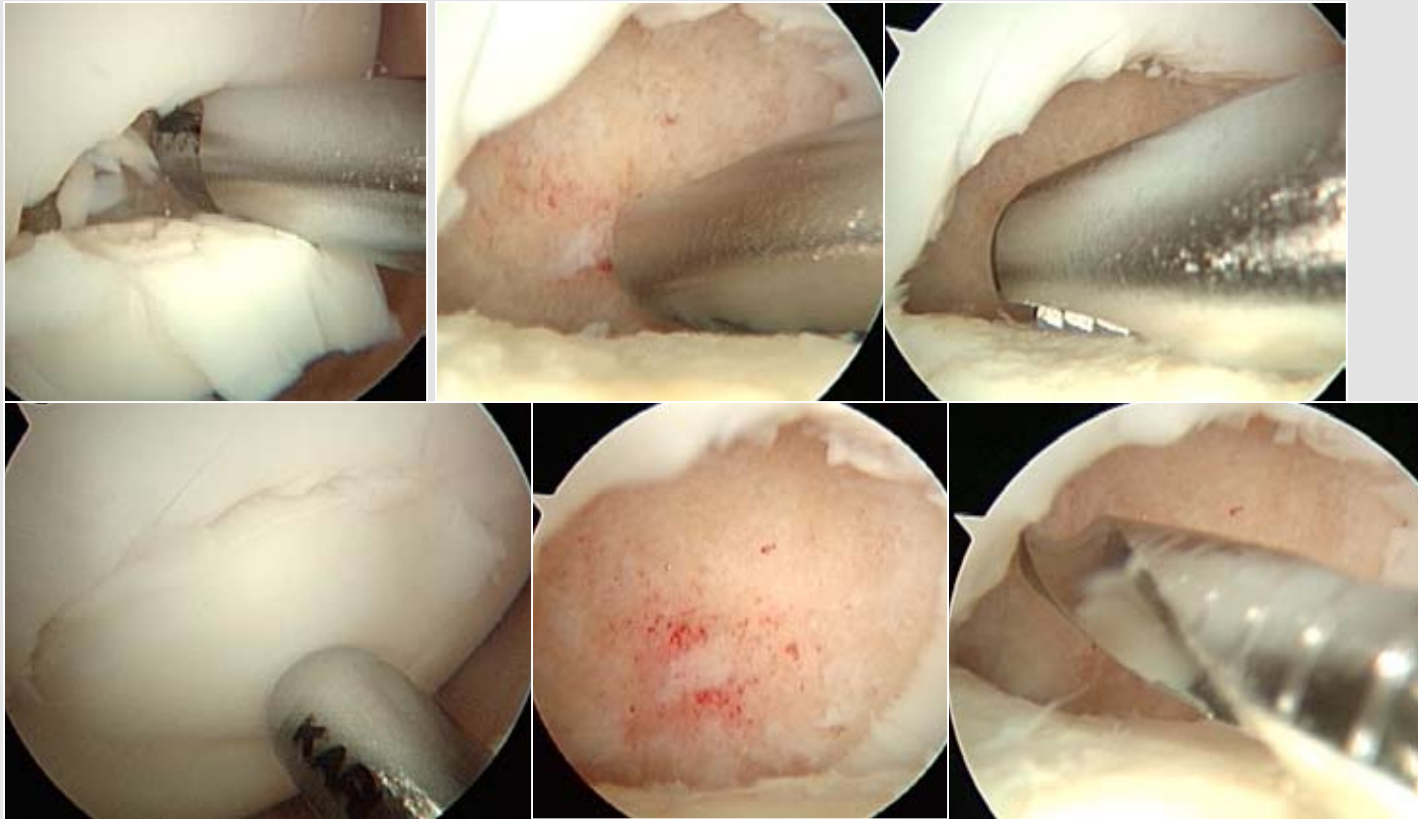

S., J., 19y, m, Arthroskopie 01.06.2006



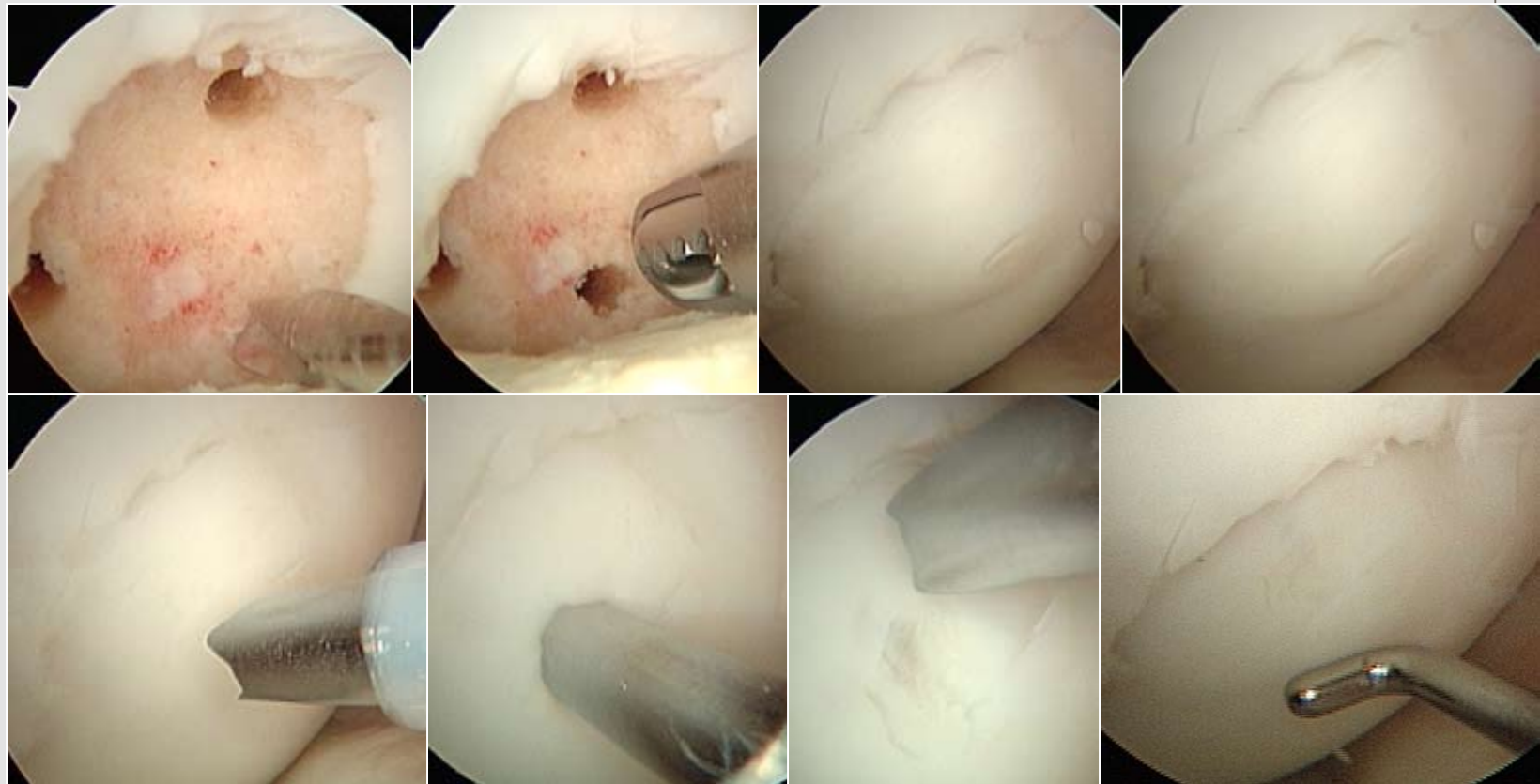

S., J., 19y, m, Arthroskopie 01.06.2006



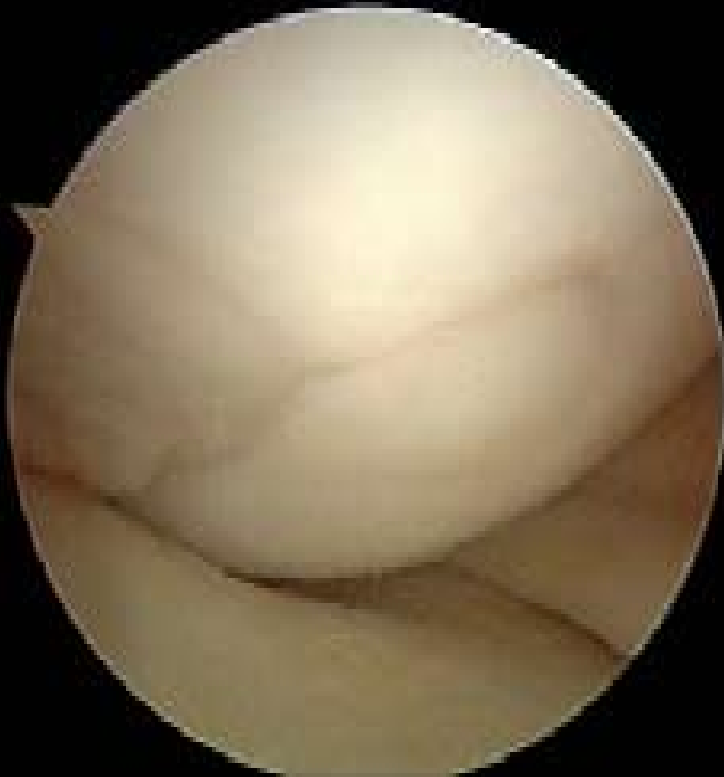

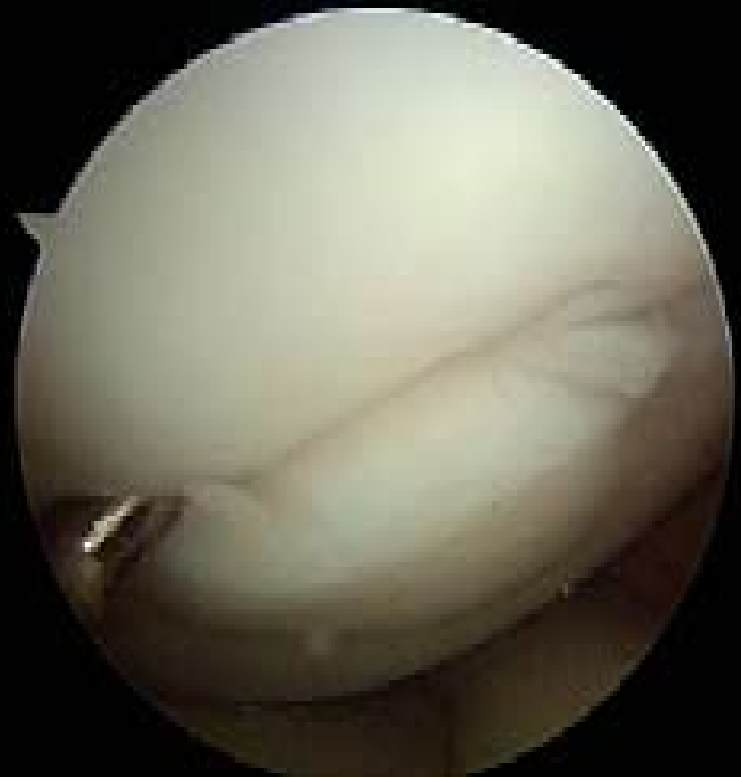

S., J., 19y, m, Arthroskopie 01.06.2006



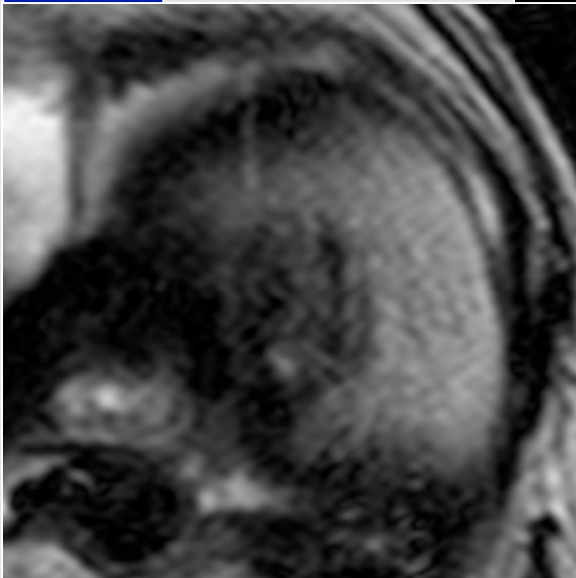

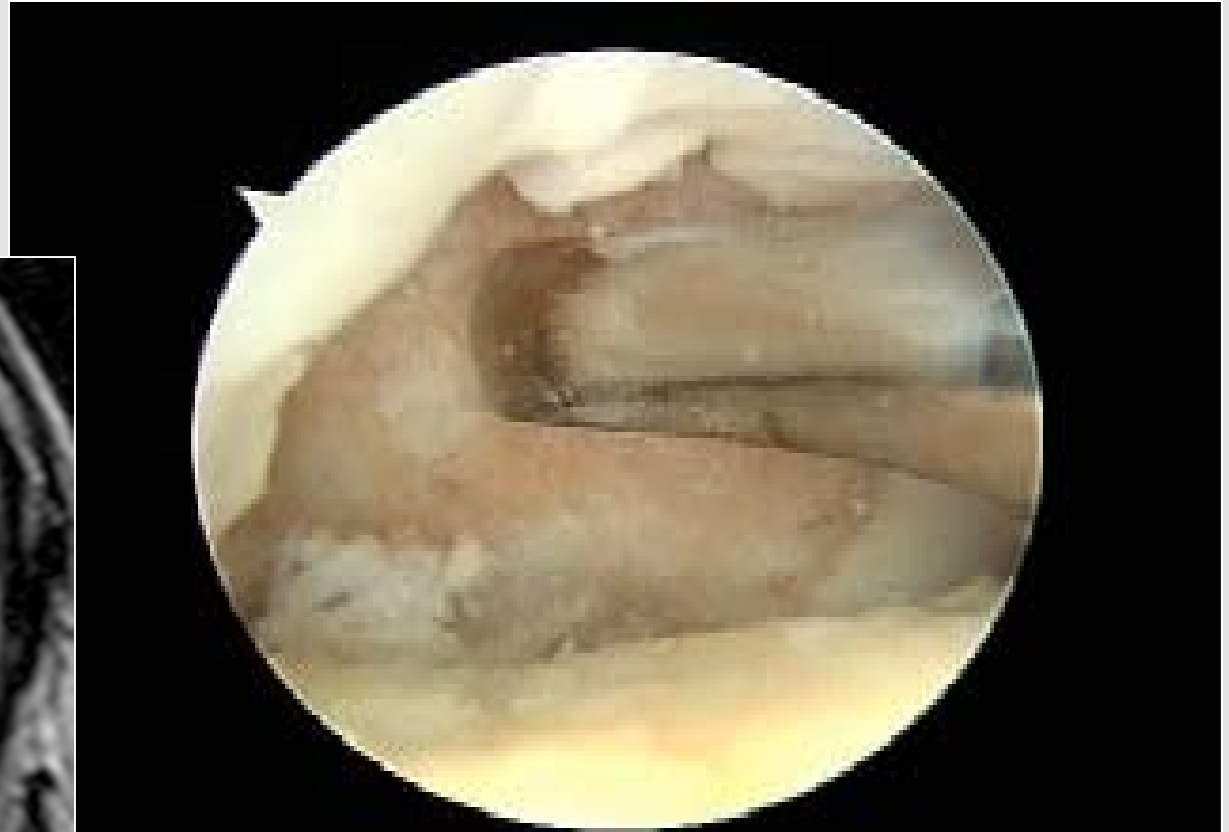

S., J., 19y, m, Arthroskopie 01.06.2006



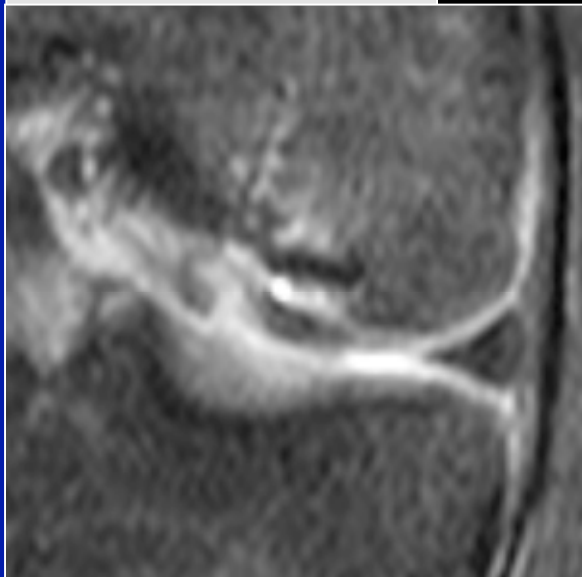

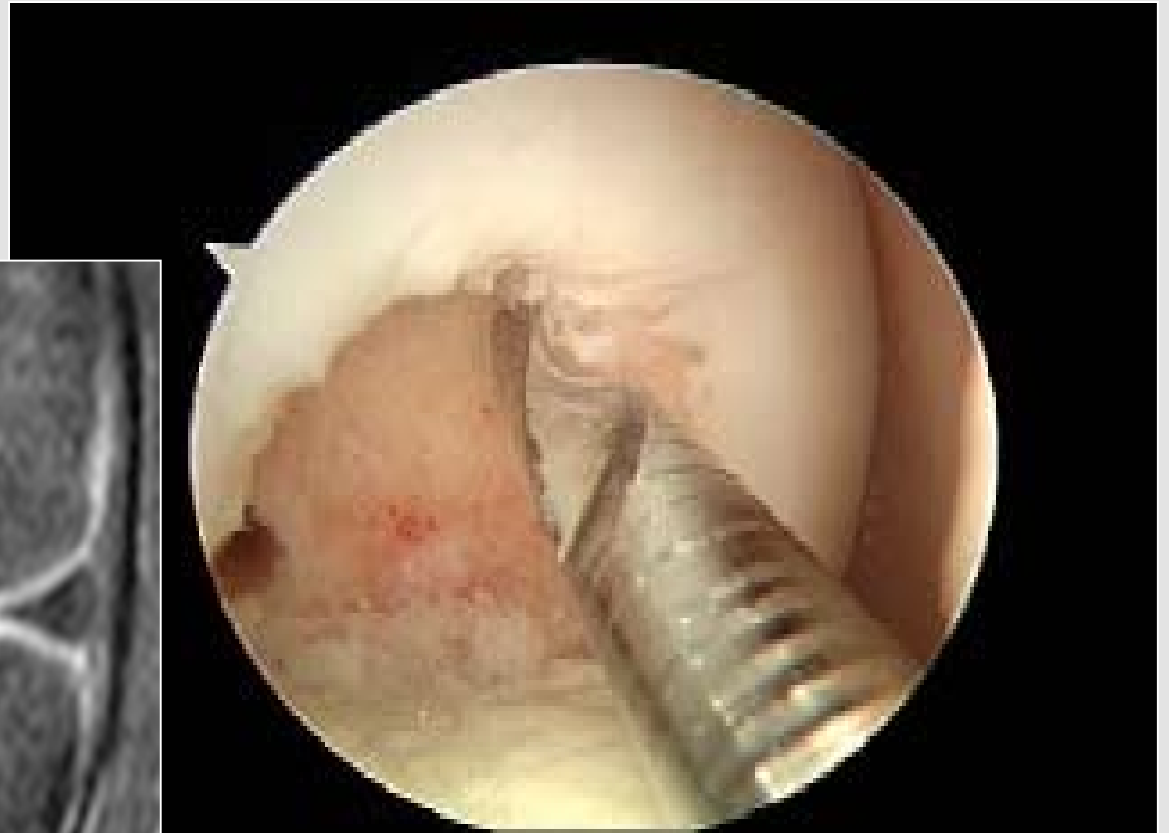

S., J., 19y, m, Arthroskopie 01.06.2006



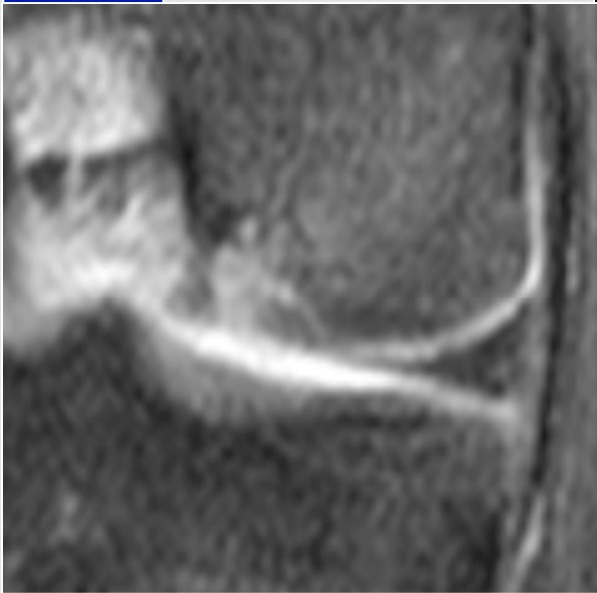

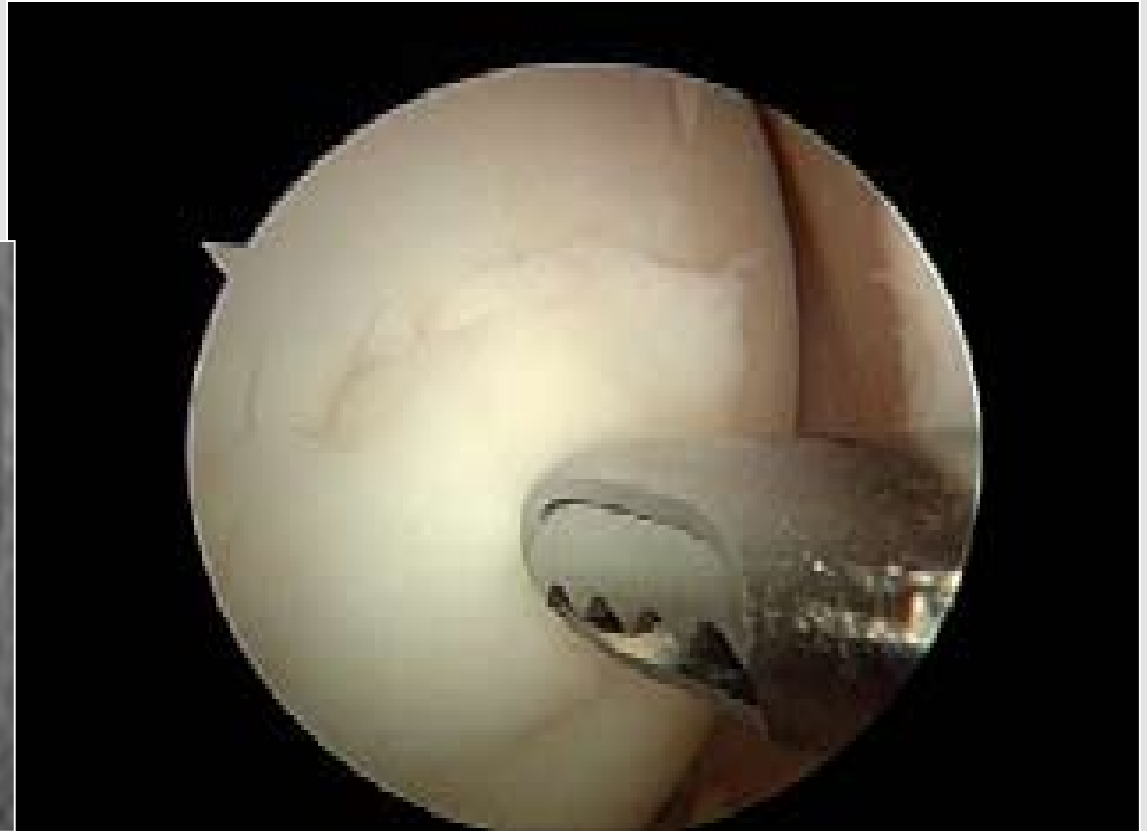

S., J., 19y, m, Arthroskopie 01.06.2006



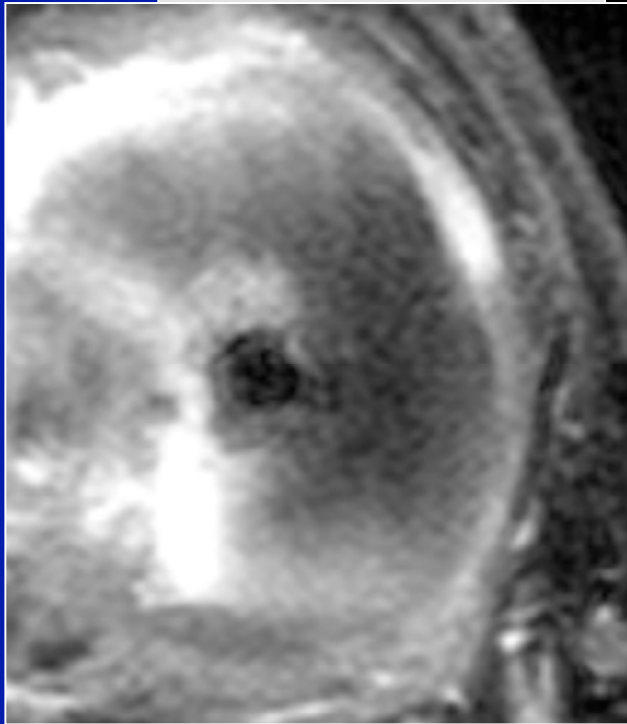

S., J., 19y, m, MRT 11/2006



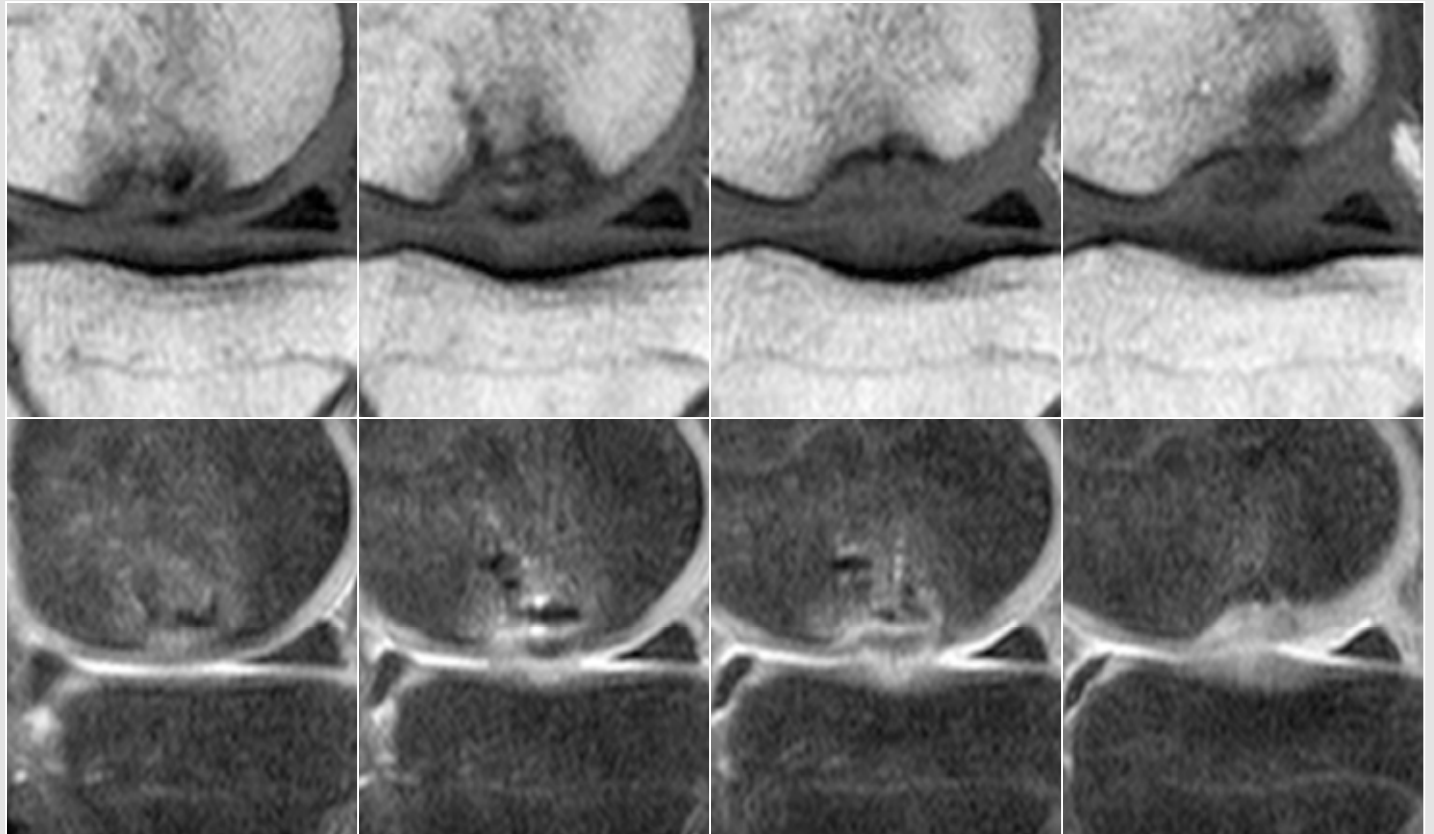

S., J., 19y, m, MRT 11/2006



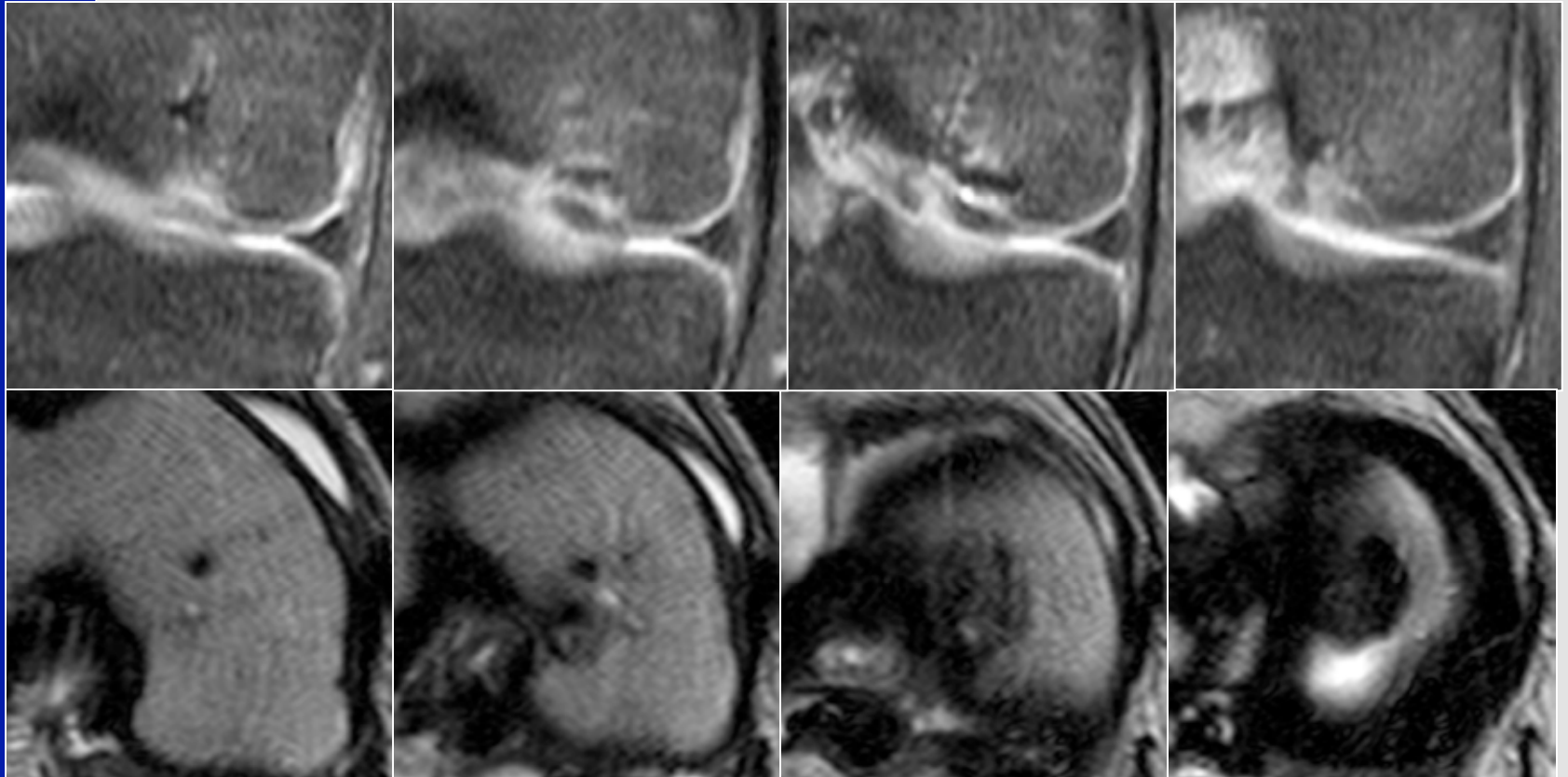

S., J., 19y, m, MRT 11/2006



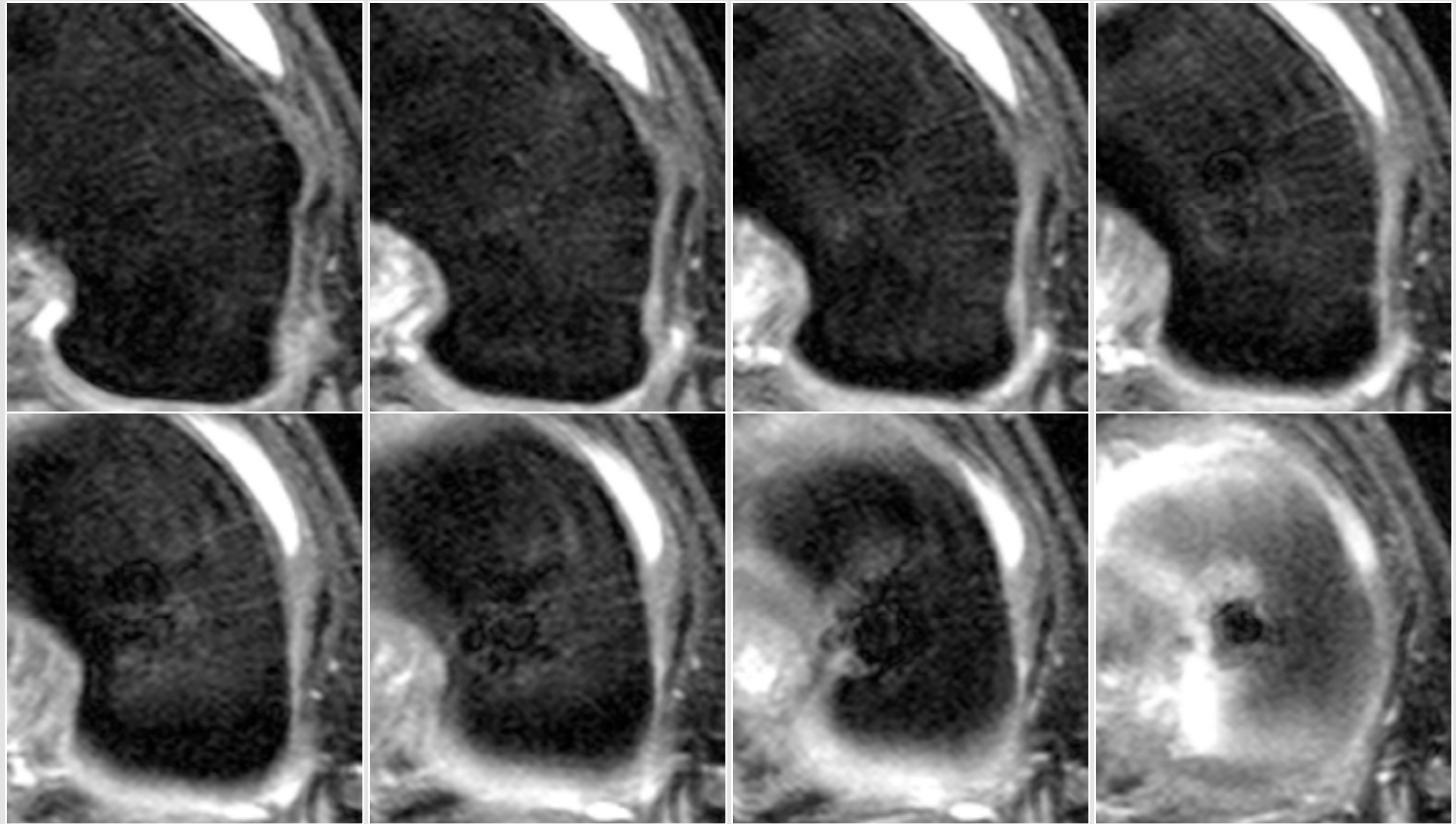

S., J., 19y, m, MRT 11/2006



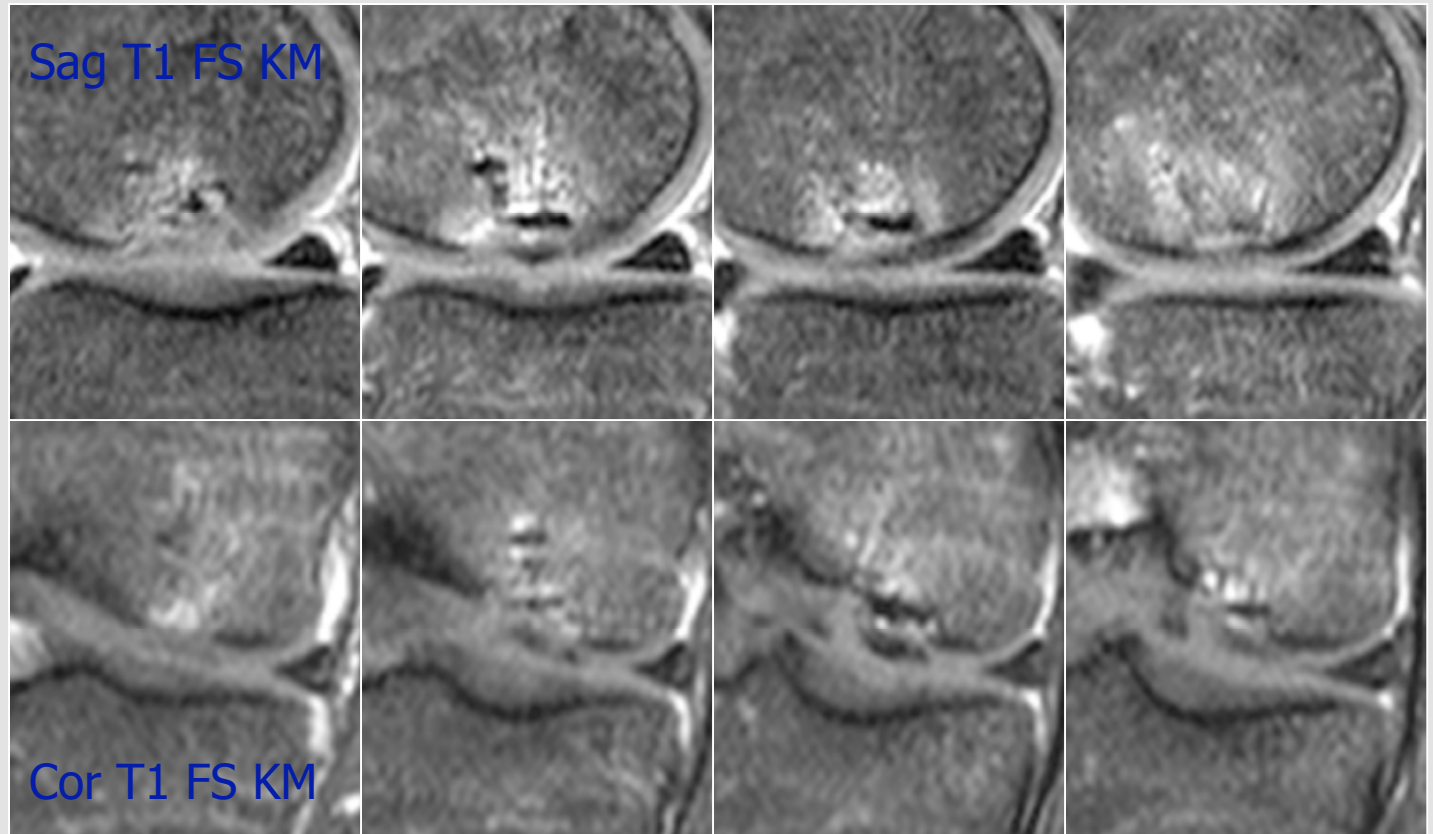

S., J., 19y, m, MRT 05/2007, sag T1 und PD FS



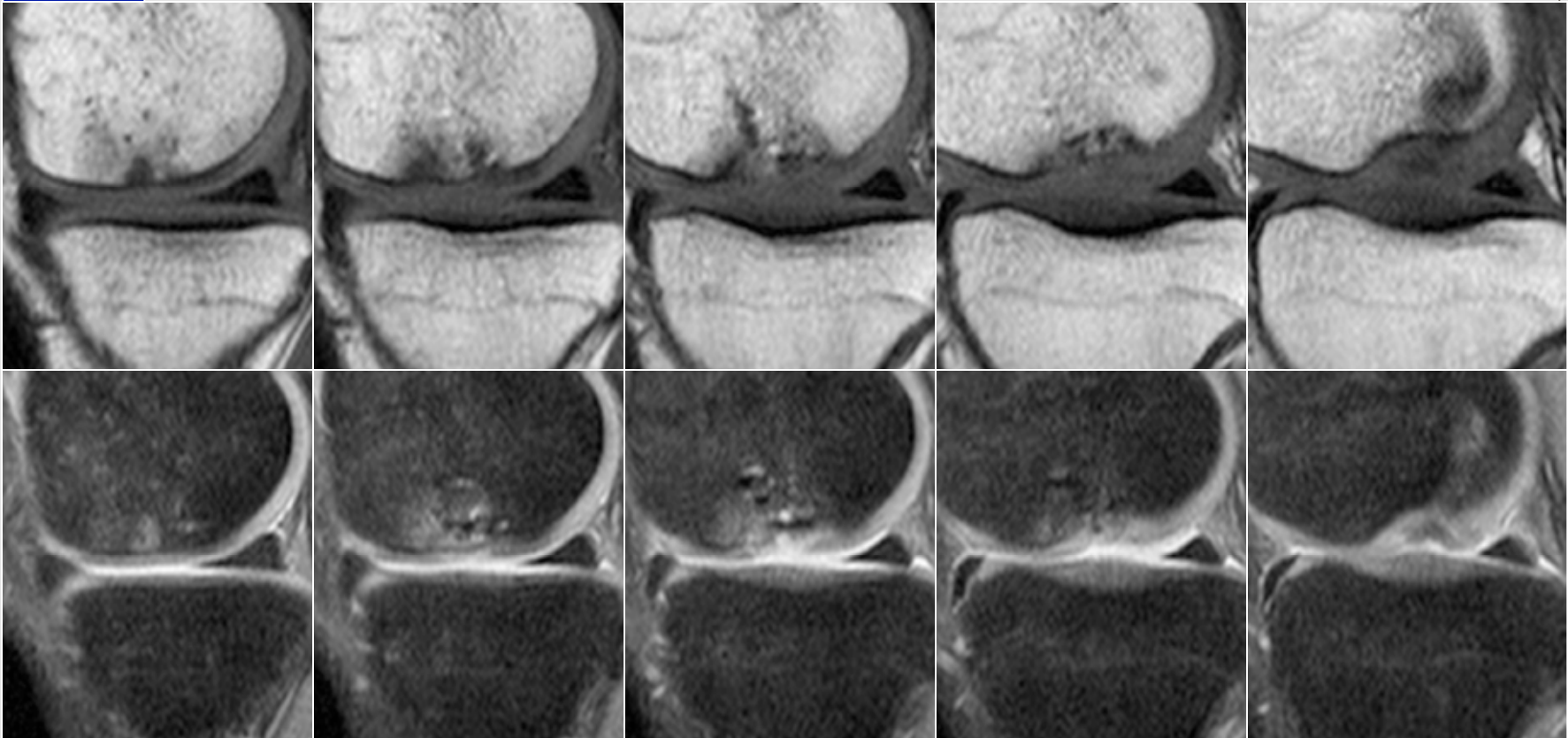

S., J., 19y, m, MRT 05/2007, cor PD FS, ax T2

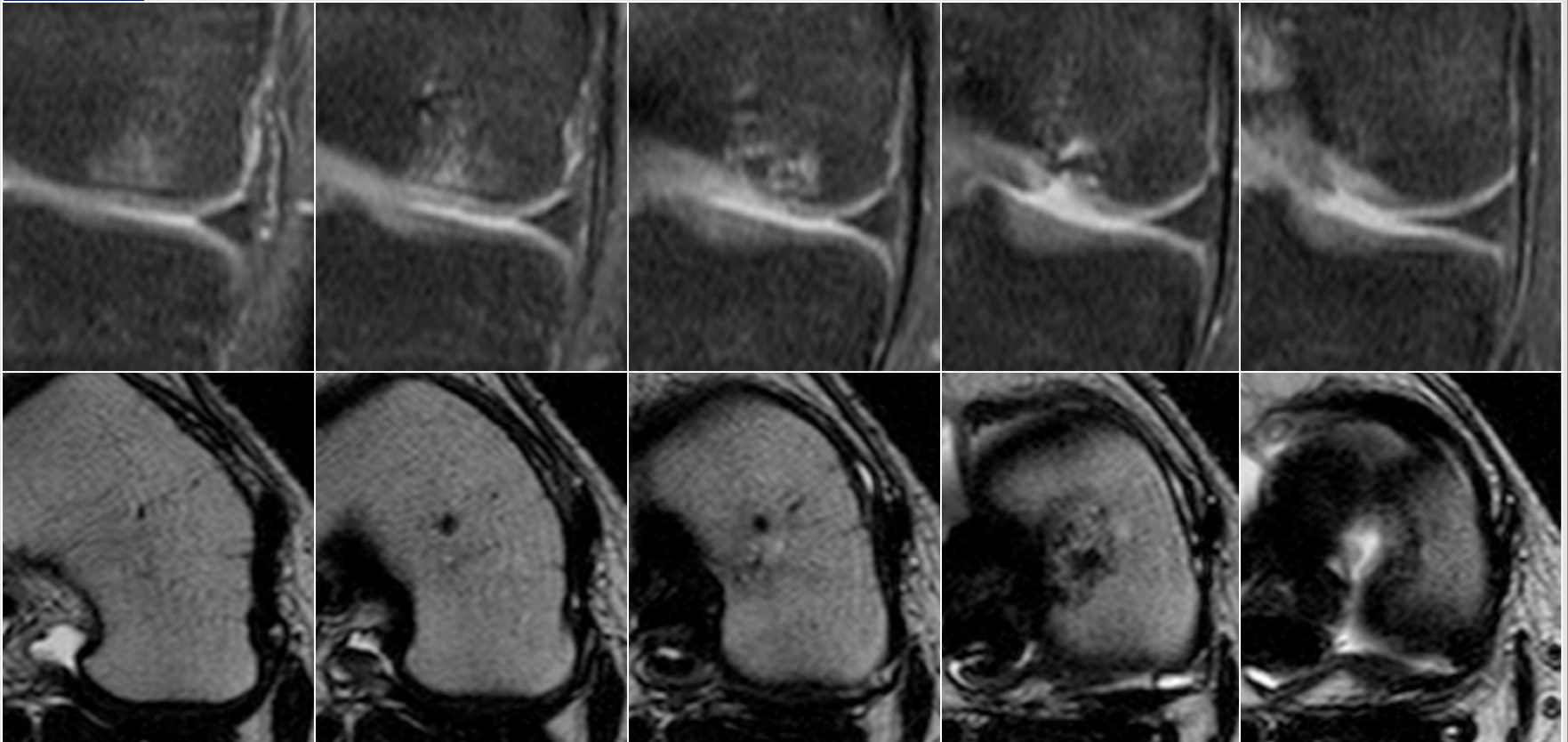

S., J., 19y, m, MRT 05/2007, cor PD FS, ax T2

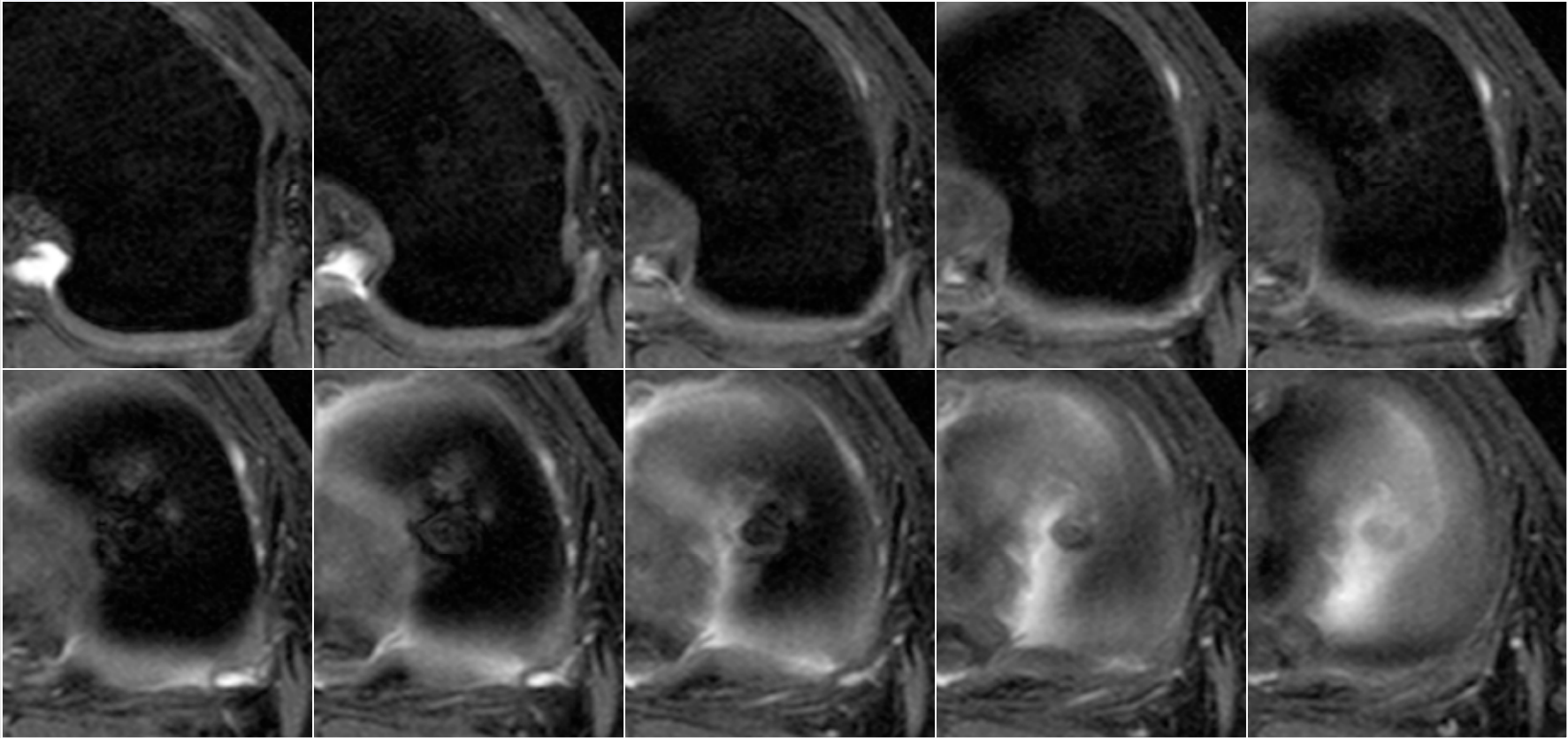

F., S., 38y, m

- M, 38y
- Linkes Knie
- VKB-Plastik in Doppelbündeltechnik
- 1. OP vom 25.01.2007
- Postop. MRT vom 24.05.2007
- 2. OP 31. Mai 2007



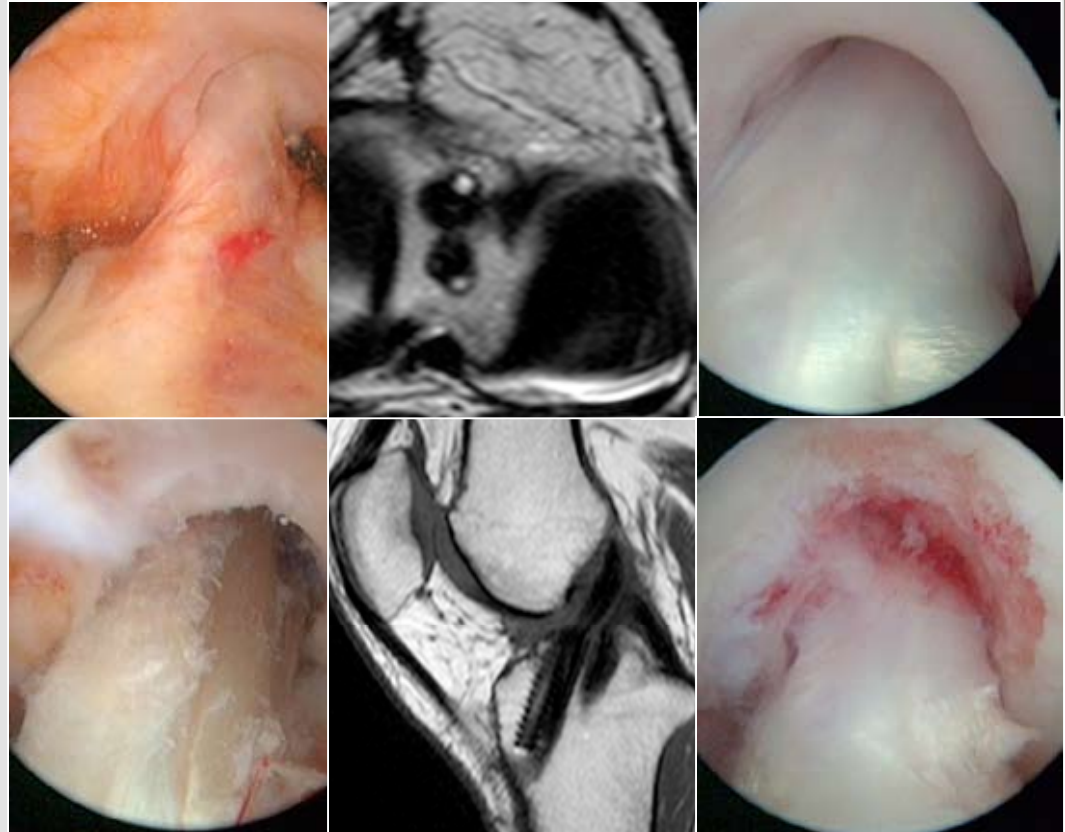

F., S., 38y, Doppelbündel-VKB, Arthroskopie



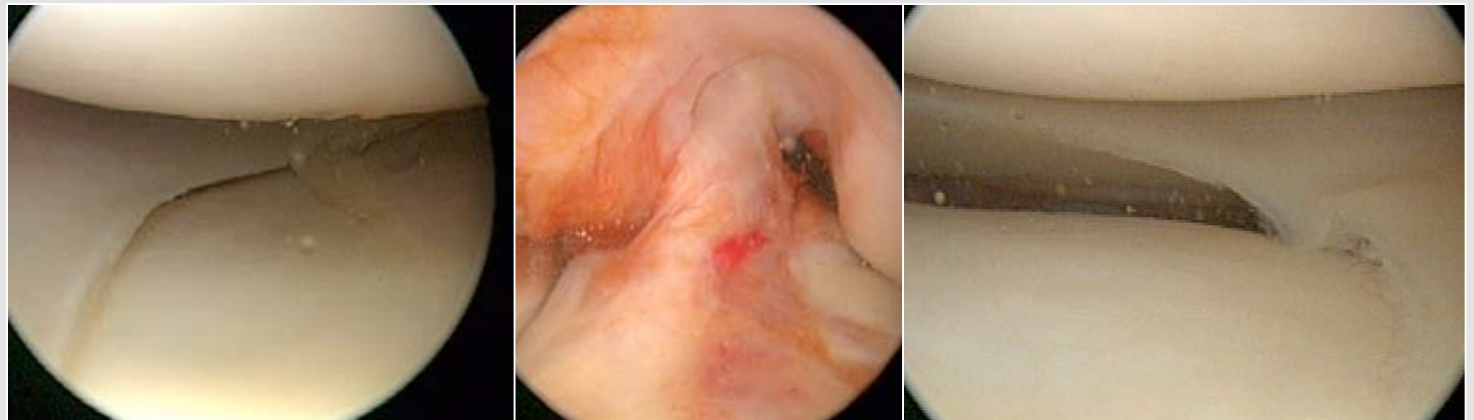

F., S., 38y, Doppelbündel-VKB, Arthroskopie



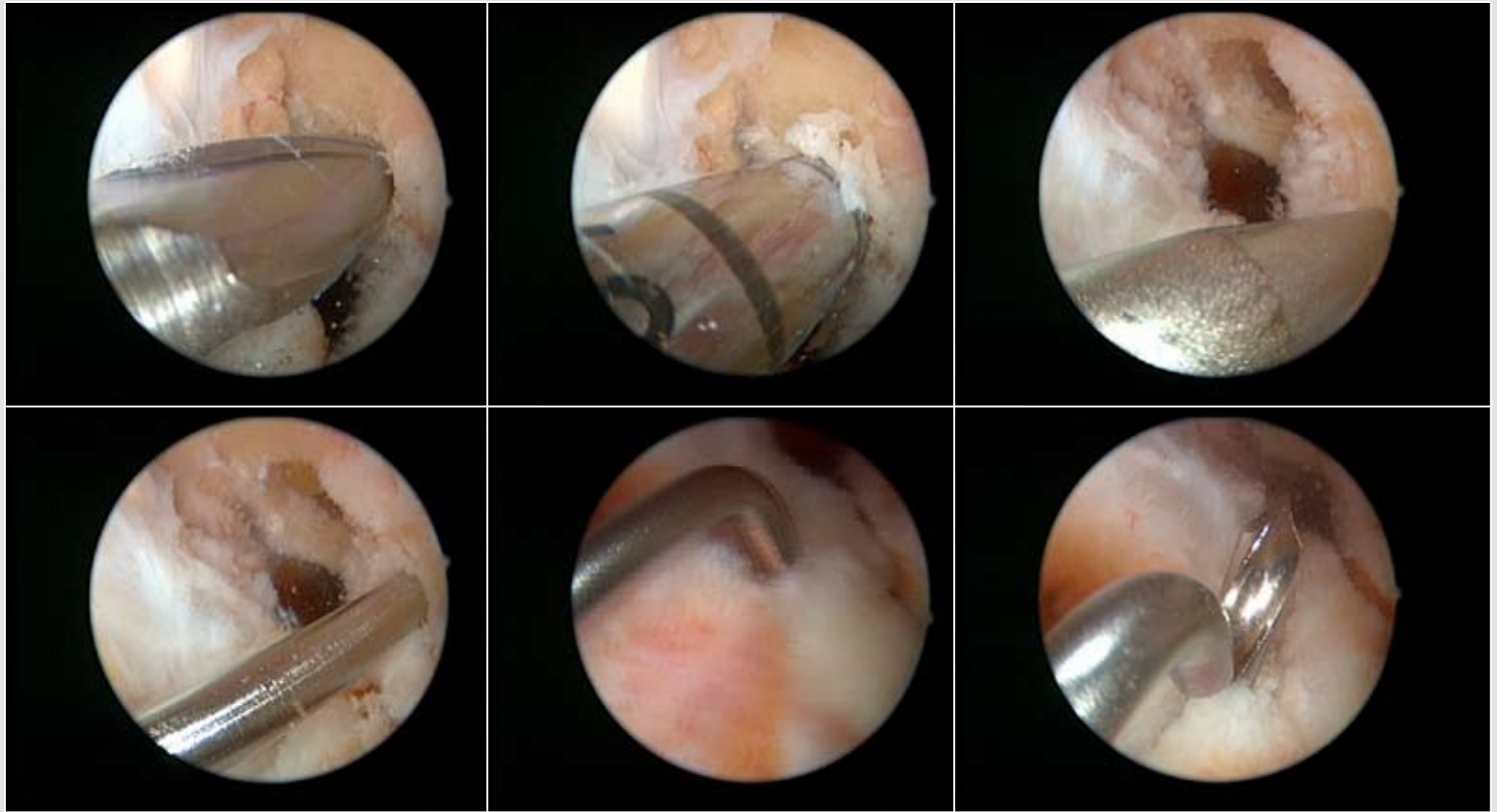

F., S., 38y, Doppelbündel-VKB, Arthroskopie



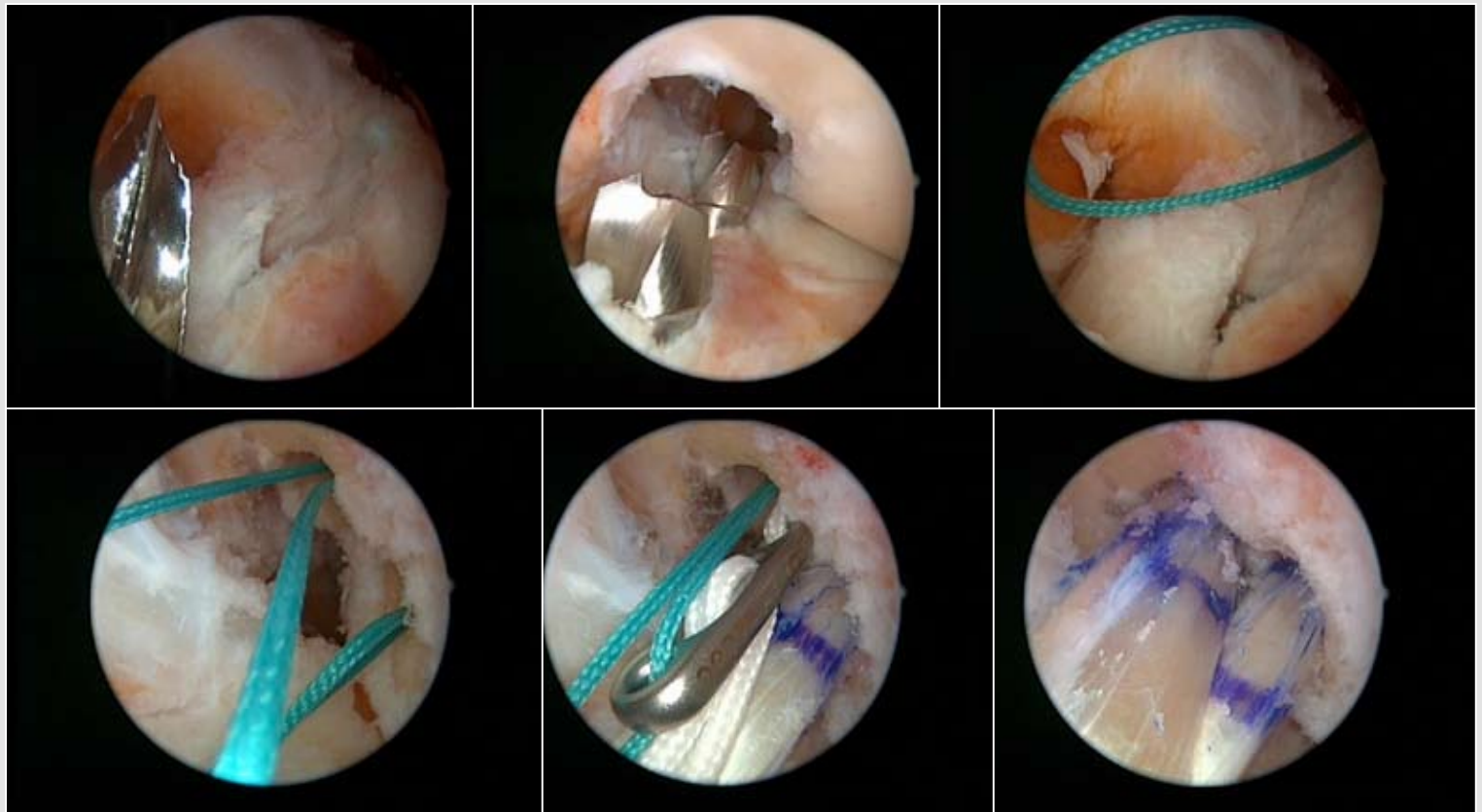

F., S., 38y, Doppelbündel-VKB, Arthroskopie



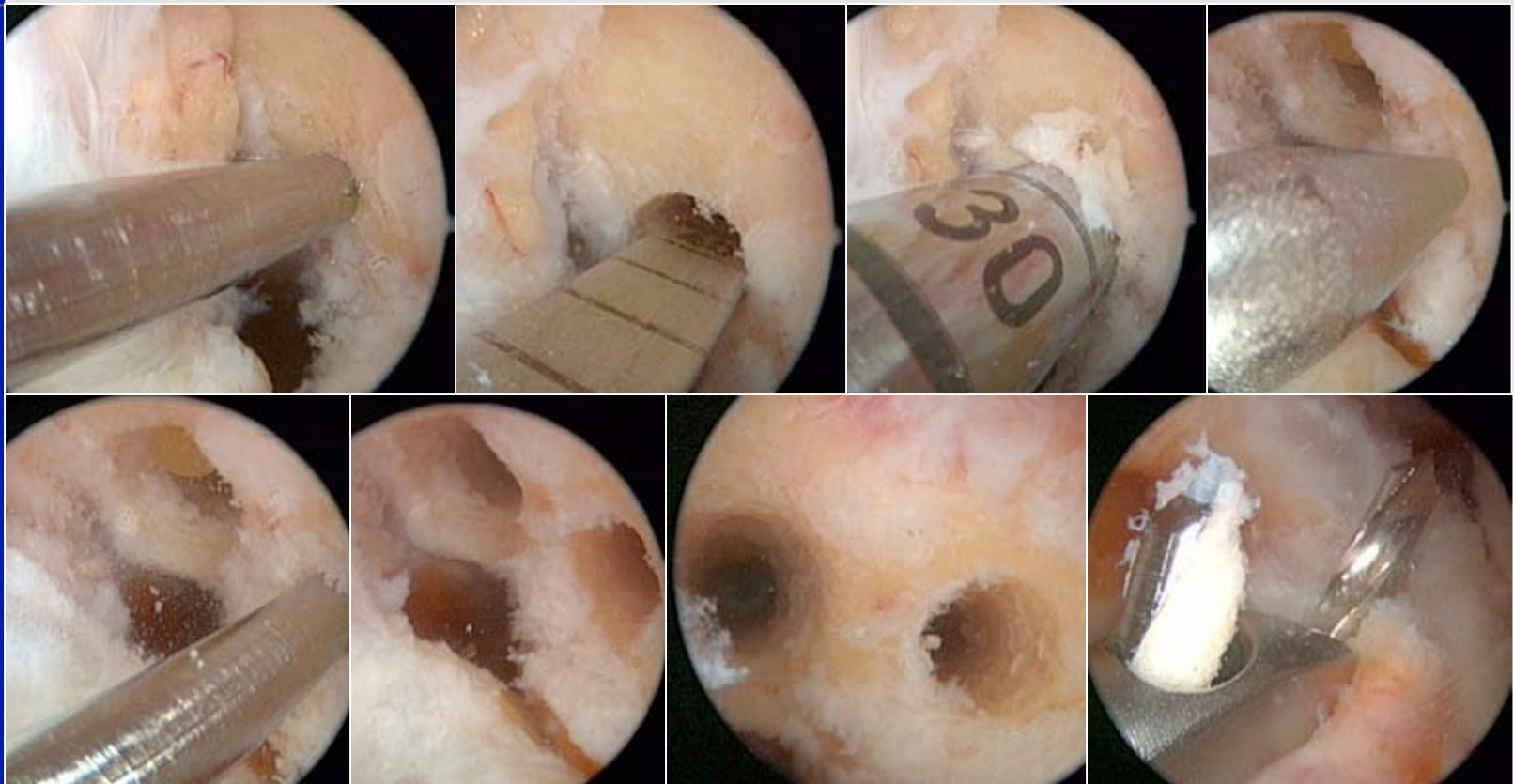

F., S., 38y, Doppelbündel-VKB, Arthroskopie



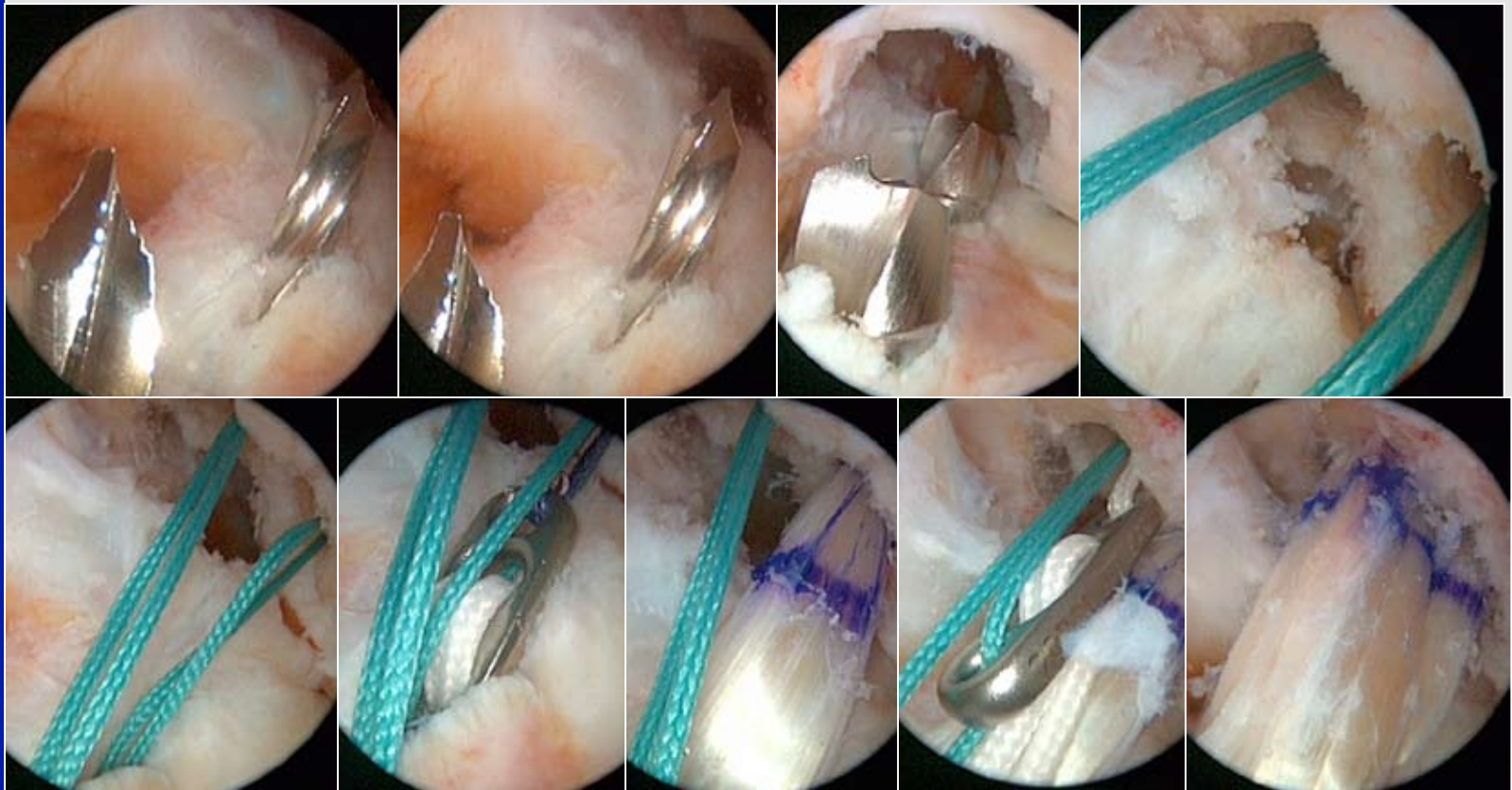

F., S., 38y, Doppelbündel-VKB, Arthroskopie



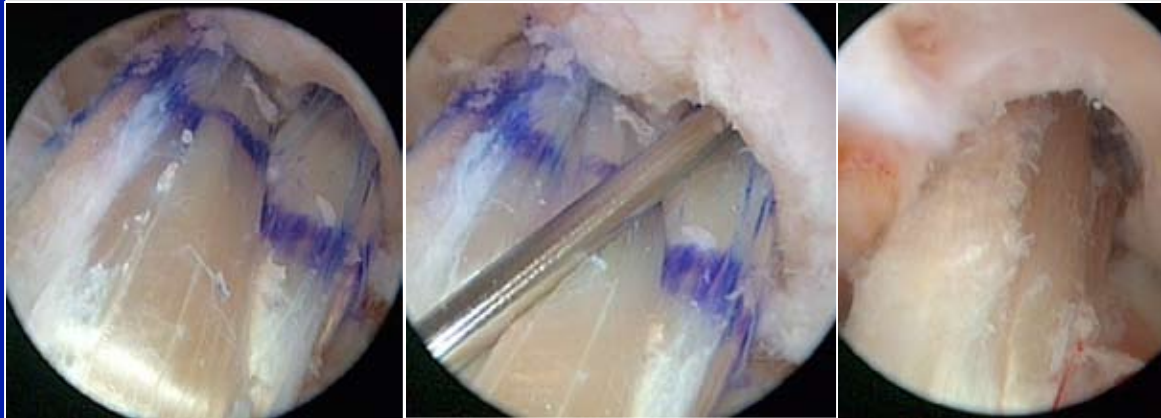

F., S., 38y, m Doppelbündel-VKB



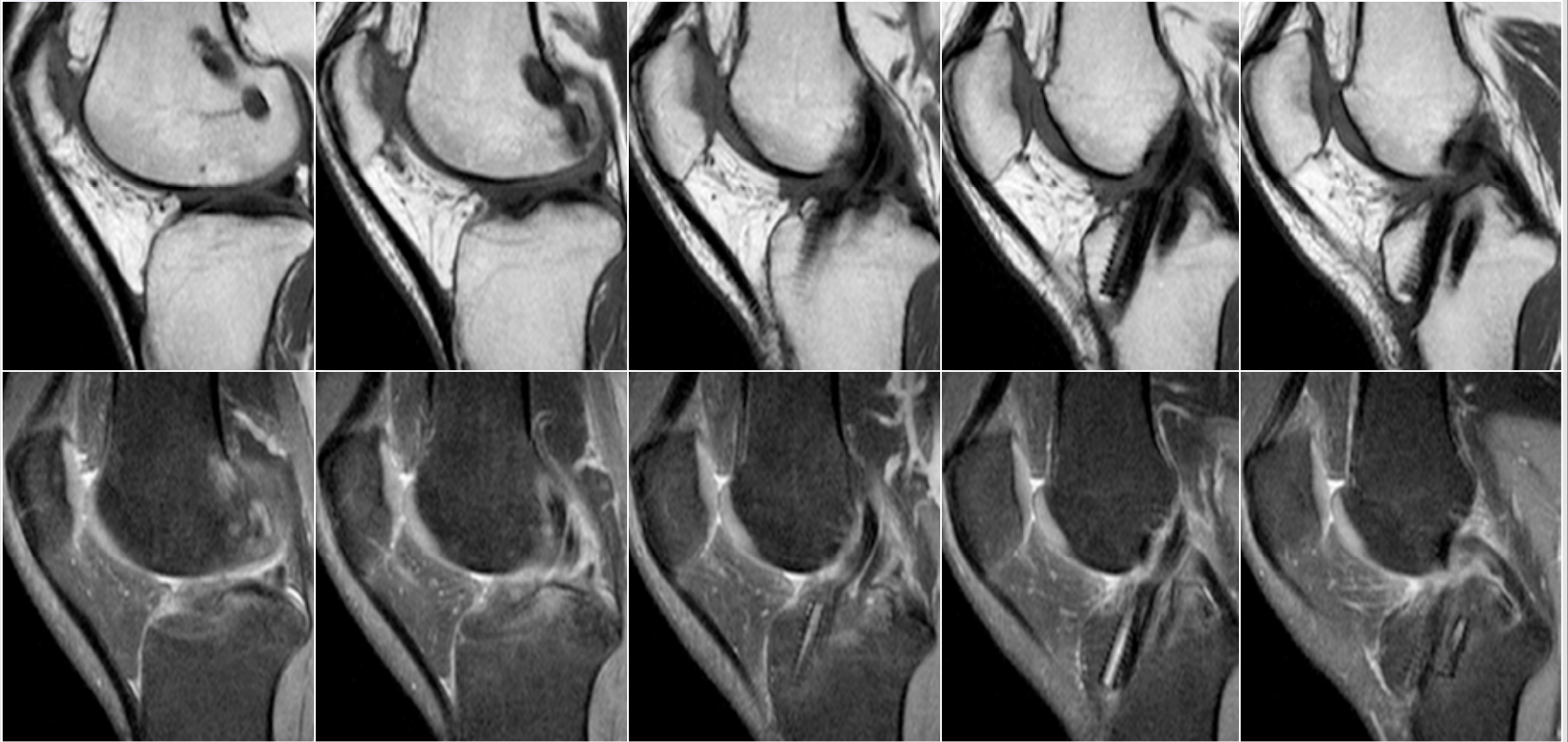

F., S., Doppelbündel-VKB, MRT: cor PD FS



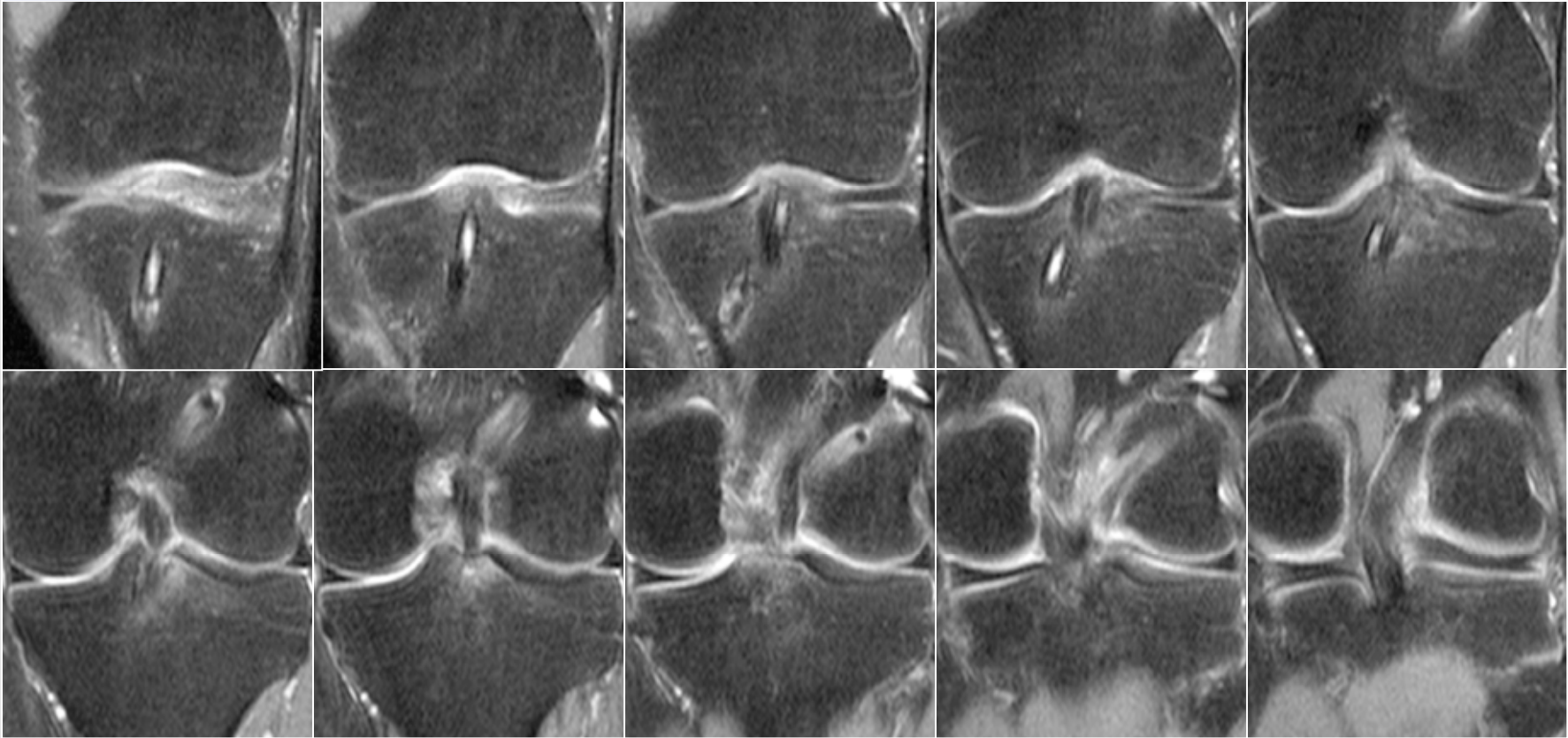

F., S., 38y, Doppelbündel-VKB, MRT: 3D WATS



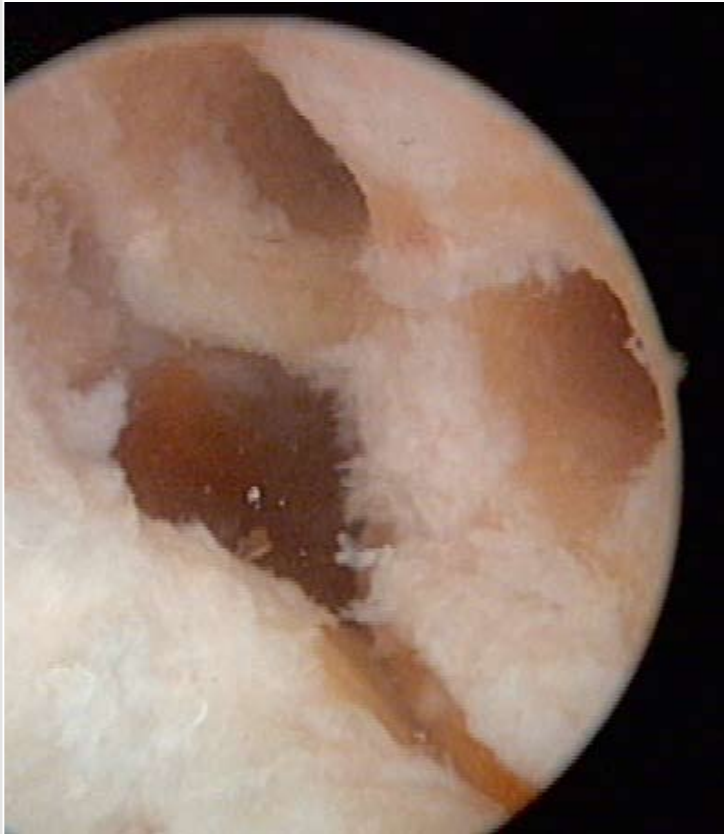

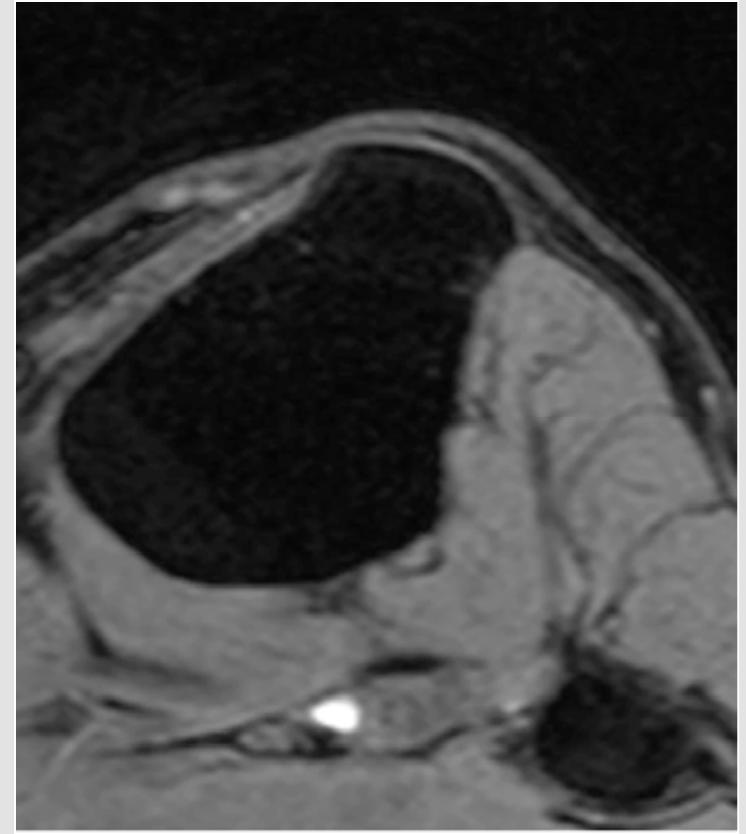

F., S., 38y, Doppelbündel-VKB, MRT: ax T2 TSE



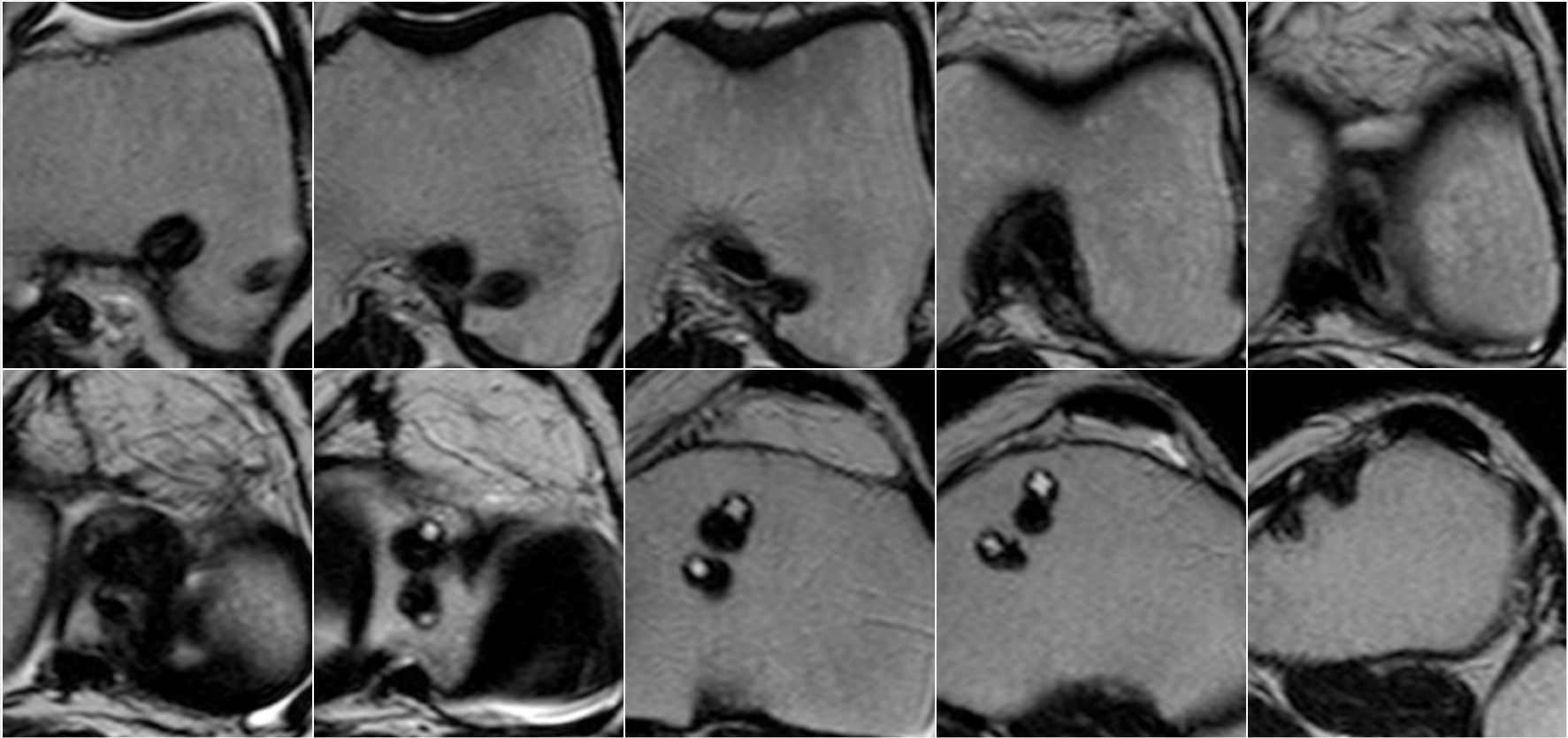

F., S., 38y, Doppelbündel-VKB, Arthrolyse



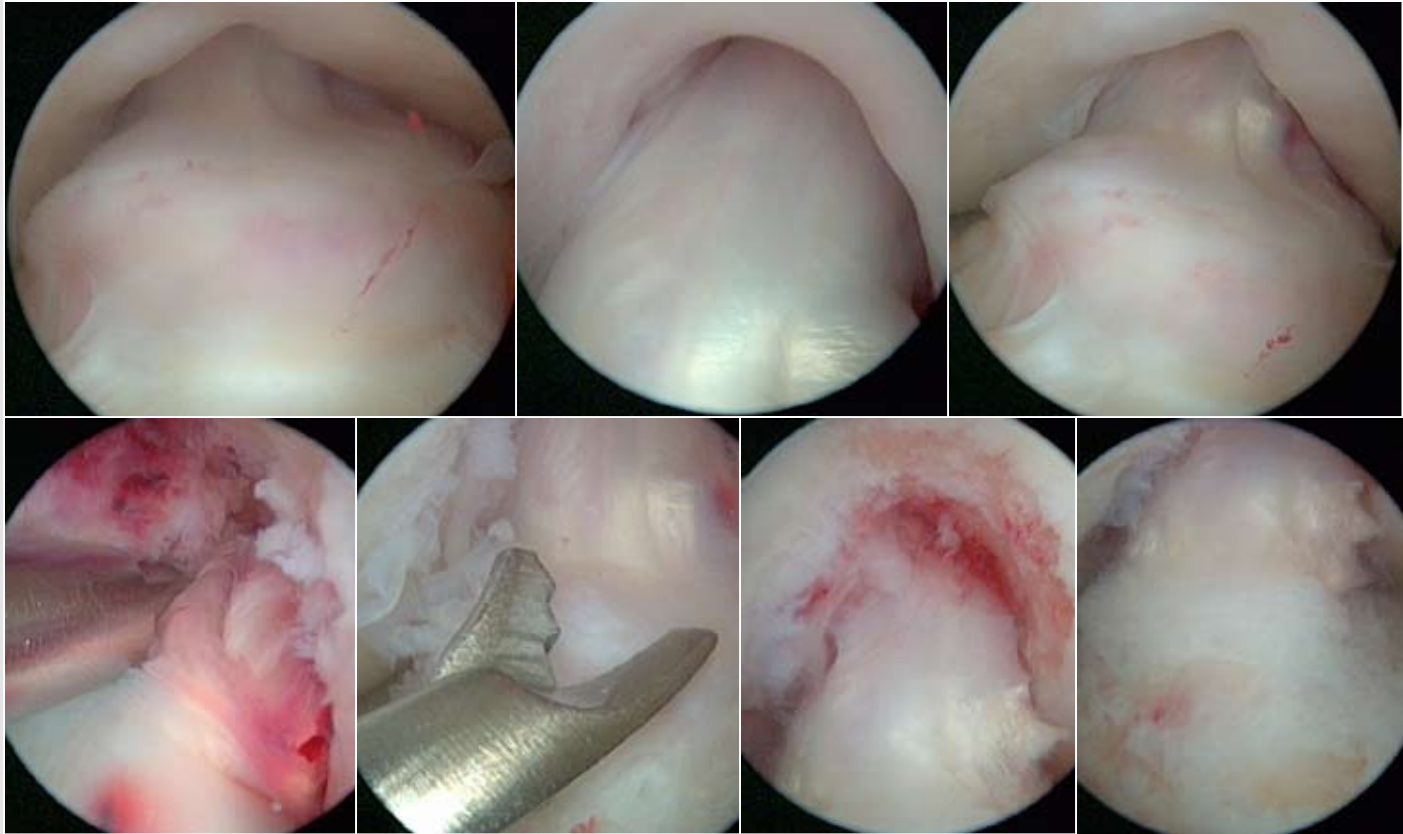

F., S., 38y, Doppelbündel-VKB, Arthrolyse



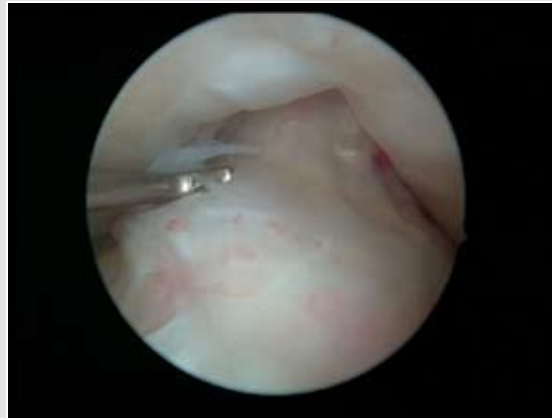

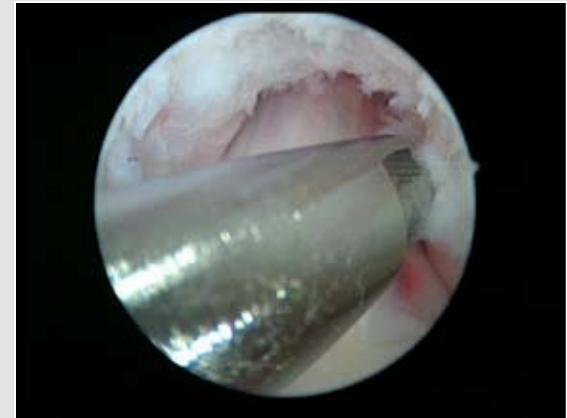

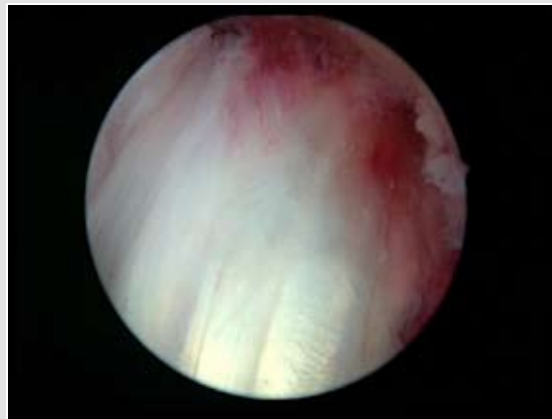

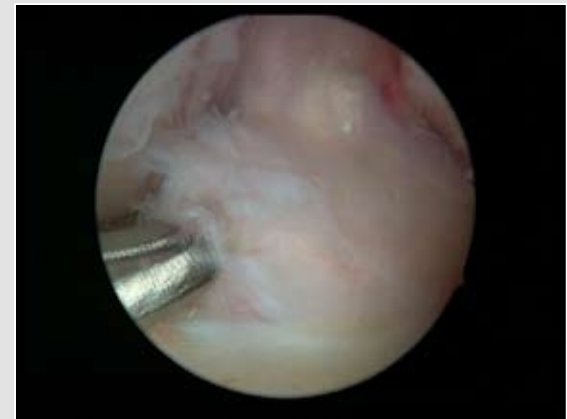

A., B., 41j.m., IM Laesion ohne MRT-Korrelat



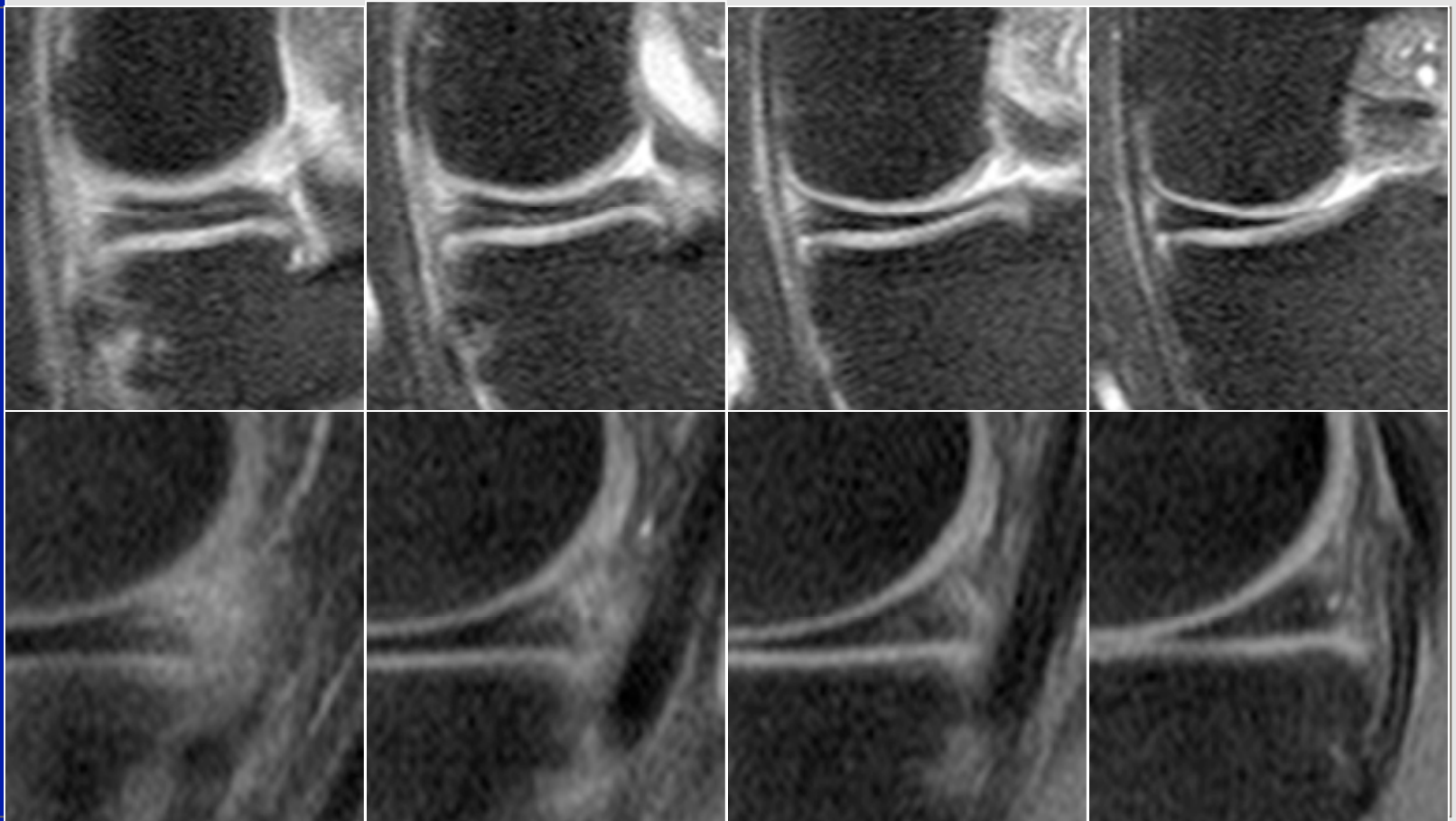

A., B., 41j.m., IM Laesion ohne MRT-Korrelat

